

DR. MARINA TRIVISANO (Orcid ID : 0000-0002-9841-8581)

DR. E. MARTINA BEBIN (Orcid ID : 0000-0002-6725-2814)

MR. GAETAN LESCA (Orcid ID : 0000-0001-7691-9492)

DR. LIEVEN LAGAE (Orcid ID : 0000-0002-7118-0139)

PROF. FEDERICO VIGEVANO (Orcid ID : 0000-0001-7513-0051)

DR. LAURENT VILLARD (Orcid ID : 0000-0001-6657-5008)

DR. NICOLA SPECCHIO (Orcid ID : 0000-0002-8120-0287)

Article type : Brief Communication

Brief Communication

Defining the phenotype of *FHF1* developmental and epileptic encephalopathy

Marina Trivisano^{1*}, Alessandro Ferretti^{1*}, Elizabeth Bebin², Linda Huh³, Gaetan Lesca⁴, Aleksandra Siekierska⁵, Ryo Takeguchi⁶, Maryline Carneiro⁷, Luca De Palma¹, Ilaria Guella³, Kazuhiro Haginoya⁸, Ruo Ming Shi⁹, Atsuo Kikuchi¹⁰, Tomoko Kobayashi¹¹, Julien Jung⁴, Lieven Lagae¹², Mathieu Milh⁷, Marie L Mathieu⁷, Berge A Minassian¹³, Antonio Novelli¹⁴, Nicola Pietrafusa¹, Eri Takeshita¹⁵, Marco Tartaglia¹⁴, Alessandra Terracciano¹⁴, Michelle L Thompson¹⁶, Gregory M Cooper¹⁶, Federico Vigevano¹⁷, Laurent Villard¹⁸, Nathalie Villeneuve¹⁹, Gunnar M Buyse⁵, Michelle Demos³, Ingrid E Scheffer²⁰, Nicola Specchio^{1**}

*Both the authors equally contributed to this paper

Affiliations

¹Rare and Complex Epilepsy Unit, Department of Neuroscience, Bambino Gesù Children's Hospital IRCCS, Member of European Reference Network EpiCARE, Rome, Italy

²University of Alabama at Birmingham, Department of Pediatric Neurology, Birmingham, AL, USA

This is the author manuscript accepted for publication and has undergone full peer review but has not been through the copyediting, typesetting, pagination and proofreading process, which may lead to differences between this version and the [Version of Record](#). Please cite this article as [doi: 10.1111/EPL.16582](https://doi.org/10.1111/EPL.16582)

This article is protected by copyright. All rights reserved

³Division of Neurology, Department of Pediatrics, University of British Columbia and BC Children's Hospital, Vancouver, BC, Canada.

⁴Service de Génétique, Hospices Civils de Lyon - Lyon – France and Institut Neuromyogène, Equipe Métabolisme énergétique et développement neuronal, CNRS UMR 5310, INSERM U1217, Université Lyon 1 - Lyon - France

⁵Pediatric Neurology, University Hospitals Leuven, Leuven, Belgium

⁶Department of Pediatrics, Asahikawa Medical University, Asahikawa, Japan

⁷Department of Pediatric Neurology, Femme Mère Enfant Hospital, Hospices Civils de Lyon, France

⁸Department of Pediatric Neurology, Miyagi Children's Hospital, Sendai 989-3126, Japan

⁹Department of Pediatrics, Tohoku University Graduate School of Medicine, Sendai, Japan and Department of Pediatrics, First Affiliated Hospital of Xi'an Jiaotong University, Xi'an, China

¹⁰Department of Pediatrics, Tohoku University Hospital, Sendai, Japan

¹¹Department of Pediatrics, Tohoku University Hospital, Sendai, Japan and Division of Child Development, Department of Preventive Medicine and Epidemiology, Tohoku Medical Megabank Organization, Tohoku University, Sendai, Japan

¹²Department of Development and Regeneration, University Hospitals KU Leuven, Leuven, Belgium

¹³Department of Pediatrics, University of Texas Southwestern, Dallas, Texas, USA

¹⁴Genetics and Rare Diseases Research Division, Bambino Gesù Children's Hospital IRCCS, Rome, Italy

¹⁵Department of Child Neurology, National Center Hospital, National Center of Neurology and Psychiatry, Tokyo, Japan

¹⁶Hudson Alpha Institute for Biotechnology, Huntsville, AL, USA

¹⁷Department of Neuroscience, Bambino Gesù Children's Hospital IRCCS, Member of European Reference Network EpiCARE, Rome, Italy

¹⁸Aix Marseille University, Inserm, MMG, Marseille, France

¹⁹APHM, Department of Pediatric Neurology, Hopital de la Timone, Marseille, France

²⁰University of Melbourne, Austin Health, and Royal Children's Hospital, Florey and Murdoch Institutes, Melbourne, Australia

Number of text pages: 17

Number of words: ~~2067~~2179

Number of references: 18

Number of figures: 1

Number of tables: 1

ORCID

Marina Trivisano: 0000-0002-9841-8581

Nicola Specchio: 0000-0002-8120-0287

**Corresponding Author:

Nicola Specchio, MD, PhD

Department of Neuroscience, Bambino Gesù Children's Hospital, IRCCS, Rome

P.zza S. Onofrio 4, 00165, Rome, Italy

Tel. +39 68592645; fax +390668592463

e-mail: nicola.specchio@opbg.net

Summary

Fibroblast-growth-factor homologous factor (*FHFI*) gene variants have recently been associated with developmental and epileptic encephalopathy (DEE). *FHFI* encodes a cytosolic protein that modulates neuronal sodium channel gating. We aim to refine the electro-clinical phenotypic spectrum of patients with pathogenic *FHFI* variants. We retrospectively collected clinical, genetic, neurophysiologic, neuroimaging data of 17 patients with *FHFI*-DEE.

Sixteen patients had recurrent heterozygous *FHFI* missense variants: fourteen had the recurrent p.Arg114His variant and two had a novel likely pathogenic variant p.Gly112Ser. The p.Arg114His variant is associated with an earlier onset and more severe phenotype. One patient carried a chromosomal microduplication involving *FHFI*. Twelve patients carried a *de novo* variant, five (29.5%) inherited from parents with gonadic or somatic mosaicism. Seizure onset was between 1

day and 41 months, in 76.5% it was within 30 days. Tonic seizures were the most frequent seizure type. Twelve patients (70.6%) had drug-resistant epilepsy, 14 (82.3%) intellectual disability, 11 (64.7%) behavioral disturbances. Brain MR showed mild cerebral and/or cerebellar atrophy in 9 patients (52.9%). Overall, our findings expand and refine the clinical, EEG and imaging phenotype of patients with *FHFI*-DEE which is characterized by early onset epilepsy with tonic seizures, associated with moderate to severe ID and psychiatric features.

Keywords: Developmental and epileptic encephalopathy, *FHFI*, *FGF12*, epilepsy, genetic, neonatal onset

Introduction

Developmental and epileptic encephalopathies (DEEs) are clinically and genetically heterogeneous severe neurodevelopmental disorders¹. DEEs often start in infancy or early childhood and are severe conditions characterized by multiple seizure types, frequent epileptiform activity on EEG, and developmental slowing or regression². To date, a genetic etiology can be identified in more than 30% of cases, 60-80% for epilepsies with neonatal onset^{3,4}. Most patients have *de novo* pathogenic variants in genes encoding neuronal ion channels or proteins involved in synaptic transmission, regulatory, and developmental functions².

Recently, *de novo* mutations in fibroblast-growth-factor homologous factor 1 (*FHFI*) gene, encoding a voltage-gated sodium channel subunit (Nav1.6) binding protein, have been reported in patients with severe epilepsies⁵⁻¹¹. Nevertheless, a definite clinical phenotype has not clearly emerged. The recurrent missense variants of *FHFI* generally occur mostly as a *de novo* event in these patients and have been demonstrated to lead to a gain-of-function of the voltage-gated sodium channel (Nav1.6), thus increasing neuronal excitability^{9,11}.

The aim of this study is to report a large series of patients with pathogenic *FHFI* variants, including patients already published and new ones, in order to further delineate the phenotypic spectrum of *FHFI*-DEE, inform management and prognosis, and identify genotype-phenotype correlation.

Methods

This is an international retrospective multicenter study. We ascertained patients with *FHFI*-related epilepsy, from 14 epilepsy centers (Belgium, Canada, China, France, Italy, Japan, Poland, United Kingdom, and USA). Patients #A-K and #Q have been previously reported and we obtained additional information on all cases⁵⁻¹¹. Only the genetic variant has been reported for patient #L¹². For each patient, the referring physician completed a detailed medical questionnaire including demographic data, *FHFI* variant, family history, age at epilepsy onset, seizure semiology and frequency, EEG features, neurological examination, comorbidities, brain imaging and treatment.

We reported all the collected data and we correlated age at epilepsy onset, seizure semiology and SE occurrence, developmental delay, and MR findings with the genotypes: p.Arg114His, c.334G>A and *FHFI* microduplication.

The study was approved by the local institutional ethics committees. Written informed consent was obtained from all patients and parents or legal guardians. Epileptic seizures were classified according to the International League Against Epilepsy (ILAE) Classification^{1,13}.

Results

We ascertained 17 patients with *FHFI*-DEE, including 12 cases previously described. Median age at study was 8.7±8.59 years (range 1 month - 33 years); seven (41.2%) patients were female. All cases were sporadic except for two siblings (#A,B). Clinical, EEG, neuroimaging and genetic details are summarized in Table 1.

FHFI pathogenic variants (NM_021032.4)

Two heterozygous missense mutations were identified: three recurrent c.341G>A, p.(Arg114His) was present in 14 patients, whereas two unrelated patients had a novel missense variant: c.334G>A, p.(Gly112Ser) (#P,Q). They were localized in the same protein domain. In silico predictions for the p.(Gly112Ser) variant were very similar to the recurrent p.(Arg114His): CADD=28.3, Polyphen-2=Pathogenic, Mutation Taster = Pathogenic, and SIFT=Tolerated. According to the standards and guidelines for the interpretation of sequence variants of the ACMG, this variant could be classified as likely pathogenic (PS2, PP3, PM2, PP5). It was absent from the gnomAD database of control individuals but had been reported once in ClinVar as likely pathogenic in a patient with developmental and epileptic encephalopathy (RCV000626031.1).

In addition, one patient (#I) carried a chromosomal microduplication including the whole *FHFI* gene (0.58-Mb gain, arr[hg19] 3q28q29 (191876978_192454675)x1). *FHFI* pathogenic variants were *de novo* in 12 patients. Five patients (29.5%) inherited the variant from a parent, unaffected or affected with a milder epilepsy phenotype, who had the variant present but with mosaicism with variant allele fractions 0 (germline mosaicism) to 7-152%. **Patient #J inherited the *FHFI* variant from his unaffected mother who had somatic mosaicism (blood leukocytes showed a variant allele fraction of 11.7% - 11/94 clones). Two patients inherited the variant from their affected parents: patient #O from his 23 year-old father who had a drug-resistant epilepsy since the age of 8 months, carrying a somatic mosaicism (blood leukocyte variant allele fraction of 7% - 10/1479 reads); and patient #P from his mother who had epilepsy during infancy (blood leukocyte variant allele fraction of 52% - 178/338 reads). In one family (#A,B), paternal germline mosaicism was presumed based on the occurrence of one epileptic seizure when the father was 5 years old (Table 1).**

Epilepsy

Seizure onset ranged from 1 day to 3 years 5 months. In thirteen patients (76.5%), seizures onset was within 30 days. Tonic seizures were the most common seizure type (15/17, 88.2%), and were associated with autonomic signs such as apnea (5/15, 33.3%) and bradycardia (2/15, 13.3%). Fourteen patients developed additional seizures, including focal to bilateral tonic-clonic (n=11), myoclonic (n=2), atonic (n=2), epileptic spasms (n=2), absence (n=1) and generalized tonic-clonic (n=1) after the age of 3 years and 5 months. Status epilepticus (SE) occurred in 8 (47%) patients. Seizure frequency was highly variable, from multiple per day to long seizure-free periods lasting up to several years (12 years for patient #J). Following ILAE classification¹, eight patients had combined generalized and focal epilepsy, seven presented focal epilepsy, and two unknown epilepsy.

Twelve patients (70.6%) had drug resistant epilepsy, while five (#F,G,O,P,Q) achieved good seizure control with different drug combinations. Drugs most commonly used were phenobarbital and phenytoin. Twelve patients were treated with phenytoin with a transient effect in six (#A,B,D,F,I,K). Data on response to other drugs (phenobarbital, rufinamide, lamotrigine, carbamazepine and vigabatrin) were not conclusive. Ketogenic diet and vagal nerve stimulation were beneficial in patients #N and #D respectively.

Two siblings (#A,B) died at age 7 and 3.5 years from SE and unknown cause, respectively.

EEG studies

At seizure onset, EEG was available in 13 patients: background activity was slow in six (46.1%), discontinuous in two (15.4%), normal in four (30.8%), one patient at onset had a suppression-burst pattern (7.7%). Nine patients (69.2%) had multifocal spikes, and two (15.4%) had focal spikes. Discontinuous and suppression burst EEG patterns were seen between 2 and 7 days of life. During follow-up, 12 patients (70.6%) showed increased background slowing with marked suppression in one case (#J), 12 patients showed increased interictal focal or multifocal spikes. Four patients also had diffuse spike and wave discharges.

Ictal EEGs were reported as focal (with rapid spread to bilateral regions) or generalized with low voltage fast activity, followed by diffuse rhythmic spikes and postictal suppression (Fig.1).

Other neurologic findings

Intellectual disability (ID) was severe in seven patients, moderate in seven and mild in one; nine were non-verbal. Out of 14 patients older than 18 months, nine walked independently, while six of them were ataxic, and five never walked. Three patients had cortical visual impairment (#A,B,C), one nystagmus (#G). In 14 out of 17 patients with neonatal onset epilepsy developmental delay was

not noted before seizure onset, in the remaining three patients with onset between 4 months and 3 years and 5 months the development was reported as normal before seizure onset.

Brain MR findings

Brain MR was normal in 11/15 patients who had imaging within the first year of life. The remaining four patients had: a mild Chiari I malformation (#G), T2 weighted hyperintensity of the parietal areas, cerebellum and brainstem (#H), and mild cerebral atrophy (#K,L) (Fig.2). During follow-up, in four patients MR remained normal. Five patients developed cerebellar atrophy and one of them also bilateral mesial temporal sclerosis. Two patients (#I,J) had their first brain MR later in life, between the age of 3 and 7 years, revealing mild cerebral and cerebellar atrophy (Fig.2). Overall nine out of 17 patients (52.9%) had cerebral (n=5) and/or cerebellar (n=5) atrophy on brain MR, which was progressive in six patients.

Genotype-phenotype correlation

Seizures onset was before the age of 42 days in all 14 patients with the p.Arg114His variant (13 within 30 days, and 10 out of them within eight days of life). Seizure onset was at 4 months in both children with the p.Gly112Ser variant (#P-Q). Patient (#I) with *FHF1* duplication developed seizures at age 3 years 5 months.

Twelve out of 14 patients (85.7%) with the p.Arg114His variant had moderate to severe ID, while the two patients with the p.Arg114His mutation had normal development (#P) and one moderate ID (#O). Brain MR abnormalities were recurrent in patients with p.Arg114His variant, while both patients with p.Gly112Ser variant had normal brain MR.

Discussion

We present a large cohort of individuals with *FHF1*-DEE, incorporating twelve previously published case reports, and refine the phenotypic spectrum.

FHFs are small cytosolic proteins that interact with the cytoplasmic tails of voltage-gated sodium channels (Na_v1.6), encoded by *SCN8A*, and promote excitability by elevating the voltage dependence of neuronal sodium channel fast inactivation⁹.

Siekierska *et al.* were the first ever to link the *FHF1* gene to an early-onset epileptic encephalopathy, also demonstrating a gain-of-function effect of the FHF1 mutant protein (p.Arg114His)⁹. The prevalence of *FHF1*-DEE has not been estimated, however it seems to be rare as only 12 patients have been reported since 2016⁵⁻¹¹ and we collected only 5 additional new patients. Interestingly, complex chromosomal rearrangements involving 9p deletion and the 3q28q29 microduplication involving *FHF1* have been recently described in 16 patients. However, only 3 out of 16 had epilepsy¹⁴, far less than patients with *FHF1* missense variants.

As previously reported, the *FHF1* p.Arg114His missense mutation is a hotspot locus and acts in a gain-of-function fashion on voltage-gated sodium channels⁹. A gain-of-function mechanism has also been invoked for the p.Gly112Ser variant and *FHF1* duplication^{10,14}.

In terms of genotype-phenotype correlation, we found that patients with the recurrent p.Arg114His missense mutation had an earlier epilepsy onset, mainly in the neonatal period, with severe developmental impairment and psychiatric features. Patients with the p.Gly112Ser variant and the *FHF1* duplication, had later epilepsy onset, after the age of four months, and a milder clinical phenotype in terms of development. Conversely, there were no significant differences between the two missense variants, in terms of seizure semiology. Evolution to SE was frequent and, in about one third of patients, SE was recurrent during life.

The clinical outcome of patients with *FHF1* pathogenic variants was poor in most of patients. ID was moderate or severe in 76.47% of patients, and a developmental regression was observed in 47.1%. Patients with the *FHF1* p.Arg114His mutation had even poorer outcome with a moderate-severe ID in 78.6% of cases, while patients with the p.Gly112Ser mutation had normal development or moderate ID. Because of neonatal seizures onset, in most of patients it was difficult to ascertain the role of epilepsy in developmental delay.

The retrospective nature of this study does not allow to draw any firm conclusions about the efficacy of specific anti-seizure medications (ASM). However, it is worth noting that phenytoin, was effective in six patients (35.3%), confirming what was observed in single cases^{10,11}. The efficacy of sodium channel blocking drugs, such as phenytoin, could be explained by the interaction between *FHF1* and the Na_v1.6 sodium channel subunit, encoded by *SCN8A*. In *SCN8A*-DEE, epilepsy is responsive to sodium channel blockers¹⁵⁻¹⁶.

Brain MR showed no specific abnormalities at seizure onset, while 52.9% of patients had cerebral and/or cerebellar atrophy on brain MR during follow-up, which was progressive in six patients, mostly in patients with p.Arg114His mutation.

The overall mortality (11.8%) is high compared with other epilepsies, but comparable with *SCN8A*-DEE and *SCN2A*-DEE¹⁷. Two patients of our cohort died during infancy: one died during SE, while the other of unknown cause, consistent with possible SUDEP. Both of them carried the recurrent p.Arg114His mutation, which is associated with the poorer phenotype.

With regard to inheritance, as observed in other gene related DEEs¹⁸, the majority of mutations arise *de novo*; although it is remarkable that in 29.5% of cases, somatic or gonadal mosaicism was reported in a parent. Because of the possibility of undetected gonadal or somatic mosaicism, it is critical to offer reproductive counseling to couples who have a child with *FHF1*-DEE regardless of whether the disease-causing mutation has been detected in a parent or not¹⁸.

Comparing *FHFI*-DEE with the other neonatal onset genetic DEEs (such as *SCN2A*, *KCNQ2*, *SCN8A*), they share a high occurrence of tonic seizures. Cerebellar atrophy has previously been reported in DEEs associated with mutations in several other genes including those encoding voltage-gated sodium channel subunits such as *SCN8A*¹⁵. Among other early onset DEEs, *SCN8A*-DEE seems to be the condition which *FHFI*-DEE share more features, such as seizure type, response to drugs and cerebellar atrophy and these common features might be due to the interaction between *FHFI* and the Na_v1.6 sodium channel subunit, encoded by *SCN8A*.

Overall, we described the phenotype of 17 patients with *FHFI*-DEE collected through an international multicenter collaboration. Most of the patients presented with drug-resistant epilepsy and, even if most of the drugs were not effective, a slight improvement was reached with the use of sodium channel blockers. EEG showed mainly multifocal abnormalities, not specific for this condition.

Our findings expand and refine the clinical, EEG and imaging phenotype of patients with *FHFI*-DEE which is characterized by an early onset epilepsy with tonic seizures, associated with moderate to severe ID and psychiatric features. Further experimental studies are needed to shed light on the underlying pathophysiology of *FHFI*-DEE in order to inform management and treatment, define the natural history, and prognostic factors for outcome.

Acknowledgments

We would like to thank the patients and their families for participation in this study.

Disclosure

The authors have no conflicts of interest to report. We confirm that we have read the Journal's position on issues involved in ethical publication and affirm that this report is consistent with those guidelines.

References

1. Scheffer IE, Berkovic S, Capovilla G, Connolly MB, French J, Guilhoto L, et al. ILAE classification of the epilepsies: Position paper of the ILAE Commission for Classification and Terminology. *Epilepsia* 2017;58:512-21.
2. Trivisano M, Specchio N. What are the epileptic encephalopathies? *Curr Opin Neurol.* 2020 Feb 7;10.1097/WCO.0000000000000793. doi:10.1097/WCO.
3. Roctus A, Olson HE, Smith L, Keith LG, El Achkar C, Taylor A, et al. Genetic diagnoses in epilepsy: The impact of dynamic exome analysis in a pediatric cohort. *Epilepsia* 2020;61:249-58.
4. Symonds JD, McTague A. Epilepsy and developmental disorders: Next generation sequencing in the clinic. *Eur J Paediatr Neurol.* 2020;24:15-23.
5. Takeguchi R, Haginoya K, Uchiyama Y, Fujita A, Nagura M, Takeshita E, et al. Two Japanese cases of epileptic encephalopathy associated with an FGF12 mutation. *Brain Dev* 2018;40:728-32.
6. Villeneuve N, Abidi A, Cacciagli P, Mignon-Ravix C, Chabrol B, Villard L, et al. Heterogeneity of FHF1 related phenotype: Novel case with early onset severe attacks of apnea, partial mitochondrial respiratory chain complex II deficiency, neonatal onset seizures without neurodegeneration. *Eur J Paediatr Neurol* 2017;21:783-6.
7. Guella I, Huh L, McKenzie MB, Toyota EB, Bebin EM, Thompson ML, et al. De novo FGF12 mutation in 2 patients with neonatal-onset epilepsy. *Neurol Genet* 2016;2:e120.
8. Al-Mehmadi S, Splitt M, Ramesh V, DeBrosse S, Dessoffy K, Xia F, et al. FHF1 (FGF12) epileptic encephalopathy. *Neurol Genet* 2016;2:e115.
9. Siekierska A, Isrie M, Liu Y, Scheldeman C, Vanthillo N, Lagae L, et al. Gain-of-function FHF1 mutation causes early-onset epileptic encephalopathy with cerebellar atrophy. *Neurology* 2016;86:2162-70.
10. Shi RM, Kobayashi T, Kikuchi A, Sato R, Uematsu M, An K, et al. Phenytoin-responsive epileptic encephalopathy with a tandem duplication involving FGF12. *Neurol Genet* 2017;3:e133.
11. Paprocka J, Jezela-Stanek A, Koppolu A, Rydzanicz M, Kosińska J, Stawiński P, et al. FGF12p.Gly112Ser variant as a cause of phenytoin/phenobarbital responsive epilepsy. *Clin Genet* 2019;96:274-5.
12. Epilepsy Genetics Initiative. The Epilepsy Genetics Initiative: Systematic reanalysis of

- diagnostic exomes increases yield. *Epilepsia* 2019;60:797-806.
13. Fisher RS, Cross JH, French JA, Higurashi N, Hirsch E, Jansen FE, et al. Operational classification of seizure types by the International League Against Epilepsy: Position Paper of the ILAE Commission for Classification and Terminology. *Epilepsia* 2017;58:522-30.
 14. Oda Y, Uchiyama Y, Motomura A, Fujita A, Azuma Y, Harita Y, et al. Entire FGF12 duplication by complex chromosomal rearrangements associated with West syndrome. *J Hum Genet* 2019;64:1005-14.
 15. Gardella E, Marini C, Trivisano M, Fitzgerald MP, Alber M, Howell KB, et al. The phenotype of SCN8A developmental and epileptic encephalopathy. *Neurology* 2018;91(12):e1112-24.
 16. Oyrer J, Maljevic S, Scheffer IE, Berkovic SF, Petrou S, Reid CA. Ion Channels in Genetic Epilepsy: From Genes and Mechanisms to Disease-Targeted Therapies. *Pharmacol Rev* 2018;70:142-73.
 17. Berg T, Nickels K, Wirrel C, Geerts AT, Callenbach PM, Arts WF, et al. Mortality risk in new-onset childhood epilepsy. *Pediatrics* 2013; 132(1):124-31
 18. Myers CT, Hollingsworth G, Muir AM, Schneider AL, Thuesmann Z, Knupp A, et al. Parental Mosaicism in “De Novo” Epileptic Encephalopathies. *The New England Journal of Medicine* 2018;378,1646-8.

Figure Legends

Figure 1. Brain MR of patients #L and #I (a-i), and Ictal EEG of patient #L (j).

Patient #L at the age of 2 years 3 months (a-c) and 2 years 7 months (d-f): cerebral atrophy, with enlarged subarachnoid spaces around the frontal and insular lobes, without significant progression of the atrophy. Patient #I at the age of 8 years (g-i): mild cerebral and cerebellar atrophy with enlarged subarachnoid spaces around the frontal and insular lobes and cerebellar folia. Ictal EEG of patient #L at the age of 42 days (j). Ictal discharge starts with diffuse bilateral, symmetrical, low-voltage fast activity, increasing in amplitude and decreasing in frequency. The patient has a massive tonic contraction with perioral cyanosis and sialorrhea. Polygraphic recording shows ictal bradycardia at seizure onset for about 5 seconds concomitant with the beginning of the tonic phase (see bilateral contraction of upper limb in deltoids). Afterwards, the patient appears floppy and pale associated with a brief compensatory tachycardia. The seizure spontaneously ends after 86 seconds.

Table 1

Summary of molecular, clinical, EEG, and neuroimaging features of all published and unpublished patients with *FHF1* developmental and epileptic encephalopathies.

PATIENT ID	A	B	C	D	E	F	G	H	I	J	K	L	M	N	O	P	Q
Reference	Siekierska et al. 2016	Siekierska et al. 2016	Al-mehmadi et al. 2016	Al-mehmadi et al. 2016	Al-mehmadi et al. 2016	Guella et al. 2016	Guella I. et al. 2016	Villeneuve et al. 2017	Shi RM. et al. 2017	Takeguchi R. et al. 2018	Takeguchi R. et al. 2018	Epilepsy Genetics Initiative, 2019 *phenotype unpublished	unpublished	unpublished	unpublished	unpublished	Paprocka et al. 2019
Gender/ Age at last observation/death (cause)	F/died age 7y (SE)	M/died age 3y6m (unknown cause)	M/3y	F/16y	F/8y	F/3y3m	F/15y	M/9y	M/15y1m	M/33y3m	M/2y6m	M/5y8m	F/1 m	F/13y	M/2y10m	M/4y2m	M/4y6m
<i>FHF1</i> variant, inheritance	c.341G>A* presumed gonadal mosaicism	c.341G>A* presumed gonadal mosaicism	c.341G>A <i>de novo</i>	c.341G>A <i>de novo</i>	c.341G>A <i>de novo</i>	c.341G>A <i>de novo</i>	c.341G>A <i>de novo</i>	c.341G>A <i>de novo</i>	arr[hg19] 3q28q29 x1, 0.58-Mb gain, including <i>FHF1</i> gene, <i>de novo</i>	c.341G>A^ inherited, see legend	c.341G>A <i>de novo</i>	c.341G>A <i>de novo</i>	c.341G>A <i>de novo</i>	c.341G>A <i>de novo</i>	c.341G>A [§] inherited, see legend	c.334G>A [#] inherited, see legend	c.334G>A <i>de novo</i>
EPILEPSY																	
Epilepsy onset	14d	28d	2d	42d	2d	2d	2d	1d	3y5m	7d	1d	31d	2d	3d	8d	4m	4m
Seizure type	TS	TS	FTS, FBTCs	FTS, MS, FBTCs	FTS, FS	FTS	FS, FBTCs	AS, FS	GTCS, FS, FTS	TS, ES	FTS, FS, FBTCs	TS	FS FTS	A, FTS, FBTCs	FS, TS, FBTCs	TS, FBTCs	TS, MS, ES, FTS, FBTCs
Epilepsy Type	Combined generalized and focal epilepsy	Combined generalized and focal epilepsy	Focal epilepsy	Combined generalized and focal epilepsy	Focal epilepsy	Focal epilepsy	Focal epilepsy	Combined generalized and focal epilepsy	Combined generalized and focal epilepsy	Focal epilepsy	Focal epilepsy	Combined generalized and focal epilepsy	Focal epilepsy	Combined generalized and focal epilepsy	Unknown	Unknown	Combined generalized and focal epilepsy
SE (frequency)	frequent	infrequent	frequent	frequent	frequent	no	n.a.	n.a.	no	monthly	no	yes (twice)	no	frequent	yes (twice)	no	no
EEG																	
Interictal EEG	Slow BG, multifocal SW (onset)	Slow BG, multifocal SW (onset)	Slow BG, multifocal SW	Slow BG, multifocal SW	Slow BG, multifocal SW	Discontinuous, multifocal SW (onset); increase of diffuse/multi	Slow BG left temporal SW (onset); slow BG and multifocal SW (FU)	Normal BG, multifocal spikes (onset); focal spikes (FU)	Slow BG, Frontal SW (onset); Slow BG, multifocal SW (FU)	Suppression burst (onset); slow BG with focal spikes (FU)	Slow BG, multifocal and diffuse SW (onset); slower BG	Normal BG, multifocal SW (onset); slow BG and multifocal SW (FU)	Discontinuous and multifocal SW (onset); slow BG with	Slow BG, multifocal SW (onset); Slow BG and multifocal	Normal BG multifocal SW (onset) Slow BG and	Normal	Normal (onset); generalized and focal paroxysmal

						focal SW; from 10m normal EEG (FU)					multifocal SW (FU)		increase of diffuse/multi focal SW	and diffuse SW (FU)	posterior SW (FU)		in temporal regions (FU)
Ictal EEG	Generalized onset (tonic seizure)	Generalized onset (tonic seizure)	Focal to bilateral t-c	n.a.	n.a.	Generalized onset	Generalized onset (tonic seizure)	Generalized onset (tonic seizure)	Generalized onset (AS, TS, GTCS) Focal seizures: R or L hemisphere	n.a.	Generalized onset. Seizure activity migrated from one region to another	Diffuse onset	n.a.	L hemisphere; R frontal/front otemporal	R central	n.a.	Generalized polyspikes, spike-SW complexes
TREATMENT																	
ASM	PB, VPA, PHT, GVG, TPM, CZP, PN	PB, VPA, PHT, GVG, TPM	LEV, PB, KD	PHT, PER, VNS	PHT, PRG, PER, VNS	PB, LEV, TPM, PHT, CBZ	PB, TPM, LTG, RUF	PB, GVG, CBZ, CLB, ESM, KD	PB, CLB, VPA, KBr, PHT, LEV, NZP	VPA, PB, PHT, CZP, AZA, PHT, GBP	PB, PN, CBZ, CLB, VPA, ZNS, LEV, KBr, PHT	PB, PHT, CBZ, LEV, RTG, VPA	PB, LEV, PN/PLP, TPM, CBZ, PHT	PB, LEV, PHT, OXC, LCM, CLZ, PER, TPM, VNS, KD	VPA, CZP, LEV, GVG, CBZ, PN, PLP, PB, Folic Acid, Biotine	LEV, VPA, LTG	PB, CBZ, VPA, LEV, GVG, steroids, PHT
ASM efficacy	Resistant to ASMs; best response to PHT	Resistant to ASMs; best response to PHT	Resistant to ASMs	Resistant to ASMs; partially responsive to PHT and VNS	Resistant to ASMs	Responsive to PHT and CBZ	Responsive: to RUF and LTG,	Partially responsive to CBZ	Best response to high dose of PHT	Partially responsive to PHT, CZP and VPA	Best response to PHT and high-dose of PB	Partially responsive to VPA	Resistant to ASMs	Resistant to ASMs	ASMs- responsive	ASMs- responsive	Best response to PB and PHT
DEVELOPMENT																	
ID	severe	severe	severe	severe	moderate	no	moderate	mild	severe	severe	severe	moderate	moderate	moderate	moderate	no	moderate
ASD and other disturbances	stereotypies, absent eye contact, acquired microcephaly	stereotypies, absent eye contact, acquired microcephaly	n.a.	n.a.	yes	no	yes	very tight	yes, stereotypies, absent eye contact	yes, stereotypies, absent eye contact	No, poor eye contact, congenital microcephaly	yes, stereotypies, absent eye contact	No, rapid mood swings, congenital microcephaly	yes, severe obsessive behaviour	yes, stereotypies, absent eye contact	no	yes
BRAIN MR																	
First brain MR/age	Normal/6m	Normal/4m	Normal/5d	Normal/1y	Normal/21d	Normal/3d	Mild Chiari I /14d	Tight T2 weighted hyper intensity of the parietal region, cerebellum	Mild cerebral and cerebellar atrophy/3y	Mild enlargement of lateral ventricle/7y	Mild cerebral atrophy/6m	Mild cerebral atrophy/4m	Normal/5d	Normal/1y	Normal/21d	Normal/4m	Normal/4m

								and brain stem/15d									
Second brain MR/age	Cerebellar atrophy/6y	Cerebellar atrophy/3y	Cerebral atrophy/2y	Cerebellar atrophy/8y	Bilateral mesial temporal sclerosis (R>L), mild prominence of cerebellar folia/12y	No	Mild Chiari I/2y	n.a.	Mild cerebral and cerebellar atrophy/8y	Mild enlargement of lateral ventricle/13 y	Diffuse cerebral atrophy/1y7 m	Mild cerebral atrophy/2y9 m	Normal/10d	Normal/4y	Normal/2y	Normal/3y4 m	No

Table Legend: *= presumed gonadal mosaicism in unaffected parent; ^= inherited from healthy mother (blood leukocyte with a mutant variant allele fraction of 11.7% - 11/94 clones); \$= inherited from affected father with onset of drug-resistant epilepsy at age 8 months (blood leukocyte mutant allele fraction of 7% - 10/1479 reads); #= inherited from affected mother who had epilepsy during infancy (blood leukocyte mutant allele fraction of 52% - 178/338 reads); A= Absences; AS= atonic seizure; ASD= autism spectrum disorder; ASM= anti-seizure medication; AZA= acetazolamide; BG= background activity; CBZ= carbamazepine; CZP= clonazepam; d= days; ES= epileptic spasm; ESM= ethosuximide; F= female; FS= focal seizure; FTS=focal tonic seizure; FBTCS=focal to bilateral tonic clonic seizures; FU= follow-up; GBP= gabapentin; GTCS= generalized tonic-clonic seizure; GVG= vigabatrin; ID= intellectual disability; KBr= potassium bromide; KD= ketogenic diet; L= left; LEV= levetiracetam; LTG= lamotrigine; M= male; m= months; MS= myoclonic seizure; n.a.= not available; NZP= nitrazepam; OXC= oxcarbazepine; PB= phenobarbital; PER= perampanel; PHT= phenytoin; PLP= pyridoxal-5-phosphate; PN= pyridoxine; PRG= pregabalin; R= right; RTG= retigabine; RUF= rufinamide; SE=status epilepticus; SW= spike and wave; TPM= topiramate; TS= tonic seizure; VNS= vagal nerve stimulation; VPA= valproate; y=years; ZNS= zonisamide.



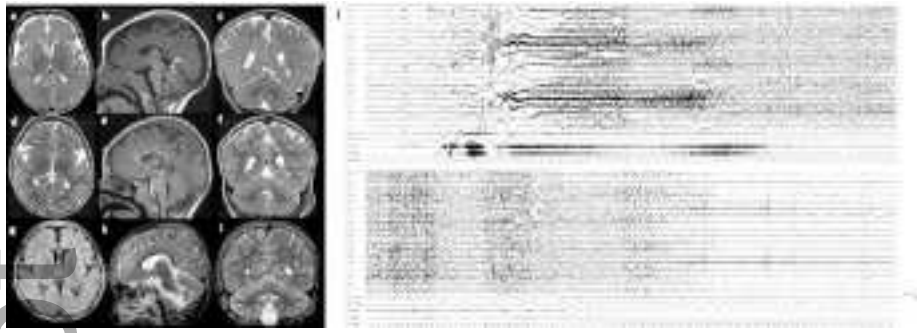

epi_16582_f1.tif



Minerva Access is the Institutional Repository of The University of Melbourne

Author/s:

Trivisano, M;Ferretti, A;Bebin, E;Huh, L;Lesca, G;Siekierska, A;Takeguchi, R;Carneiro, M;De Palma, L;Guella, I;Haginoya, K;Shi, RM;Kikuchi, A;Kobayashi, T;Jung, J;Lagae, L;Milh, M;Mathieu, ML;Minassian, BA;Novelli, A;Pietrafusa, N;Takeshita, E;Tartaglia, M;Terracciano, A;Thompson, ML;Cooper, GM;Vigevano, F;Villard, L;Villeneuve, N;Buyse, GM;Demos, M;Scheffer, IE;Specchio, N

Title:

Defining the phenotype of *FHF1* developmental and epileptic encephalopathy

Date:

2020-07

Citation:

Trivisano, M., Ferretti, A., Bebin, E., Huh, L., Lesca, G., Siekierska, A., Takeguchi, R., Carneiro, M., De Palma, L., Guella, I., Haginoya, K., Shi, R. M., Kikuchi, A., Kobayashi, T., Jung, J., Lagae, L., Milh, M., Mathieu, M. L., Minassian, B. A. ,... Specchio, N. (2020). Defining the phenotype of *FHF1* developmental and epileptic encephalopathy. *EPILEPSIA*, 61 (7), pp.E71-E78. <https://doi.org/10.1111/epi.16582>.

Persistent Link:

<http://hdl.handle.net/11343/276000>