



Minerva Access is the Institutional Repository of The University of Melbourne

Author/s:

Kommos, FKF;Cheasley, D;Wakefield, MJ;Scott, CL;Campbell, IG;Gilks, CB;Gorringe, K

Title:

Primary mucinous ovarian neoplasms rarely show germ cell histogenesis

Date:

2021-03-01

Citation:

Kommos, F. K. F., Cheasley, D., Wakefield, M. J., Scott, C. L., Campbell, I. G., Gilks, C. B. & Gorringe, K. (2021). Primary mucinous ovarian neoplasms rarely show germ cell histogenesis. *Histopathology*, 78 (4), pp.640-642. <https://doi.org/10.1111/his.14297>.

Persistent Link:

<https://hdl.handle.net/11343/276792>

Correspondence – Histopathology

Primary mucinous ovarian neoplasms rarely exhibit a germ cell histogenesis

Felix KF Kommos¹, Dane Cheasley², Matthew J Wakefield^{3,4}, Clare L Scott^{2,3,4}, Ian G Campbell^{2,4}, C Blake Gilks⁵, and Kylie Gorringer^{2,4}

1 Institute of Pathology, University Hospital Heidelberg, Heidelberg, Germany

2 Peter MacCallum Cancer Centre, Melbourne, Australia

3 Walter and Eliza Hall Institute, Parkville, Australia

4 Royal Women's Hospital, University of Melbourne, Parkville, Australia

5 Department of Pathology, Vancouver General Hospital and University of British Columbia, Vancouver, Canada

Corresponding author:

C Blake Gilks, Room 1435, 1st Floor JPPN

Department of Pathology and Laboratory Medicine, Vancouver General Hospital

910 West 10th Avenue, Vancouver, BC, V5Z 1M9, Canada

e-mail: blake.gilks@vch.ca

Conflict of interest statement: The authors declare no conflicts of interest

Word count: 541

Recently, genetic analyses of primary mucinous ovarian tumours (MOT) have considerably enhanced our understanding of the biology of such neoplasms, supporting a progressive model of carcinogenesis from benign/borderline tumours to carcinomas (1). Nevertheless, the histogenesis of these neoplasms remains a subject of discussion and several cell types of origin have been proposed; a proportion of these tumours are associated with Brenner (transitional cell) tumours, therefore some are believed to be derived from metaplastic mucinous

This is the author manuscript accepted for publication and has undergone full peer review but has not been through the copyediting, typesetting, pagination and proofreading process, which may lead to differences between this version and the [Version of Record](#). Please cite this article as doi: [10.1111/HIS.14297](https://doi.org/10.1111/HIS.14297)

This article is protected by copyright. All rights reserved

epithelium lining cystic transitional cell nests (Walthard rests) (2). Rarely, MOT may arise in the context of ovarian teratoma. In such cases genomic studies have shown the mucinous neoplasms to share identical genetic patterns with the adjacent teratoma, indicating a shared cell of origin (3, 4). Ovarian teratoma are believed to develop from a retained oocyte within the ovary. Extensive loss of heterozygosity (LOH) and extremely low mutational burden are the genetic hallmarks of teratoma, implicating meiotic abnormalities during different stages of germ cell evolution in tumour development (4-6). Although a germ cell origin for the subset of MOT associated with teratomas has been confirmed by multiple studies, such tumours with both mucinous and teratomatous components are rare and the incidence of MOT showing the genetic hallmarks of teratoma, among MOT in which no teratoma is identified, remains unknown.

In an attempt to contribute data to the ongoing discussion on the histogenesis of MOT, we studied the incidence of germ cell derived tumours by investigating genetic characteristics of ovarian teratoma in a large multicenter cohort of primary ovarian mucinous neoplasms. Sequencing data from 265 MOT, including 22 mucinous benign cystadenomas, 36 mucinous borderline ovarian tumours (MBT), 180 primary mucinous ovarian carcinoma (MOC) and 27 extraovarian metastases of MOC were analyzed for widespread LOH, the genetic hallmark of teratomas. These cases are part of the Genomic Analysis of Mucinous Tumours (GAMuT) cohort which represents a large international effort to collaboratively study mucinous ovarian cancers and has previously been described in detail, including pathology and clinical review to exclude non-ovarian primary tumours (1, 7). Patients provided informed consent for the use of their specimens for research and this study was conducted according to the Declaration of Helsinki.

We identified one MOC (1/265; 0.4%) from a 47-year-old patient that showed almost complete copy number neutral LOH (Figure 1), strongly suggesting that this tumour developed from a post meiotic germ cell. Targeted sequencing revealed a pathogenic *KRAS* mutation in this case. The MOC was associated with a component of MBT, completely replacing the left ovary. No adjacent teratoma was reported, however the 16 cm mass showed extensive necrosis. This MOT may have developed as a monodermal teratoma (8), may have outgrown a teratomatous component, or there may have been a teratoma present that underwent necrosis. Furthermore, a second case in the cohort was a MBT associated with an ipsilateral mature teratoma, however genetic analysis revealed a heterozygous genotype in this case.

This may either suggest development of both components from a pre-meiotic primordial germ cell (4, 9), or independent development of the MBT and teratoma in this case.

In conclusion our results indicate that MOT of germ cell origin are exceptionally rare, based on analysis of a large series of unselected cases. While a large majority of MOT are of non-germ cell origin, their histogenesis remains incompletely understood.

Acknowledgement: Detailed information on the GAMuT cohort and its collaborators can be found at "<https://gamutstudy.wordpress.com/research-project/study-team/>". DC, MJW, CLS, IGC and KLG performed sequencing and bioinformatic analysis of the GAMuT cohort. FKFK and CBG drafted the manuscript which was reviewed and approved of by all authors.

Bibliography

1. Cheasley D, Wakefield MJ, Ryland GL, Allan PE, Alsop K, Amarasinghe KC, et al. The molecular origin and taxonomy of mucinous ovarian carcinoma. *Nat Commun.* 2019;10(1):3935.
2. Seidman JD, Khedmati F. Exploring the histogenesis of ovarian mucinous and transitional cell (brenner) neoplasms and their relationship with walthard cell nests: A study of 120 tumors. *Arch Pathol Lab Med.* 2008;132(11):1753-60.
3. Kerr SE, Flotte AB, McFalls MJ, Vrana JA, Halling KC, Bell DA. Matching maternal isodisomy in mucinous carcinomas and associated ovarian teratomas provides evidence of germ cell derivation for some mucinous ovarian tumors. *Am J Surg Pathol.* 2013;37(8):1229-35.
4. Heskett MB, Sanborn JZ, Boniface C, Goode B, Chapman J, Garg K, et al. Multiregion exome sequencing of ovarian immature teratomas reveals 2n near-diploid genomes, paucity of somatic mutations, and extensive allelic imbalances shared across mature, immature, and disseminated components. *Mod Pathol.* 2020.
5. Deka R, Chakravarti A, Surti U, Hauselman E, Reefer J, Majumder PP, et al. Genetics and biology of human ovarian teratomas. ii. Molecular analysis of origin of nondisjunction and gene-centromere mapping of chromosome i markers. *Am J Hum Genet.* 1990;47(4):644-55.
6. Surti U, Hoffner L, Chakravarti A, Ferrell RE. Genetics and biology of human ovarian teratomas. i. Cytogenetic analysis and mechanism of origin. *Am J Hum Genet.* 1990;47(4):635-43.
7. Gorringer KL, Cheasley D, Wakefield MJ, Ryland GL, Allan PE, Alsop K, et al. Therapeutic options for mucinous ovarian carcinoma. *Gynecol Oncol.* 2020;156(3):552-60.
8. Clement PB, Young RH. Monodermal teratoma. *Curr Diagn Pathol.* 1995;2:214-21.

9. Cooke SL, Ennis D, Evers L, Dowson S, Chan MY, Paul J, et al. The driver mutational landscape of ovarian squamous cell carcinomas arising in mature cystic teratoma. *Clin Cancer Res.* 2017;23(24):7633-40.

Figure 1: Targeted DNA-sequencing analysis identified one case of mucinous ovarian carcinoma with few changes in copy number (**A**) but widespread loss of heterozygosity in the B allele frequency (**B**), indicating almost complete copy number neutral loss of heterozygosity.

Author Manuscript



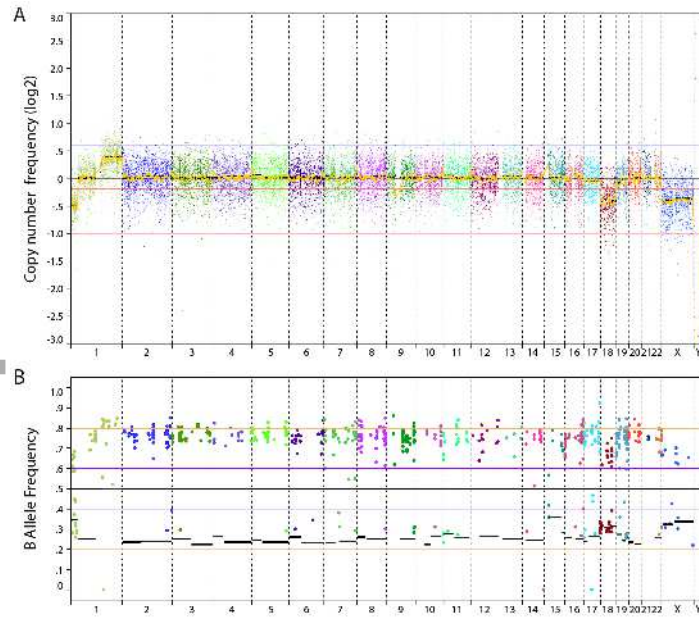

his_14297_f1.jpg