

Minerva Access is the Institutional Repository of The University of Melbourne

Author/s:

De Kock, L;Rivera, B;Revil, T;Thorner, P;Goudie, C;Bouron-Dal Soglio, D;Choong, CS;Priest, JR;Van Diest, PJ;Tanboon, J;Wagner, A;Ragoussis, J;Choong, PFM;Foulkes, WD

Title:

Sequencing of DICER1 in sarcomas identifies biallelic somatic DICER1 mutations in an adult-onset embryonal rhabdomyosarcoma

Date:

2017-06-06

Citation:

De Kock, L., Rivera, B., Revil, T., Thorner, P., Goudie, C., Bouron-Dal Soglio, D., Choong, C. S., Priest, J. R., Van Diest, P. J., Tanboon, J., Wagner, A., Ragoussis, J., Choong, P. F. M. & Foulkes, W. D. (2017). Sequencing of DICER1 in sarcomas identifies biallelic somatic DICER1 mutations in an adult-onset embryonal rhabdomyosarcoma. *British Journal of Cancer*, 116 (12), pp.1621-1626. <https://doi.org/10.1038/bjc.2017.147>.

Persistent Link:

<https://hdl.handle.net/11343/259484>

License:

[CC BY-NC-SA](#)

Keywords: sarcoma; DICER1; mutations; biallelic; embryonal rhabdomyosarcoma

Sequencing of *DICER1* in sarcomas identifies biallelic somatic *DICER1* mutations in an adult-onset embryonal rhabdomyosarcoma

Leanne de Kock^{1,2}, Barbara Rivera^{1,2}, Timothée Revil³, Paul Thorner^{4,5}, Catherine Goudie⁶, Dorothee Bouron-Dal Soglio⁷, Catherine S Choong^{8,9}, John R Priest¹⁰, Paul J van Diest¹¹, Jantima Tanboon^{12,13}, Anja Wagner¹⁴, Jiannis Ragoussis³, Peter FM Choong¹⁵ and William D Foulkes^{*,1,2,16}

¹Department of Human Genetics, McGill University, 1205 Dr. Penfield Avenue, Stewart Biology Building, Room N5/13, Montréal, QC H3A 1B1, Canada; ²Lady Davis Institute, Segal Cancer Centre, Jewish General Hospital, 3755 Cote Sainte Catherine Road, Montréal, QC H3T 1E2, Canada; ³McGill University and Genome Quebec Innovation Centre, 740 Dr Penfield Avenue, Montréal, QC H3A 0G4, Canada; ⁴Division of Pathology, Hospital for Sick Children, 555 University Avenue, Toronto, ON M5G 1X8, Canada; ⁵Department of Laboratory Medicine and Pathobiology, University of Toronto, 1 King's College Circle, Toronto, ON M5S 1A8, Canada; ⁶Department of Paediatrics, McGill University, 1001 Décarie Boulevard, Montréal, QC H4A 3J1, Canada; ⁷Department of Pathology, CHU-Sainte Justine and University of Montréal, Montréal, QC H3T 1C4, Canada; ⁸Princess Margaret Hospital for Children, Roberts Road, Subiaco, WA 6008, Australia; ⁹The University of Western Australia, 35 Stirling Highway, Perth, WA 6009, Australia; ¹⁰Minneapolis, MN 55454, USA; ¹¹Department of Pathology, University Medical Center Utrecht, Heidelberglaan 100, Utrecht 3584 CX, The Netherlands; ¹²Department of Pathology, Siriraj Hospital, Bangkok Noi, Bangkok 10700, Thailand; ¹³Faculty of Medicine, Mahidol University, Bangkok Noi, Bangkok 10700, Thailand; ¹⁴Department of Clinical Genetics, Erasmus MC University Medical Center, Wytemaweg 80, Rotterdam 3015 CN, The Netherlands; ¹⁵Department of Surgery, St. Vincent's Hospital Melbourne, University of Melbourne, 41 Victoria Parade, Melbourne, VIC 3065, Australia and ¹⁶Department of Medical Genetics, Research Institute of the McGill University Health Centre, 1001 Décarie Boulevard, Montréal, QC H4A 3J1, Canada

Background: Sarcomas are rare and heterogeneous cancers. We assessed the contribution of *DICER1* mutations to sarcoma development.

Methods: The coding region of *DICER1* was sequenced in 67 sarcomas using a custom Fluidigm Access Array. The RNase III domains were Sanger sequenced in six additional sarcomas to identify hotspot *DICER1* variants.

Results: The median age of sarcoma diagnosis was 45.7 years (range: 3 months to 87.4 years). A recurrent embryonal rhabdomyosarcoma (ERMS) of the broad ligament, first diagnosed at age 23 years, harboured biallelic pathogenic somatic *DICER1* variants (1 truncating and 1 RNase IIIb missense). We identified nine other *DICER1* variants. One somatic variant (p.L1070V) identified in a pleomorphic sarcoma and one germline variant (c.2257-7A>G) may be pathogenic, but the others are considered to be benign.

Conclusions: We show that deleterious *DICER1* mutations underlie the genetic basis of only a small fraction of sarcomas, in particular ERMS of the urogenital tract.

*Correspondence: Dr WD Foulkes; E-mail: william.foulkes@mcgill.ca

Received 29 November 2016; revised 25 April 2017; accepted 26 April 2017; published online 18 May 2017

© 2017 Cancer Research UK. All rights reserved 0007–0920/17

Sarcomas are a rare group of histologically and genetically heterogeneous tumours of mesenchymal origin (Fletcher *et al*, 2013). Most sarcomas arise sporadically. However, a small number of cases manifest in individuals with germline mutations in genes associated with cancer predisposition syndromes, such as *TP53*, *NF1*, *RBI*, *APC*, *RECQL4*, and *HRAS* (Fletcher *et al*, 2013; Ballinger *et al*, 2016; Thomas and Ballinger, 2016). The age of onset of sarcomas is often lower than that observed for most epithelial cancers and, as such, the heritable proportion of sarcomas is likely to be higher than is currently documented (Fletcher *et al*, 2013; Thomas and Ballinger, 2016). Along with translocations, intra-exonic somatic mutations may also contribute to sarcoma development. In a heterogeneous series of 811 next-generation-sequenced sarcomas, the Cancer Genome Atlas Research Network identifies *TP53*, *PIK3CA*, *ATRX*, *PCLO*, and *LRP1B* to be the five most frequently somatically mutated genes (Supplementary Tables S1a and S1b) (cBioPortal for Cancer Genomics).

There are rare reports of sarcomas arising in the context of the DICER1 syndrome (Foulkes *et al*, 2011; Rio Frio *et al*, 2011; Kim *et al*, 2013; Doros *et al*, 2014; Schultz *et al*, 2016), a rare paediatric tumour predisposition syndrome caused by germline mutations in *DICER1* (OMIM 601200). Priest *et al* (1996) noted the occurrence of paediatric-onset sarcomas co-occurring with pleuropulmonary blastoma, a tumour now known to be prototypic of the syndrome. Hill *et al* (2009) further substantiated the association by reporting sarcomas in germline *DICER1* mutation carriers. Subsequent reports of sarcomas in *DICER1* germline-mutated patients include a para-spinal rhabdomyosarcoma in a 20-year-old (Rio Frio *et al*, 2011) and a pleomorphic sarcoma of the thigh (consistent with a leiomyosarcoma) in a 26-year-old (Foulkes *et al*, 2011). A cervical primitive neuroectodermal tumour (Ewing/cPNET) was also reported in a germline *DICER1*-mutated patient (Foulkes *et al*, 2011). However, as testing for characteristic second somatic *DICER1* RNase IIIb mutations (Foulkes *et al*, 2014) was not performed, it is not possible to discern whether the lesions are manifestations of the syndrome or co-incidental occurrences. In contrast, an Askin/Ewing family tumour that arose in a 13-year-old germline *DICER1* mutation carrier (for more details, see de Kock *et al*, 2014b) was not found to harbour a characteristic RNase IIIb hotspot mutation (Foulkes, unpublished data). There are also several reports of somatic *DICER1* RNase IIIb hotspot mutations in uterine carcinosarcoma (Table 1 and Supplementary Table S1c).

More recently, *DICER1* mutations have been strongly implicated in the pathogenesis of embryonal rhabdomyosarcoma (ERMS) of the uterine cervix (cERMS) (Tomiak *et al*, 2014; de Kock *et al*, 2016) the ovary (de Kock *et al*, 2015), and anaplastic sarcoma of the kidney (D1ASK) (Doros *et al*, 2014; Wu *et al*, 2016). Characteristic hotspot *DICER1* RNase IIIb mutations were identified in the three aforementioned lesions. Biallelic somatic *DICER1* mutations were similarly detected in a case of adult-onset cERMS (de Kock *et al*, 2016).

Despite the above evidence, the true contribution of *DICER1* mutations to sarcomas is not yet known. In this study, we aimed to uncover the contribution of *DICER1* mutations to a convenience sample of 61 predominantly adult-onset sarcomas of various subtypes. We recruited an additional 12 Ewing sarcomas consequent to the observation of a cPNET/Ewing and Askin/Ewing family tumour in DICER1 kindred, as described above, for a total of 73 sarcomas.

MATERIALS AND METHODS

Patients and samples. We collected 73 sarcomas of 24 different subtypes, as detailed in the Supplementary Materials and Methods. Age of diagnosis ranged from ages 3 months to 87.4 years (median

age 45.7 years), and 38 of the patients were female and 35 were male. This study was approved by the Institutional Review Board (IRB) of the Faculty of Medicine of McGill University, Montreal, Quebec, Canada, number A12-M117-11A, and patients signed consent forms in accordance with the IRB approval.

DICER1 screening

Fluidigm access array. We screened the full *DICER1* coding region and exon–intron boundaries in tumour gDNA from 67 (of 73) sarcomas (Supplementary Tables S2a and S2b) using a custom Fluidigm Access Array, which targets all exons and exon–intron boundaries of *DICER1*, followed by next-generation sequencing on an Illumina (San Diego, CA, USA) MiSeq, as previously described (de Kock *et al*, 2014a). All identified mutations were validated by Sanger sequencing and matched-normal gDNA, if available, was used to determine whether mutations were germline or somatic in origin.

Sanger sequencing. For the six remaining sarcomas (all FFPE-derived) (Supplementary Tables S2a and S2b), we focused our investigation on the RNase domains of *DICER1* to identify known hotspot mutations (Foulkes *et al*, 2014). The regions encoding the RNase III domains were PCR amplified and Sanger sequenced (de Kock *et al*, 2014b). Other regions of *DICER1* were not sequenced in these six samples.

MLPA assay. We screened for deletions or duplications of *DICER1* in the germline of 53 patients from whom good quality non-tumour DNA was available (cases 1–52 and 56) using an in-house multiplex ligation-dependent probe amplification (MLPA) assay, as described previously (Sabbaghian *et al*, 2014).

Details of bioinformatics methods, cloning experiments, mosaicism experiments, TruSight Tumour 15 panel sequencing of case 1 (including *TP53* gene, Illumina), and *DICER1* copy number variation (CNV) experiments are provided in the supplement (Materials and Methods section).

RESULTS

We identified multiple *DICER1* variants in an ultimately fatal case of abdominal ERMS that arose in a 23-year-old female following a short history of abdominal pain (case 1) (Figure 1 and Supplementary Tables S2a and S3). Two of these variants are likely to be pathogenic (discussed below). The ERMS was detected on ultrasound as a mixed solid and cystic pelvic mass in the broad ligament, measuring ~20 cm in its longest diameter with a 10–11 cm solid component (Figure 1). The ERMS, obtained following chemo- and radiotherapy (see Figure 1), harboured a *DICER1* RNase IIIb hotspot mutation in exon 25 (c.5439G>T; p.E1813D), which co-occurred with a predicted-truncating *DICER1* mutation in exon 11 (c.1785_1786insA; p.T596Nfs*3), both of which were not detected by regular sequencing techniques in the patient's germline. The patient carried an additional germline insertion (c.2040 + 53_2040 + 54insT) in intron 12 of *DICER1* (Figure 1C). Experiments to investigate a potential mosaic origin of the exon 25 and exon 11 mutations suggest that neither are likely to be mosaic in nature (Supplementary Table S4). Given the young age of sarcoma onset, we also screened the patient's germline and tumour samples for *TP53* mutations and did not identify any pathogenic *TP53* alterations (Supplementary Table S5). Further characterisation of the *DICER1* mutations revealed that the exon 11 mutation was *in trans* with both the intron 12 and exon 25 mutations. The latter two were therefore present *in cis* (Figure 2 and Supplementary Figure S1). Cloning of a cDNA fragment encompassing all three mutations revealed that the transcript bearing the

Table 1. Literature review—sarcomas with somatic <i>DICER1</i> mutations											
Sarcoma type	Site	Sex	Age of Sarc. Dx	Case	Somatic <i>DICER1</i> mutation(s)	Germline <i>DICER1</i> mutation	Mutations in cis or in trans?	Clinically suspicious at time of sarcoma Dx? ^a	Evidence of <i>DICER1</i> syndrome (age of Dx)	Reference	
ERMS	Ovary	F	6y	1	c.5425G>A; p.G1809R	c.1196_1197dupAG; p.W400Sfs*59	Not known	No ^b	CN (12y); MNG (13y)	de Kock et al, 2015	
		F	13y	2	c.5113G>A; p.E1705K	c.3907_3908delCT; p.L1303Vfs*4	Not known	Yes	MNG (11y); LC (13y)	Foulkes et al, 2011 and de Kock et al, 2016	
	Uterine cervix	F	14y	3	c.5438A>G; p.E1813G	c.3611_3616delACTACAAinsT	Not known	Yes	MNG (14y)	Foulkes et al, 2011 and de Kock et al, 2016	
		F	53y	4	c.5439G>T; p.D1813D	c.2457C>G; p.R1813_Y819del	Not known	Yes	MNG (17y)	Rio Frio et al, 2011 and de Kock et al, 2016	
		F	—	5	c.5428G>T; p.D1810Y	None identified	NA	No	—	Heravi-Moussavi et al, 2012	
		F	13y	6	c.5437G>A; p.E1813K	c.3535_3538delTCTT; p.S1179Tfs*12	Not known	No	LC, likely PPB Type I ^r	Tomiak et al, 2014	
	Uterus	F	Adult	7	c.5125G>A; p.D1709N ^e	Not done	NA	—	—	Conlon et al, 2015	
		F	44y	8	c.2062C>T; p.R688* & c.5438A>G; p.E1813G	None identified	Not known	No	None	de Kock et al, 2016	
		F	12y	9	c.5365-1G>T	None identified	NA	No	—	Doros et al, 2012	
	Abdomen	—	—	—	10	c.4259_4261delGAG; p.1418_1420delE	Not done	NA	No	—	Doros et al, 2012
	Brain stem	F	21y	11	c.5125G>A (& LOH)	c.4050+1G>A	Not known	Yes	cERMS ^d	de Kock et al, 2014a	
	Lower genital tract ^g	F	14y	12	c.5428G>C; p.D1810H	c.5387C>T; p.Q1783*	In trans	No ^b	MNG (20y)	Fernández-Martínez et al, 2017	
Anaplastic sarcoma	Kidney	F	21y	1	c.2233C>T; p.R745* & c.5437G>A; p.E1813K	None identified	Not known	No	—	Doros et al, 2014	
		F	1.75y	2	c.5425G>A; p.G1809R	None identified	NA	No	—	Doros et al, 2014	
		F	9y	3	c.5425G>A; p.G1809R	c.2062C>T; p.R688*	In trans	Yes	PPB Type I (8mo)	Wu et al, 2016a	
		—	12y	4	c.5125G>A; p.D1709N & c.5138A>T; p.D1713V	Negative	Not known	No	—	Wu et al, 2014 meeting	
		F	7mo	5	c.5438A>G; p.E1813G	c.2450delC; p.P817Lfs*15	In trans ^f	Yes	ASK in CN (7mo)	Wu et al, 2016b	
Liposarcoma	Site not stated	—	—	1	p.E1797D ^g	Not done	NA	No	—	Kim et al, 2013	
		—	—	2	p.E1797D ^g	Not done	NA	No	—	Kim et al, 2013	
Carcinosarcoma	Uterus	F	—	1	c.5425G>A; p.G1809R	c.2516C>T; p.S839F	In trans	No	—	Chen et al, 2015	
		F	Adult	2	c.5437G>C; p.E1813Q ^h	Not done	NA	—	—	Conlon et al, 2015	
	Ovary	F	—	3	c.5438A>G; p.E1813G	Suspected inactivation	In trans	No	—	Chen et al, 2015; Heravi-Moussavi et al, 2012	
Undifferentiated sarc.	Ovary	F	10y	1	c.5125G>A; p.D1709N	c.509b-12G>A	Not known	No ^b	SLCT (14y)	Schultz et al, 2016	
STS (unknown subtype)	Site not stated	F	30-39y	1	p.G1809R	c.3665dupT; p.L1222Tfs*13	Not known	—	—	Schrader et al, 2016	
Abbreviations: ASK = anaplastic sarcoma of kidney; CN = cystic nephroma; ERMS = embryonal rhabdomyosarcoma; F = female; LC = lung cysts; MNG = multinodular goitre; mo = months; NA = not applicable; PPB = pleuropulmonary blastoma; Sarc. = sarcoma; SLCT = Sertoli–Leydig cell tumour; STS = soft tissue sarcoma; y = years.											
^a Clinically suspicious for <i>DICER1</i> syndrome.											
^b <i>DICER1</i> syndrome was not clinically suspected at time of sarcoma diagnosis, but later development of <i>DICER1</i> -associated lesion with or without germline mutation identification led to identification of the syndrome in these patients.											
^c Mutation identified in a metastasis from a primary cervical RMS.											
^d cERMS from this patient not included in the table as no somatic testing was performed.											
^e The site of the ERMS was not reported in the publication; personal communication with the authors revealed the site to be in the lower genital tract.											
^f Not definitive.											
^g Mutation found in tumour, but not confirmed to be somatic.											
^h Mutation identified within a rhabdomyosarcomatous component of a uterine carcinosarcoma.											
—No data.											
The asterisks shown at the end of certain mutations is HGVS nomenclature indicating a termination codon.											

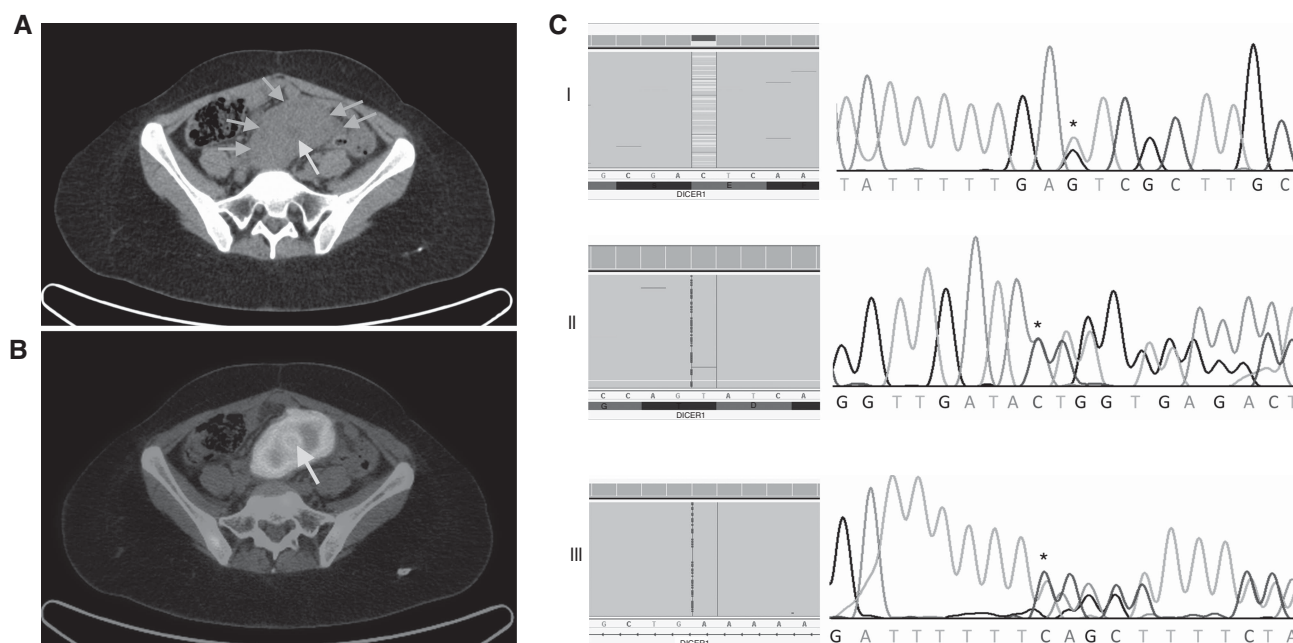

Figure 1. Diagnostic images and mutations for case 1. **(A)** Axial computed tomography (CT) of pelvis demonstrating a solid pre-sacral soft tissue mass (arrows) with low attenuation signal suggesting central cystic/necrotic change (bottom right arrow). **(B)** Fused positron emission tomographic and CT image of pre-sacral mass demonstrating high metabolic activity as reflected by F-18 flourodeoxyglucose avidity. Central area of reduced activity coincides with area of central tumor necrosis (arrow). Following surgical resection of the tumour, the patient underwent chemotherapy (vincristine, doxorubicin, and cyclophosphamide) for 4 months and radiotherapy of the abdomen and pelvis (24 Gy). Recurrent pelvic disease was detected after an 18-month disease-free interval. Surgical resection was attempted, but complications were incurred. Three months later, recurrent disease was again noted on positron emission tomography imaging. Two cycles of irinotecan/temozolamide chemotherapy were administered. Fifty-two months after initial diagnosis, the patient succumbed to her disease. **(C)** The exon 25 c.5439G>T somatic mutation (Panel I), exon 11 c.1785_1786insA somatic mutation (Panel II) and intron 12 c.2040+53_2040+54insT germline mutation (Panel III) as seen in Fluidigm-derived data (left) and chromatogram (right). The mutations are indicated by an asterisk and the wild-type sequence is provided below each chromatogram. A full color version of this figure is available at the *British Journal of Cancer* journal online.

exon 11, c.1785_1786insA insertion was almost always degraded by nonsense-mediated decay as only 3 of 48 sequenced clones expressed the mutation. No cDNA clones were found to exhibit aberrant splicing as a consequence of the intron 12, c.2040+53_2040+54insT variant, indicating that this variant is most likely to be non-contributory (Supplementary Figure S1).

Because of *DICER1*'s involvement in the above-mentioned ERMS, we sequenced a further 72 sarcomas (60 sarcomas of various subtypes and 12 Ewing sarcomas; Supplementary Tables S2a and S2b) and an additional 9 *DICER1* variants were identified (Supplementary Table S3). Of the nine variants, six were established to be germline in origin, two were somatic, and for one variant, the germline vs somatic origin remains undetermined (no germline DNA sample available). One somatic variant, c.3208C>G (p.L1070V), identified in a pleomorphic sarcoma with giant cells (case 46), is predicted to be damaging by both PolyPhen2 and SIFT with a score of 1 and 0.01, respectively. However, no additional characteristic RNase IIIb hotspot mutation was found within this sarcoma and therefore its causal role remains speculative. An intronic *DICER1* variant, c.2257-7A>G, had previously been identified in the germline of patient 73. However, no RNase IIIb mutation was identified in the Ewing sarcoma. Based on mutation frequency data and *in silico* effect predictions, the remaining seven variants are unlikely to be involved in the pathogenesis of the sarcomas in question. Germline deletions in *DICER1* have also been found to predispose to the *DICER1* syndrome (Sabbaghian *et al*, 2014). We therefore screened for deletions or duplications in the germline of 53 patients from whom good quality non-tumour DNA was available (cases 1–52 and 56) and no such alterations were identified (Supplementary Figure S3). Copy number alterations of *DICER1* have been identified in

various cancers including breast cancer, ovarian cancer and melanoma (Zhang *et al*, 2006; Pugh *et al*, 2014). We screened for CNVs of *DICER1* in 59 sarcomas using a ddPCR experiment (chosen due to low DNA input requirement) and detected copy number changes involving the *DICER1* locus in 5 cases (8.5%), each of which was a unique subtype (Supplementary Table S6). However, the extent of the CNVs is not accurately definable using the ddPCR system.

DISCUSSION

DICER1 is an RNase III endoribonuclease responsible for processing hairpin precursor microRNAs (miRNAs) into mature miRNAs, which in turn, regulate the expression of messenger RNAs (Foulkes *et al*, 2014). Germline mutations in *DICER1* predispose to several early childhood or adolescent-onset phenotypes, including pleuropulmonary blastoma, Sertoli-Leydig cell tumour and paediatric cystic nephroma (Foulkes *et al*, 2014). Genetically, *DICER1* syndrome-associated tumours are most often characterised by a predisposing germline *DICER1* mutation that inactivates one allele, coupled with a highly distinctive second somatic missense mutation affecting one of the RNase IIIb metal ion-binding sites on the other allele (Foulkes *et al*, 2014). The biallelically mutated recurrent ERMS in our study (case 1) demonstrates that such mutations may contribute to the development of ERMS, even if both mutations are acquired somatically. Although most *DICER1*-related lesions manifest in early childhood (Foulkes *et al*, 2014), it is becoming increasingly evident that the acquisition of two somatic *DICER1* mutations can lead to a

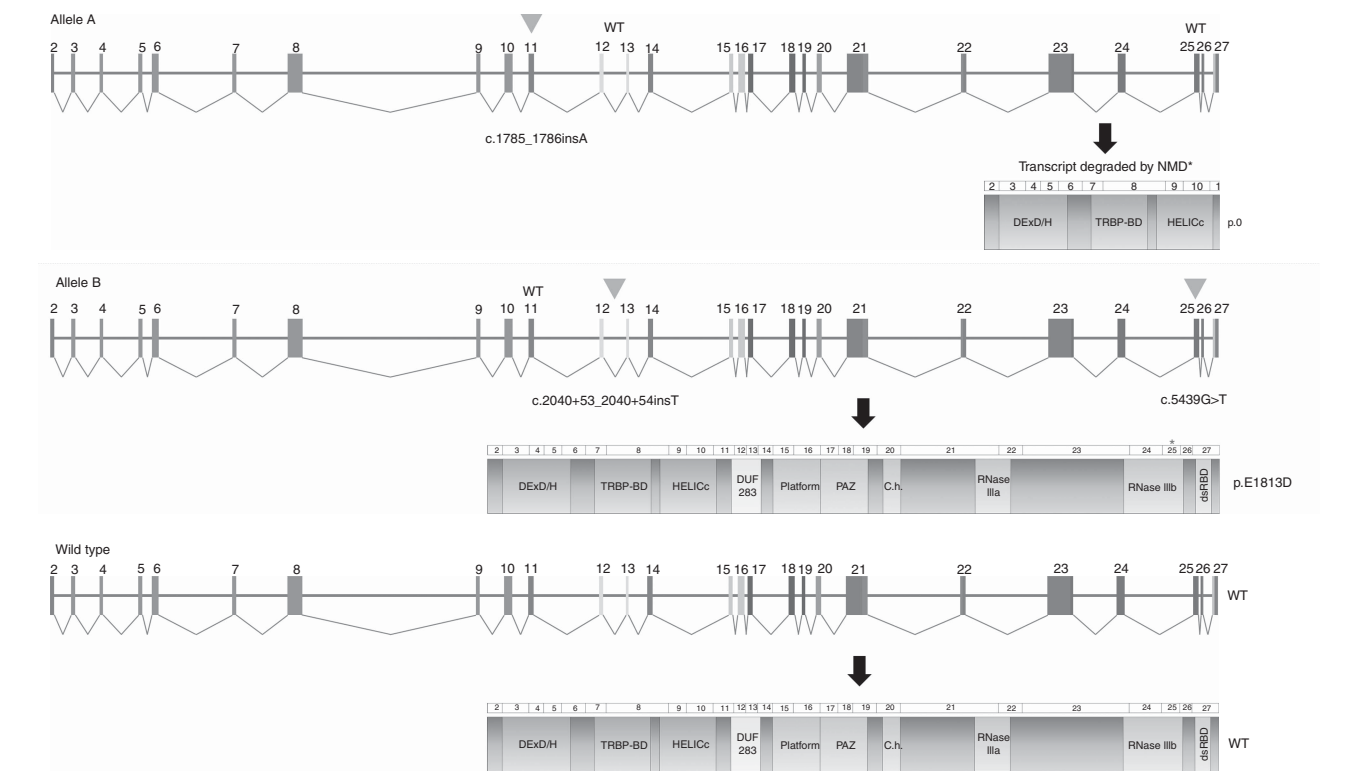

Figure 2. Graphic depiction of biallelic nature of *DICER1* mutations identified in the recurrent ERMS of case 1. The exon 11 c.1785_1786insA mutation is *in trans* (Allele A, top panel) with the intron 12 c.2040 + 53_2040 + 54insT and exon 25 c.5439G > T mutations (Allele B, middle panel). The mutations are indicated by a triangle. Only 3 of 48 clones were found to express the exon 11 mutation, suggesting that the mutated transcript is almost always degraded by nonsense mediated decay (NMD) and thus, no protein is likely to be produced from this allele (p.0). No clones were found to exhibit aberrant splicing as a consequence of the intronic c.2040 + 53_2040_54insT mutation. As such, the resulting protein is predicted to be normal, except for the single amino acid substitution at position p.E1813 (asterisk, Allele B, middle panel). The wild-type (WT) scenario is depicted in the bottom panel. A full color version of this figure is available at the *British Journal of Cancer* journal online.

later-onset of neoplasia (de Kock *et al*, 2016), as was observed in case 1.

Most ERMS that arise in the context of *DICER1* mutations involve the urogenital system and interestingly, the biallelically mutated ERMS from our study arose in the broad ligament, which is the peritoneal fold that attaches the uterus, fallopian tubes and ovaries to the pelvis. Although a limited number of other sarcoma subtypes have been found to carry both truncating and/or RNase IIIb hotspot somatic *DICER1* mutations (Table 1 and Supplementary Table S1c) (de Kock and Foulkes, 2016), ERMS appears to be the subtype that is most commonly *DICER1* mutated. Clinicians should be mindful of the association between ERMS and *DICER1* syndrome. Genetic testing should be performed particularly if ERMS are seen to arise in constellation with one or more known *DICER1* syndrome phenotypes, as the identification of germline *DICER1* mutations has important implications for the screening and counselling of patients and their families.

In summary, our study demonstrates that likely-pathogenic *DICER1* mutations underlie the genetic basis of only a small fraction of sarcomas, with ERMS the most likely sarcoma subtype to harbour such mutations. Conversely, the occurrence of a sarcoma at a site other than the genito-urinary system and of a type other than an ERMS (with the exception of anaplastic sarcoma of the kidney) is not suggestive of the *DICER1* syndrome.

providing pathology material, and Dr Leon van Kempen, Dr George Chong, and Karin Delorme of the Molecular Diagnostics Laboratory, Jewish General Hospital, for assistance with the TruSight Tumor 15 capture and sequencing of case 1. We also thank Nelly Sabbaghian for assistance with the MLPA assay, and Dr Tara Paton and Guillermo Casallo of The Centre for Applied Genomics, The Hospital for Sick Children, Toronto, Canada, for assistance with the ddPCR experiments. A portion of biospecimens and data used in this research were obtained from the Victorian Cancer Biobank, Victoria, Australia, with appropriate ethics approval. The Victorian Cancer Biobank is supported by the Victorian Government. This work was supported by Alex's Lemonade Stand Foundation and by C¹⁷, the latter with funding from Childhood Cancer Canada Foundation (to WDF), the Vanier Canada Graduate Scholarship (to LdK), and the Kate McGarrigle Fellowship in Sarcoma Research of the Cedars Cancer Centre (to BR).

CONFLICT OF INTEREST

The authors declare no conflict of interest.

REFERENCES

Ballinger ML, Goode DL, Ray-Coquard I, James PA, Mitchell G, Niedermayr E, Puri A, Schiffman JD, Dite GS, Cipponi A, Maki RG, Brohl AS, Myklebost O, Stratford EW, Lorenz S, Ahn SM, Ahn JH, Kim JE, Shanley S, Beshay V, Randall RL, Judson I, Seddon B, Campbell IG, Young MA, Sarin R, Blay JY, O'Donoghue SI, Thomas DM (2016) Monogenic and

ACKNOWLEDGEMENTS

We thank the patients for their participation in the study, Ms Leanne Taylor, Ms Brooke Backman, and Mr HJ Dubbink for

- polygenic determinants of sarcoma risk: an international genetic study. *Lancet Oncol* 17(9): 1261–1271.
- cBioPortal for Cancer Genomics. The Cancer Genome Atlas (TCGA) Research Network: Sarcoma. Available at: <http://www.cbioportal.org/index.do> (accessed 23 August 2016).
- Chen J, Wang Y, McMonechy MK, Anglesio MS, Yang W, Senz J, Maines-Bandiera S, Rosner J, Trigo-Gonzalez G, Grace Cheng SW, Kim J, Matzuk MM, Morin GB, Huntsman DG (2015) Recurrent DICER1 hotspot mutations in endometrial tumours and their impact on microRNA biogenesis. *J Pathol* 237(2): 215–225.
- Conlon N, Schultheis AM, Piscuoglio S, Silva A, Guerra E, Tornos C, Reuter VE, Soslow RA, Young RH, Oliva E, Weigelt B (2015) A survey of DICER1 hotspot mutations in ovarian and testicular sex cord-stromal tumors. *Mod Pathol* 28(12): 1603–1612.
- de Kock L, Boshari T, Martinelli F, Wojcik E, Niedziela M, Foulkes WD (2016) Adult-onset cervical embryonal rhabdomyosarcoma and DICER1 mutations. *J Low Genit Tract Dis* 20(1): e8–e10.
- de Kock L, Druker H, Weber E, Hamel N, Traubici J, Malkin D, Arseneau J, Stewart CJ, Bouron-Dal Soglio D, Priest JR, Foulkes WD (2015) Ovarian embryonal rhabdomyosarcoma is a rare manifestation of the DICER1 syndrome. *Hum Pathol* 46(6): 917–922.
- de Kock L, Foulkes WD (2016) Sarcoma and germ-line DICER1 mutations. *Lancet Oncol* 17(11): e470.
- de Kock L, Sabbaghian N, Plourde F, Srivastava A, Weber E, Bouron-Dal Soglio D, Hamel N, Choi JH, Park SH, Deal CL, Kelsey MM, Dishop MK, Esbenschade A, Kuttesch JF, Jacques TS, Perry A, Leichter H, Maeder P, Brundler MA, Warner J, Neal J, Zacharin M, Korbonits M, Cole T, Traunecker H, McLean TW, Rotondo F, Lepage P, Albrecht S, Horvath E, Kovacs K, Priest JR, Foulkes WD (2014a) Pituitary blastoma: a pathognomonic feature of germ-line DICER1 mutations. *Acta Neuropathol* 128(1): 111–122.
- de Kock L, Sabbaghian N, Soglio DB, Guillerman RP, Park BK, Chami R, Deal CL, Priest JR, Foulkes WD (2014b) Exploring the association between DICER1 mutations and differentiated thyroid carcinoma. *J Clin Endocrinol Metab* 99(6): E1072–E1077.
- Doros L, Yang J, Dehner L, Rossi CT, Skiver K, Jarzembowski JA, Messinger Y, Schultz KA, Williams G, Andre N, Hill DA (2012) DICER1 mutations in embryonal rhabdomyosarcomas from children with and without familial PPB-tumor predisposition syndrome. *Pediatr Blood Cancer* 59(3): 558–560.
- Doros LA, Rossi CT, Yang J, Field A, Williams GM, Messinger Y, Cajas MM, Perlman EJ, A Schultz K, Cathro HP, Legallo RD, LaFortune KA, Chikwava KR, Faria P, Geller JJ, Dome JS, Mullen EA, Gratijs EJ, Dehner LP, Hill DA (2014) DICER1 mutations in childhood cystic nephroma and its relationship to DICER1-renal sarcoma. *Mod Pathol* 27(9): 1267–1280.
- Fernandez-Martinez L, Villegas JA, Santamaria I, Pitiot AS, Alvarado MG, Fernandez S, Torres H, Paredes A, Blay P, Balbin M (2017) Identification of somatic and germ-line DICER1 mutations in pleuropulmonary blastoma, cystic nephroma and rhabdomyosarcoma tumors within a DICER1 syndrome pedigree. *BMC Cancer* 17(1): 146.
- Fletcher C, Hogendoorn P, Merterns F, Bridge J (2013) (eds). *World Health Organisation Classification of Tumours of Soft Tissue and Bone*. International Agency for Research on Cancer Press: Lyon, France.
- Foulkes WD, Bahubeshi A, Hamel N, Pasini B, Asioli S, Baynam G, Choong CS, Charles A, Frieder RP, Dishop MK, Graf N, Ekim M, Bouron-Dal Soglio D, Arseneau J, Young RH, Sabbaghian N, Srivastava A, Tischkowitz MD, Priest JR (2011) Extending the phenotypes associated with DICER1 mutations. *Hum Mutat* 32(12): 1381–1384.
- Foulkes WD, Priest JR, Duchaine TF (2014) DICER1: mutations, microRNAs and mechanisms. *Nat Rev Cancer* 14(10): 662–672.
- Heravi-Moussavi A, Anglesio MS, Cheng SW, Senz J, Yang W, Prentice L, Fejes AP, Chow C, Tone A, Kalloger SE, Hamel N, Roth A, Ha G, Wan AN, Maines-Bandiera S, Salamanca C, Pasini B, Clarke BA, Lee AF, Lee CH, Zhao C, Young RH, Aparicio SA, Sorensen PH, Woo MM, Boyd N, Jones SJ, Hirst M, Marra MA, Gilks B, Shah SP, Foulkes WD, Morin GB, Huntsman DG (2012) Recurrent DICER1 hotspot mutations in endometrial tumours and their impact on microRNA biogenesis. *New Engl J Med* 366(3): 234–42.
- Hill DA, Ivanovich J, Priest JR, Gurnett CA, Dehner LP, Desruisseau D, Jarzembowski JA, Wikenheiser-Brokamp KA, Suarez BK, Whelan AJ, Williams G, Bracamontes D, Messinger Y, Goodfellow PJ (2009) DICER1 mutations in familial pleuropulmonary blastoma. *Science* 325(5943): 965.
- Kim MS, Lee SH, Yoo NJ, Lee SH (2013) DICER1 exons 25 and 26 mutations are rare in common human tumours besides Sertoli-Leydig cell tumour. *Histopathology* 63(3): 436–438.
- Priest JR, Watterson J, Strong L, Huff V, Woods WG, Byrd RL, Friend SH, Newsham I, Amylon MD, Pappo A, Mahoney DH, Langston C, Heyn R, Kohut G, Freyer DR, Bostrom B, Richardson MS, Barredo J, Dehner LP (1996) Pleuropulmonary blastoma: a marker for familial disease. *J Pediatr* 128(2): 220–224.
- Pugh TJ, Yu W, Yang J, Field AL, Ambrogio L, Carter SL, Cibulskis K, Giannikopoulos P, Kiezun A, Kim J, McKenna A, Nickerson E, Getz G, Hoffer S, Messinger YH, Dehner LP, Roberts CWM, Rodriguez-Galindo C, Williams GM, Rossi CT, Meyerson M, Hill DA (2014) Exome sequencing of pleuropulmonary blastoma reveals frequent biallelic loss of TP53 and two hits in DICER1 resulting in retention of 5p-derived miRNA hairpin loop sequences. *Oncogene* 33(45): 5295–5302.
- Rio Frio T, Bahubeshi A, Kanellopoulou C, Hamel N, Niedziela M, Sabbaghian N, Pouchet C, Gilbert L, O'Brien PK, Serfas K, Broderick P, Houlston RS, Lesueur F, Bonora E, Muljo S, Schimke RN, Bouron-Dal Soglio D, Arseneau J, Schultz KA, Priest JR, Nguyen VH, Harach HR, Livingston DM, Foulkes WD, Tischkowitz M (2011) DICER1 mutations in familial multinodular goiter with and without ovarian Sertoli-Leydig cell tumors. *JAMA* 305(1): 68–77.
- Sabbaghian N, Srivastava A, Hamel N, Plourde F, Gajtko-Metera M, Niedziela M, Foulkes WD (2014) Germ-line deletion in DICER1 revealed by a novel MLPA assay using synthetic oligonucleotides. *Eur J Hum Genet* 22(4): 564–567.
- Schrader KA, Cheng DT, Joseph V, Prasad M, Walsh M, Zehir A, Ni A, Thomas T, Benayed R, Ashraf A, Lincoln A, Arcila M, Stadler Z, Solit D, Hyman DM, Zhang L, Klimstra D, Ladanyi M, Offit K, Berger M, Robson M (2016) Germline variants in targeted tumor sequencing using matched normal DNA. *JAMA Oncol* 2(1): 104–111.
- Schultz KA, Harris A, Messinger Y, Sencer S, Baldinger S, Dehner LP, Hill DA (2016) Ovarian tumors related to intronic mutations in DICER1: a report from the international ovarian and testicular stromal tumor registry. *Fam Cancer* 15(1): 105–110.
- Thomas DM, Ballinger ML (2016) Diagnosis and management of hereditary sarcoma. In: Pichert G, Jacobs C (eds) *Rare Hereditary Cancers: Diagnosis and Management*. Springer International Publishing: Cham, Switzerland, pp 169–189.
- Tomiak E, de Kock L, Grynspan D, Ramphal R, Foulkes WD (2014) DICER1 mutations in an adolescent with cervical embryonal rhabdomyosarcoma (cERMS). *Pediatr Blood Cancer* 61(3): 568–569.
- Wu M, Druker H, Thorner P, Traubici J, Grant R, Albrecht S, Weber E, Charles A, Priest JR, Fabian MR, Watanabe N, Vujanic G, Foulkes WD. (2014) DICER1 mutations occurring in childhood anaplastic sarcoma of kidney (Abstract/Program No. 3383S W). Presented at the 64th Annual Meeting of The American Society of Human Genetics, 19 October 2014, San Diego, CA, USA.
- Wu MK, Cotter MB, Pears J, McDermott MB, Fabian MR, Foulkes WD, O'Sullivan MJ (2016a) Tumor progression in DICER1-mutated cystic nephroma-witnessing the genesis of anaplastic sarcoma of the kidney. *Hum Pathol* 53: 114–120.
- Wu MK, Goudie C, Druker H, Thorner P, Traubici J, Grant R, Albrecht S, Weber E, Charles A, Priest JR, Fabian MR, Foulkes WD (2016b) Evolution of renal cysts to anaplastic sarcoma of kidney in a child with DICER1 syndrome. *Pediatr Blood Cancer* 63(7): 1272–1275.
- Zhang L, Huang J, Yang N, Greshock J, Megraw MS, Giannakakis A, Liang S, Naylor TL, Barchetti A, Ward MR, Yao G, Medina A, O'Brien-Jenkins A, Katsaros D, Hatzigeorgiou A, Gimotty PA, Weber BL, Coukos G (2006) microRNAs exhibit high frequency genomic alterations in human cancer. *Proc Natl Acad Sci USA* 103(24): 9136–9141.

This work is published under the standard license to publish agreement. After 12 months the work will become freely available and the license terms will switch to a Creative Commons Attribution-NonCommercial-Share Alike 4.0 Unported License.