

Minerva Access is the Institutional Repository of The University of Melbourne

Author/s:

Chang, JH;Lim Joon, D;Lee, ST;Hiew, CY;Esler, S;Gong, SJ;Wada, M;Clouston, D;O'Sullivan, R;Goh, YP;Tochon-Danguy, H;Chan, JG;Bolton, D;Scott, AM;Khoo, V;Davis, ID

Title:

Diffusion-weighted MRI, 11C-choline PET and 18F- fluorodeoxyglucose PET for predicting the Gleason score in prostate carcinoma

Date:

2014-03-01

Citation:

Chang, J. H., Lim Joon, D., Lee, S. T., Hiew, C. Y., Esler, S., Gong, S. J., Wada, M., Clouston, D., O'Sullivan, R., Goh, Y. P., Tochon-Danguy, H., Chan, J. G., Bolton, D., Scott, A. M., Khoo, V. & Davis, I. D. (2014). Diffusion-weighted MRI, 11C-choline PET and 18F-fluorodeoxyglucose PET for predicting the Gleason score in prostate carcinoma. *European Radiology*, 24 (3), pp.715-722. <https://doi.org/10.1007/s00330-013-3045-1>.

Persistent Link:

<https://hdl.handle.net/11343/219242>

**Diffusion-weighted MRI, <sup>11</sup>C-choline PET and <sup>18</sup>F-fluorodeoxyglucose PET for predicting the Gleason score in prostate carcinoma**

**Authors**

Joe H Chang<sup>1,5</sup>

Daryl Lim Joon<sup>1</sup>

Sze Ting Lee<sup>2,5,6</sup>

Chee-Yan Hiew<sup>3</sup>

Stephen Esler<sup>3</sup>

Sylvia J Gong<sup>2</sup>

Morikatsu Wada<sup>1</sup>

David Clouston<sup>7</sup>

Richard O'Sullivan<sup>8</sup>

Yin P Goh<sup>9</sup>

Henri Tochon-Danguy<sup>2</sup>

J Gordon Chan<sup>2</sup>

Damien Bolton<sup>4,5</sup>

Andrew M Scott<sup>2,5,6</sup>

Vincent Khoo<sup>1,5,11</sup>

Ian D Davis<sup>10</sup>

<sup>1</sup>Radiation Oncology Centre, <sup>2</sup>Centre for PET, <sup>3</sup>Department of Radiology,  
<sup>4</sup>Department of Urology, Austin Health; <sup>5</sup>University of Melbourne; <sup>6</sup>Ludwig Institute  
for Cancer Research; <sup>7</sup>Tissupath; <sup>8</sup>Healthcare Imaging, Epworth Hospital;  
<sup>9</sup>Diagnostic Imaging, Southern Health; <sup>10</sup>Monash University Eastern Health Clinical  
School, Victoria, Australia; <sup>11</sup>Department of Clinical Oncology, The Royal Marsden  
NHS Foundation Trust & Institute of Cancer Research, London, United Kingdom,

Affiliations:

Joe H Chang, Daryl Lim Joon, Sze Ting Lee, Chee-Yan Hiew, Stephen Esler, Sylvia J  
Gong, Morikatsu Wada, Yin P Goh, Henri Tochon-Danguy, J. Gordon Chan, Damien  
Bolton, Andrew M Scott, Vincent Khoo

Austin Health

Heidelberg, VIC, Australia

David Clouston

Tissupath

Mt Waverley, VIC, Australia

Richard O'Sullivan

Healthcare Imaging, Epworth Hospital

Richmond, VIC, Australia

Ian D Davis

Monash University Eastern Health Clinical School

Box Hill, VIC, Australia

Email: [ian.davis@monash.edu](mailto:ian.davis@monash.edu)

### **Corresponding author**

Professor Ian D Davis

Monash University Eastern Health Clinical School

Level 2, 5 Arnold Street

Box Hill, VIC, 3128

Australia

Ph: +61 3 9094 9546

Email: [ian.davis@monash.edu](mailto:ian.davis@monash.edu)

### **First author**

Dr Joe H Chang

Radiation Oncology Centre, Austin Health, 300 Waterdale Road, Heidelberg, VIC

3084, Australia

Phone number: +61 3 9496 2800

Email: [joe.chang@austin.org.au](mailto:joe.chang@austin.org.au)

# Diffusion-weighted MRI, <sup>11</sup>C-choline PET and <sup>18</sup>F-fluorodeoxyglucose PET for predicting the Gleason score in prostate carcinoma

## Abstract

**Objectives:** To evaluate the accuracy of transrectal ultrasound-guided (TRUS) biopsy, diffusion-weighted (DW) magnetic resonance imaging (MRI), <sup>11</sup>C-choline (CHOL) positron emission tomography (PET), and <sup>18</sup>F-fluorodeoxyglucose (FDG) PET in predicting the prostatectomy Gleason risk (GR).

**Methods:** The study included 21 patients who underwent TRUS biopsy and multi-technique imaging before radical prostatectomy. Values from five different tests (TRUS biopsy, DW MRI, CHOL PET, FDG PET, and combined DW MRI/CHOL PET) were correlated with the prostatectomy GR using Spearman's  $\rho$ . Tests that were found to have significant correlations were used to classify patients into GR groups.

**Results:** The following tests had significant correlations with prostatectomy GR: TRUS biopsy ( $\rho = 0.617$ ,  $P = 0.003$ ), DW MRI ( $\rho = -0.601$ ,  $P = 0.004$ ), and combined DW MRI/CHOL PET ( $\rho = -0.623$ ,  $P = 0.003$ ). CHOL PET alone and FDG PET only had weak correlations. The correct GR classification rates were 67 % with TRUS biopsy, 67 % with DW MRI, and 76 % with combined DW MRI/CHOL PET.

**Conclusions:** DW MRI and combined DW MRI/CHOL PET have significant correlations and high rates of correct classification of the prostatectomy GR, the strength and accuracy of which are comparable with TRUS biopsy.

**Keywords:**

Diffusion magnetic resonance imaging

Positron-emission tomography

Prostate cancer

Gleason grading

***Key points:***

- *Accurate determination of the Gleason score is essential for prostate cancer management.*
- *DW MRI ± CHOL PET correlated significantly with prostatectomy Gleason score.*
- *These correlations are similar to that between TRUS biopsy and prostatectomy.*

**Introduction**

The Gleason score is the most commonly used pathological grading system in prostate carcinoma. It has been more than 40 years since its inception [1], yet it remains one of the most powerful prognostic factors in prostate carcinoma [2, 3]. It is

central to stratifying patients into risk groups and in determining the management in patients with prostate carcinoma [4, 5].

Transrectal ultrasound-guided (TRUS) biopsies are commonly used to determine the Gleason score prior to definitive management [6]. TRUS biopsies were shown to be acceptably accurate [7] in predicting the Gleason score on prostatectomy specimens and therefore have become part of the routine work-up of men with suspected prostate cancer [4, 5].

There are several shortcomings to TRUS biopsy, however. Firstly, while it is acceptably accurate, it should be recognised that there may still be discrepancies in 25–30 % of cases [7]. Secondly, while TRUS biopsy is generally accepted to have a good safety profile, it is still an invasive procedure, with significant complications reported in up to 6 % of patients [8, 9]. Thirdly, up to 15–31 % of patients may need repeated biopsies simply because the initial TRUS biopsy missed the regions that contained carcinoma [10]. Patients undergoing active surveillance also need repeated biopsies [4].

Novel imaging techniques have been proposed for either augmenting or supplanting TRUS biopsies for prognostication in patients with prostate carcinoma. These imaging techniques include diffusion-weighted (DW) MRI [11–13], magnetic resonance spectroscopy (MRS) [14], dynamic contrast enhanced (DCE) MRI [15], <sup>11</sup>C-choline (CHOL) PET [16, 17], and <sup>18</sup>F-fluorodeoxyglucose (FDG) PET [18]. This study investigates three of these novel imaging techniques: DW MRI, CHOL PET, and FDG PET. The biological mechanisms of how these imaging techniques

differentiate between aggressive pathological conditions and less aggressive ones have been extensively investigated.

DW MRI obtains images that are dependent upon the random movement of water molecules (Brownian motion) in the imaged tissues [19]. This reflects the diffusion of water in the interstitial space, providing information on the biophysical properties of the tissue, including tissue architecture and cell density. The diffusion properties of the tissue examined can be quantified by calculating the apparent diffusion coefficient (ADC), which has been found to correlate significantly with cell density [19, 20]. The ADC declines as the glandular architecture is replaced more and more by tightly packed cancer cells, which is the case with higher Gleason score cancers.

CHOL PET obtains images that are dependent upon the accumulation of CHOL in cells [21]. CHOL is a radiotracer based on choline, an essential component of the cell membrane. Choline is taken up into cells by the choline transport system and then phosphorylated by choline kinase to phosphorylcholine. Prostate cancer cells have a high uptake of choline into cells, possibly owing to a higher proliferation rate. CHOL PET standardised uptake values (SUV) have been found to correlate significantly with several immunohistochemical markers of malignancy and aggressiveness, including choline kinase  $\alpha$  expression [22] and MIB-1/Ki-67 labelling index [16].

FDG PET allows the assessment of the metabolic state of malignant lesions by imaging the accumulation of FDG into tumour cells [23]. FDG is a glucose derivative where the hydroxyl function in position 2 is replaced by a radioactive fluorine isotope. FDG is taken up by glucose transporters into the cell and phosphorylated via

hexokinase. Because of the missing hydroxyl function, further metabolism is not possible, and because of the negative charge, the phosphorylated FDG cannot cross the cell membrane, leading to trapping in the cell. FDG PET SUV has been found to be correlated with glucose transporter expression, which is correlated with the Gleason score [18].

The fact that imaging is non-invasive provides it with important advantages over TRUS biopsy. While many prior studies have shown novel imaging techniques to have good correlations with the Gleason score, few have shown that imaging is as good as the current standard of TRUS biopsy. Our study aims to investigate the accuracy of DW MRI, CHOL PET, and FDG PET, and compares them to the current standard of TRUS biopsy.

## **Materials and methods**

### **Study design and patient population**

This is an analysis of data from a prospective single-institution study of 30 patients recruited between September 2008 and March 2011 with histopathologically proven adenocarcinoma of the prostate with intermediate to very high-risk disease [4]. All patients provided written informed consent, and the study was approved by the institutional ethics committee. All patients underwent standard diagnostic and staging investigations before recruitment, including serum prostate specific antigen (PSA), TRUS biopsy, whole-body skeletal scintigraphy, and CT. None of the patients had

any treatment for prostate cancer before recruitment into this study. Eligibility criteria included expected survival longer than 3 months, Karnofsky performance status  $\geq 70$ , no known nodal or distant metastases, and no contraindications to PET or MRI. All patients underwent pelvic MRI, pelvic CHOL PET/CT, and whole-body FDG PET/CT at least 2 weeks after the TRUS biopsy. DW MRI was not mandated in the original trial protocol, but was also performed with the standard MRI sequences in 24 patients. The patients then underwent radical prostatectomy within 4 weeks of MRI and PET. Patients who did not have DW MRI or who had significant imaging artefact that compromised their interpretation were excluded from the final analysis.

The pathologist's interpretation of the prostatectomy specimen was used as the reference standard. Five index tests were evaluated: TRUS biopsy, DW MRI, CHOL PET, FDG PET, and combined DW MRI/CHOL PET.

### **Imaging acquisition protocols**

Synthesis of CHOL and FDG was performed on-site, using an in-house cyclotron (Ion Beam Applications SA, Belgium) and radiochemistry laboratories [24]. CHOL and FDG PET/CT imaging protocols have previously been described [21, 25]. CHOL and FDG PET images had fields of view (FOV) of 576 mm  $\times$  576 mm and voxel sizes of 4 mm  $\times$  4 mm  $\times$  4 mm.

Magnetic resonance imaging was performed on a 3-Tesla Magnetom Verio system (Siemens, Erlangen, Germany) with an external 32-channel body-array coil.

Sequences that were analysed in this study include multiplanar 2D T2W turbo spin-

echo (TSE), 3D T2W sampling perfection with application-optimised contrasts using different flip angle evolutions (SPACE), and DW sequences. The following parameters were used in the TSE sequences: repetition time (TR) 4,200 ms, echo time (TE) 89 ms, FOV 170 mm × 170 mm, and voxel size 1.9 mm × 1.9 mm × 4.4 mm. The following parameters were used in the SPACE sequence: TR 1,700 ms, TE 102 ms, FOV 200 mm × 200 mm, and voxel size 1.3 mm × 1.3 mm × 1 mm. The following parameters were used in the DW MRI sequence: TR 4,500 ms, TE 97 ms, FOV 233 mm × 233 mm, voxel size 1.2 mm × 1.2 mm × 4.4 mm, and  $b$  values: 0, 100, and 800 s/mm<sup>2</sup>. ADCs were calculated for all slices according to the following equation:

$$ADC = \frac{\ln(S_2/S_1)}{(b_1 - b_0)}$$

where  $S_1$  is the signal intensity of a voxel after application of a diffusion gradient and  $S_0$  is the echo magnitude without diffusion gradients applied ( $b = 0$  s/mm<sup>2</sup>). Diffusion sensitivity is determined by the difference between  $b_1$  and  $b_0$ .

### **Pathological specimen preparation and interpretation**

The prostate was step-sectioned into 4-mm transverse slices, perpendicular to its posterior surface, as previously described. An experienced genitourinary pathologist (DC, 19 years' experience) reviewed the specimen and assigned a Gleason score as per the International Society of Urological Pathology (ISUP) consensus criteria [2]. This prostatectomy-defined Gleason score was used as the reference standard. The

pathologist outlined each tumour focus on the histological sections and then imaged them directly on a flat-bed device.

The TRUS biopsy reports were reviewed. Where tertiary patterns were reported, the overall Gleason score was taken as the sum of the primary pattern and the highest grade pattern as per the ISUP consensus criteria [2].

### **Image co-registration**

All images were co-registered and analysed using Mim Maestro (MIM Software Inc., Cleveland, OH, USA). The SPACE MRI sequence was used as the primary data set. The prostatectomy specimen digital images were divided up, stacked, and reorientated to match the MRI slices (Fig. 1). The DW MRI, CHOL PET, and FDG PET acquisitions were manually co-registered with the MRI using rigid body transformation as secondary data sets (Fig. 1).

### **Extraction of quantitative information from the scans**

One representative region of interest was defined for each imaging technique for each patient from whom voxel intensity data were extracted.

The DW MRI region of interest was defined as the visible peripheral zone tumour, from which the mean ADC ( $\text{mm}^2/\text{s}$ ) was taken. This contour was defined by two experienced genitourinary radiologists (CYH and SE, 15 and 12 years' experience,

respectively) who independently reviewed the MRIs. The radiologists were aware that all patients had biopsy-proven prostate cancer, but were blinded to all other clinical information. They reviewed all of the MRI sequences and then, using only DW MRI, contoured the regions inside the peripheral zones that they thought were likely to be involved by tumour. The two radiologists' contours were combined by Boolean addition to form a single set of contours and then compared with the pathological specimens (Fig. 1). Contours that did not overlap with tumour on the prostatectomy specimens were removed. Where no discrete lesion was visible on the DW MRI, the region of interest was defined as the prostate peripheral zone.

The CHOL PET and FDG PET regions of interest were defined as the peripheral zone, from which the maximum SUV ( $SUV_{max}$ ) was taken for each acquisition. A radiation oncologist contoured the prostate peripheral zone onto the primary data set for each patient and then had these contours reviewed by two genitourinary radiologists.

An “uninvolved peripheral zone” contour was created by Boolean subtraction of the DW MRI region of interest contour with 0.5-mm expansion from the peripheral zone contour described above. The mean ADC value was taken from this contour.

### **Statistical analyses**

Gleason scores were categorised into three groups: Gleason risk (GR) 1 corresponding to Gleason score 6, GR 2 corresponding to Gleason score 7, and GR 3 corresponding to Gleason scores 8–10. The prostatectomy specimen GR was taken as the reference standard against which the other tests were compared.

Five index tests were evaluated to determine their ability to predict the prostatectomy specimen GR: (1) TRUS biopsy GR, (2) mean ADC score from DW MRI, (3)  $SUV_{max}$  from CHOL PET, (4)  $SUV_{max}$  from FDG PET, and (5) combined DW MRI and CHOL PET (calculated by dividing the mean ADC score [from DW MRI] by the  $SUV_{max}$  [from CHOL PET]).

Spearman's  $\rho$  was used to determine the correlations between the predictive tests described above and the prostatectomy specimen GR. The strengths of these correlations were labelled using conventional statistical criteria: 0–0.19 was regarded as very weak, 0.2–0.39 as weak, 0.40–0.59 as moderate, 0.6–0.79 as strong, and 0.8–1 as very strong correlation [26]. Predictive tests that were found to have significant correlations were separated into GR groups based on arbitrarily defined cut-off values. The accuracy of the predictive tests for classifying the patients into the correct GR groups was evaluated. The accuracy of classification was compared between the different tests using two-tailed McNemar's tests. Scatter plots were used to illustrate the relationships between the predictive tests and the prostatectomy GR.

The mean DW MRI ADC values of the regions of interest were compared with the uninvolved peripheral zone using a paired, two-tailed  $t$  test. Statistical tests were performed using SPSS Statistics 17.0 (IBM, Armonk, NY, USA).

## **Results**

Twenty one patients were included in the final analyses owing to 6 patients not having DW MRIs and 3 patients having significant susceptibility artefacts (caused by prosthetic hips) on the DW MRIs. Two patients did not have identifiable lesions on the DW MRIs; therefore their entire peripheral zones were used as the regions of interest. The index lesions were in the peripheral zones in all 21 patients on the prostatectomy specimens. The patient characteristics are listed in Table 1.

There was a significant, strongly positive correlation between TRUS biopsy GR and prostatectomy GR ( $\rho = 0.617$ ,  $P = 0.003$ ; Table 2). There was a significant, strongly negative correlation between the DW MRI mean ADC and prostatectomy GR ( $\rho = -0.601$ ,  $P = 0.004$ ). There was a non-significant, weak positive correlation between CHOL PET SUV<sub>max</sub> and prostatectomy GR ( $\rho = 0.348$ ,  $P = 0.122$ ). There was a non-significant, weak positive correlation between FDG PET SUV<sub>max</sub> and prostatectomy GR ( $\rho = 0.204$ ,  $P = 0.375$ ). The combination of DW MRI and CHOL PET had a significant strongly negative correlation with prostatectomy GR ( $\rho = -0.623$ ,  $P = 0.003$ ).

The cut-off values for classifying GR groups for each type of predictive test are shown in Table 3. Using these values, TRUS biopsy correctly classified 14 out of 21 patients (67 %), DW MRI correctly classified 14 out of 21 patients (67 %), and the combination of DW MRI and CHOL PET correctly classified 16 out of 21 patients (76 %). The differences between the three different combinations of these classification rates were not statistically significant ( $P = 0.69$ ,  $0.73$ , and  $1.0$ ). Scatter plots showing the relationships between the predictive tests and the prostatectomy GR are shown in Fig. 2.

The mean DW MRI ADCs were significantly lower in the regions of interest ( $[1,049 \pm 315] \times 10^{-6} \text{ mm}^2/\text{s}$ ) than in the uninvolved peripheral zones ( $[1,498 \pm 213] \times 10^{-6} \text{ mm}^2/\text{s}$ ;  $P < 0.001$ ; Fig. 3).

## Discussion

The main findings in this study are that DW MRI and combined DW MRI/CHOL PET correlate significantly with the prostatectomy GR, and have high rates of correct classification of the prostatectomy GR.

Many previous studies have shown that DW MRI has a significant correlation with Gleason score. Bittencourt et al. performed a study of 24 patients, comparing DW MRI ADC values with prostatectomy Gleason score [11]. They found a significant negative correlation between the mean ADC of suspicious lesions and Gleason score (Pearson's  $r = -0.63$ ,  $P < 0.01$ ). Yamamura et al. performed a study of 50 patients, comparing DW MRI ADC with TRUS biopsy Gleason score [12]. There was a significant negative correlation between the ADC value and the Gleason score on TRUS biopsy (Spearman's  $\rho = -0.405$ ,  $P = 0.001$ ). Turkbey et al. performed a study of 48 patients, comparing DW MRI ADC with TRUS biopsy Gleason score and D'Amico clinical risk score [13]. They found a significant negative correlation between the mean ADC and the TRUS biopsy Gleason score (Spearman's  $\rho = -0.60$ ,  $P = 0.003$ ), and the D'Amico clinical risk score Spearman's  $\rho = -0.69$ ,  $P < 0.0001$ ).

Several studies have also investigated relationships between CHOL PET SUV and Gleason score. Piert et al. performed a study of 14 patients, comparing tumour to background CHOL PET SUV ratios with prostatectomy Gleason scores [16]. They found significantly higher tumour to background SUV ratios in high Gleason score lesions (Gleason  $\geq 4 + 3$ ) versus lower Gleason score lesions (Gleason  $\leq 3 + 4$ ). Park et al. compared DW MRI, CHOL PET, and the combination of the two techniques with prostatectomy Gleason scores in a study of 17 patients [17]. They found significant differences between Gleason  $\geq 3 + 4$  cancers versus Gleason  $\leq 3 + 3$  cancers using DW MRI, CHOL PET, or the combination of the two techniques.

This study adds to the literature in several important ways. The prostatectomy specimen was used to define the GR in this study, as opposed to just using the TRUS biopsy as was used in some of the previous studies. This is important because the TRUS biopsy is an imperfect test, with discrepancies with the prostatectomy GR in 25–30 % of patients [7]. The accuracy of TRUS biopsy was also evaluated in this study, which provides an important comparison with routine clinical practice. Most clinicians accept the accuracy of TRUS biopsy and in fact rely on it to make initial treatment decisions. Our study confirms the results from larger studies [7] of the accuracy of TRUS biopsy and importantly shows that imaging can produce results that are at least comparable to the TRUS biopsy.

Furthermore, this study shows that multi-technique imaging with both DW MRI and CHOL PET may possibly be better than either imaging technique alone for predicting the Gleason score (although this study was not powered to detect a statistically

significant difference). This is a subject that has not as yet been extensively explored [17]; therefore this study may provide an impetus for future research.

This study does have a number of limitations. First, all of the patients in this study had index lesions in the peripheral zone; therefore the analyses were limited to classifying peripheral zone lesions. Primary transition zone carcinomas have been shown to have different DW MRI characteristics from peripheral zone carcinomas [27]; however, this was not investigated in this study because none of the patients in this cohort had primary transition zone index lesions. Second, the cut-off points for classifying patients into GR groups were chosen to maximise agreement, and therefore have an element of bias. These cut-off points need to be validated in a prospective study before conclusions can be drawn about their true accuracy. Third, most of the patients had GR 2 (Gleason score 7) disease on their prostatectomy specimens. The uneven distribution of patients makes it difficult to achieve statistical significance in a small study like this. Fourth, all of the patients in this study had acinar adenocarcinomas. Non-acinar carcinomas account for 5–10 % of carcinomas that originate in the prostate, and identifying these histologies may have important implications for the prognosis and management of these patients [28]. It is unclear whether or not these histologies can be identified using imaging. Fifthly, the *b* values and other MRI parameters used in this study would likely make the ADC values reported in this study non-generalisable to other centres using different MRI parameters. Similarly, the PET imaging parameters may also make the SUV values reported here non-generalisable to other centres. Lastly, both CHOL and FDG PET may be limited by poor spatial resolution and the partial volume effect [29]. This means that smaller, high-grade lesions may be falsely classified as lower grade owing

to the intrinsic limitations of PET. This factor needs to be taken into account when interpreting these results.

The main implication of this study is that certain types of imaging may be able to augment TRUS biopsy in the prognostication of prostate carcinoma. DW MRI may be useful for this purpose, and the combination of DW MRI and CHOL PET may possibly be better. This would be useful in many situations. In patients with low-risk prostate cancer on active surveillance, imaging may provide a non-invasive means of detecting Gleason score progression, and thus may reduce or obviate the need for repeated biopsies. Patients who are selected for radical radiotherapy may be more appropriately selected for different durations of androgen deprivation therapy on the basis of more accurate determinations of their risk groups. If a future study shows that imaging can reliably distinguish between cancerous and benign prostate glands, imaging may be able to replace TRUS biopsies in many situations.

In conclusion, DW MRI and combined DW MRI/CHOL PET have significant correlations with the prostatectomy GR and high rates of correct classification of the prostatectomy GR. These correlations and classification rates are comparable to those of TRUS biopsy.

## **Acknowledgements**

This study was supported by grant 487916 through Cancer Australia, Prostate Cancer Foundation Australia, Australian Government Department of Health and Aging. IDD was an Australian National Health and Medical Research Council Practitioner Fellow

(487907). The authors gratefully acknowledge the contributions of Graham Hepworth from the Statistical Consulting Centre, University of Melbourne and the staff of the Radiation Oncology Centre, PET Centre and Department of Radiology, Austin Health.

## References

1. Gleason DF (1966) Classification of prostatic carcinomas. *Cancer Chemother Rep* 50:125–128
2. Epstein JI, Allsbrook WC Jr, Amin MB, Egevad LL (2005) The 2005 International Society of Urological Pathology (ISUP) Consensus Conference on Gleason Grading of Prostatic Carcinoma. *Am J Surg Pathol* 29:1228–1242
3. Partin AW, Kattan MW, Subong EN et al (1997) Combination of prostate-specific antigen, clinical stage, and Gleason score to predict pathological stage of localized prostate cancer. A multi-institutional update. *JAMA* 277:1445–1451
4. Mohler J, Bahnson RR, Boston B et al (2010) NCCN clinical practice guidelines in oncology: prostate cancer. *J Natl Compr Canc Netw* 8:162–200
5. Heidenreich A, Bolla M, Joniau S et al (2011) Guidelines on prostate cancer. European Association of Urology (EAU), the Netherlands. [http://www.uroweb.org/gls/pdf/08\\_Prostate\\_Cancer.pdf](http://www.uroweb.org/gls/pdf/08_Prostate_Cancer.pdf). Accessed 1 Jul 2013
6. Watanabe H, Igari D, Tanahashi Y, Harada K, Saitoh M (1975) Transrectal ultrasonotomography of the prostate. *J Urol* 114:734–739
7. Fine SW, Epstein JI (2008) A contemporary study correlating prostate needle biopsy and radical prostatectomy Gleason score. *J Urol* 179:1335–1338; discussion 1338–1339
8. Loeb S, van den Heuvel S, Zhu X, Bangma CH, Schroder FH, Roobol MJ (2012) Infectious complications and hospital admissions after prostate biopsy in a European randomized trial. *Eur Urol* 61:1110–1114
9. Chiang IN, Chang SJ, Pu YS, Huang KH, Yu HJ, Huang CY (2007) Major complications and associated risk factors of transrectal ultrasound guided prostate needle biopsy: a retrospective study of 1875 cases in taiwan. *J Formos Med Assoc* 106:929–934
10. D'Amico AV, Tempany CM, Cormack R et al (2000) Transperineal magnetic resonance image guided prostate biopsy. *J Urol* 164:385–387
11. Bittencourt LK, Barentsz JO, de Miranda LC, Gasparetto EL (2012) Prostate MRI: diffusion-weighted imaging at 1.5T correlates better with prostatectomy Gleason Grades than TRUS-guided biopsies in peripheral zone tumours. *Eur Radiol* 22:468–475
12. Yamamura J, Salomon G, Buchert R et al (2011) Magnetic resonance imaging of prostate cancer: diffusion-weighted imaging in comparison with sextant biopsy. *J Comput Assist Tomogr* 35:223–228
13. Turkbey B, Shah VP, Pang Y et al (2011) Is apparent diffusion coefficient associated with clinical risk scores for prostate cancers that are visible on 3-T MR images? *Radiology* 258:488–495
14. Zakian KL, Sircar K, Hricak H et al (2005) Correlation of proton MR spectroscopic imaging with gleason score based on step-section pathologic analysis after radical prostatectomy. *Radiology* 234:804–814
15. Oto A, Yang C, Kayhan A et al (2011) Diffusion-weighted and dynamic contrast-enhanced MRI of prostate cancer: correlation of quantitative MR

- parameters with Gleason score and tumor angiogenesis. *AJR Am J Roentgenol* 197:1382–1390
16. Piert M, Park H, Khan A et al (2009) Detection of aggressive primary prostate cancer with <sup>11</sup>C-choline PET/CT using multimodality fusion techniques. *J Nucl Med* 50:1585–1593
  17. Park H, Wood D, Hussain H et al (2012) Introducing parametric fusion PET/MRI of primary prostate cancer. *J Nucl Med* 53:546–551
  18. Jadvar H (2009) FDG PET in prostate cancer. *PET Clin* 4:155–161
  19. Zelhof B, Pickles M, Liney G et al (2009) Correlation of diffusion-weighted magnetic resonance data with cellularity in prostate cancer. *BJU Int* 103:883–888
  20. Gibbs P, Liney GP, Pickles MD, Zelhof B, Rodrigues G, Turnbull LW (2009) Correlation of ADC and T2 measurements with cell density in prostate cancer at 3.0 Tesla. *Invest Radiol* 44:572–576
  21. Chang JH, Joon DL, Lee ST et al (2011) Histopathological correlation of (<sup>11</sup>C)-choline PET scans for target volume definition in radical prostate radiotherapy. *Radiother Oncol* 99:187–192
  22. Contractor K, Challapalli A, Barwick T et al (2011) Use of [<sup>11</sup>C]choline PET-CT as a noninvasive method for detecting pelvic lymph node status from prostate cancer and relationship with choline kinase expression. *Clin Cancer Res* 17:7673–7683
  23. Haubner R (2010) PET radiopharmaceuticals in radiation treatment planning - synthesis and biological characteristics. *Radiother Oncol* 96:280–287
  24. Smith CL, Mulligan RS, Poniger SS et al (2006) Radiolabelling of <sup>11</sup>C-choline, a PET radiotracer for prostate cancer. *Intern Med J* 36:A123
  25. Chang JH, Lim Joon D, Lee ST et al (2012) Intensity modulated radiation therapy dose painting for localized prostate cancer using (<sup>11</sup>C)-choline positron emission tomography scans. *Int J Radiat Oncol Biol Phys* 83:e691–696
  26. Evans JD (1996) *Straightforward statistics for the behavioral sciences*. Brooks/Cole, Pacific Grove
  27. Oto A, Kayhan A, Jiang Y et al (2010) Prostate cancer: differentiation of central gland cancer from benign prostatic hyperplasia by using diffusion-weighted and dynamic contrast-enhanced MR imaging. *Radiology* 257:715–723
  28. Humphrey PA (2012) Histological variants of prostatic carcinoma and their significance. *Histopathology* 60:59–74
  29. Soret M, Bacharach SL, Buvat I (2007) Partial-volume effect in PET tumor imaging. *J Nucl Med* 48:932–945

**Table 1** Patient characteristics

Characteristic	Mean (range)	
Age (years)	61 (45–73)	
PSA (ng/ml)	14.5 (4.0–26.8)	
Prostatectomy specimen tumour volume (cc)	6.0 (0.1–43.5)	
	Mean $\pm$ SD	
DW MRI mean ROI ADC (mm <sup>2</sup> /s)	[1,049 $\pm$ 315] $\times 10^{-6}$	
DW MRI mean uninvolved PZ ADC (mm <sup>2</sup> /s)	[1,498 $\pm$ 213] $\times 10^{-6}$	
CHOL PET PZ SUV <sub>max</sub>	3.29 $\pm$ 1.04	
FDG PET PZ SUV <sub>max</sub>	3.15 $\pm$ 0.921	
	<i>n</i> = 21	%
T stage		
pT2c	9	43
pT3a	8	38
pT3b	4	19
N stage		
pNx	10	48
pN0	10	48
pN1	1	5
M stage		
M0	21	100
M1	0	0

Prostatectomy Gleason score

6	3	14
3 + 4 = 7	6	29
4 + 3 = 7	7	33
8	1	5
9	4	19

TRUS biopsy Gleason score

6	3	14
3 + 4 = 7	5	24
4 + 3 = 7	5	24
8	4	19
9	4	19

---

DW MRI diffusion-weighted magnetic resonance imaging, *ROI* region of interest, *ADC* apparent diffusion coefficient, *PZ* peripheral zone, *CHOL* <sup>11</sup>C-choline, *FDG* <sup>18</sup>F-fluorodeoxyglucose, *PET* positron emission tomography, *SUV<sub>max</sub>* maximum standardised uptake value, *TRUS* transrectal ultrasound

**Table 2** Agreement between TRUS GR and prostatectomy GR

		TRUS GR			Total
		1	2	3	
GR	Prostatectomy				
		1	2	1	0	3
	2	1	8	4	13
	3	0	1	4	5
Total		3	10	8	21

**Table 3** Cut-off values for classifying the predictive tests

Cut-off values			
		DW MRI mean	Combined DW
Prostatectomy	TRUS	ADC ( $\times 10^{-6}$	MRI and CHOL
GR	GR	$\text{mm}^2/\text{s}$ )	PET
	1	1 >1,200	>550
	2	2 850–1,200	240–550
	3	3 <850	<240

*GR* Gleason risk, *TRUS* transrectal ultrasound, *ADC* apparent diffusion coefficient,

*CHOL*  $^{11}\text{C}$ -choline, *PET* positron emission tomography, *SUV<sub>max</sub>* maximum

standardised uptake value, *DW MRI* diffusion-weighted magnetic resonance imaging

**Fig. 1** The pathologist provided transverse sections of the prostatectomy specimens (**a**), which were co-registered with T2W MRI (**b**), forming fused images (**c**). Axial slices are also shown of co-registered DW MRI (**d**), CHOL PET (**e**), and FDG PET (**f**), zooming in on the prostate. A region of interest contour (*yellow*) was defined on the DW MRI and then the mean ADC was taken from this contour. A peripheral zone contour (*green*) was defined on the T2W MRI and then the  $SUV_{max}$  was taken from the co-registered CHOL PET and FDG PET within this contour

**Fig. 2** Scatter plots of the predictive test values (from **a** DW MRI, **b** CHOL PET, **c** FDG PET, and **d** combined DW MRI/CHOL PET) versus the Gleason risk (GR). Where there is significant correlation or a trend towards correlation, a fitted regression line has been drawn. *Horizontal lines* have been drawn (corresponding to the cut-off values described in Table 2) for classifying the patients into GR groups

**Fig. 3** Box plot of the mean ADC in the region of interest (ROI) and the uninvolved peripheral zone (PZ)

A



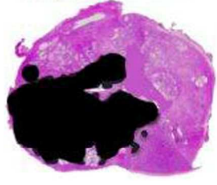

B



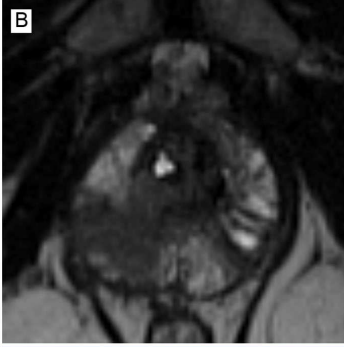

C



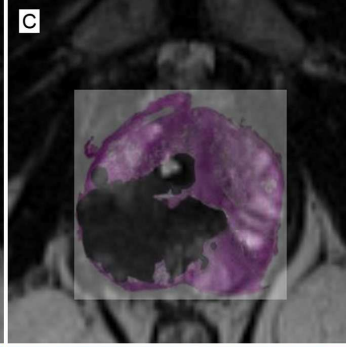

D



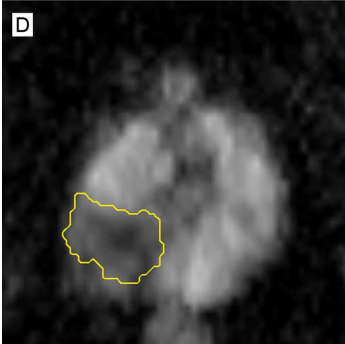

E



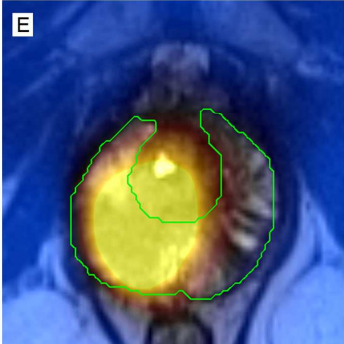

F

