

Minerva Access is the Institutional Repository of The University of Melbourne

Author/s:

Khan, W;Amad, A;Giampietro, V;Werden, E;De Simoni, S;O'Muircheartaigh, J;Westman, E;O'Daly, O;Williams, SCR;Brodtmann, A

Title:

The heterogeneous functional architecture of the posteromedial cortex is associated with selective functional connectivity differences in Alzheimer's disease

Date:

2020-04-15

Citation:

Khan, W., Amad, A., Giampietro, V., Werden, E., De Simoni, S., O'Muircheartaigh, J., Westman, E., O'Daly, O., Williams, S. C. R. & Brodtmann, A. (2020). The heterogeneous functional architecture of the posteromedial cortex is associated with selective functional connectivity differences in Alzheimer's disease. *Human Brain Mapping*, 41 (6), pp.1557-1572. <https://doi.org/10.1002/hbm.24894>.

Persistent Link:

<https://hdl.handle.net/11343/247047>

License:

CC BY

RESEARCH ARTICLE

The heterogeneous functional architecture of the posteromedial cortex is associated with selective functional connectivity differences in Alzheimer's disease

Wasim Khan^{1,2}   | Ali Amad^{2,3}   | Vincent Giampietro² | Emilio Werden¹ | Sara De Simoni⁴ | Jonathan O'Muircheartaigh^{2,10,11,12}   | Eric Westman^{2,5} | Owen O'Daly² | Steve C. R. Williams^{2,6,7,12} | Amy Brodtmann^{8,9} for the Alzheimer's Disease Neuroimaging Initiative

¹The Florey Institute for Neuroscience and Mental Health, University of Melbourne, Melbourne, Victoria, Australia

²Department of Neuroimaging, Institute of Psychiatry, Psychology, and Neuroscience (IoPPN), King's College London, London, UK

³Univ Lille Nord de France, CHRU de Lille, Lille, France

⁴Computational, Cognitive and Clinical Neuroimaging Laboratory, Imperial College London, Division of Brain Sciences, Hammersmith Hospital, London, UK

⁵Department of Neurobiology, Care Sciences and Society, Karolinska Institute, Stockholm, Sweden

⁶NIHR Biomedical Research Centre for Mental Health, King's College London, London, UK

⁷NIHR Biomedical Research Unit for Dementia, King's College London, London, UK

⁸Austin Health, Heidelberg, Melbourne, Victoria, Australia

⁹Eastern Clinical Research Unit, Monash University, Box Hill Hospital, Melbourne, Victoria, Australia

¹⁰Department of Forensic and Neurodevelopmental Sciences, Institute of Psychiatry, Psychology, and Neuroscience (IoPPN), King's College London, London, UK

¹¹Department of Perinatal Imaging and Health, St. Thomas' Hospital, King's College London, London, UK

¹²MRC Centre for Neurodevelopmental Disorders, King's College London, London, UK

Correspondence

Wasim Khan, The Florey Institute for Neuroscience and Mental Health, University of Melbourne, Melbourne, Victoria, Australia.
Email: khan.wasim@florey.edu.au

Funding information

National Health and Medical Research Council (NHMRC) Dementia Research Team Grant, Grant/Award Number: APP1094974; National Institute for Health Research (NIHR) Biomedical Research Centre at South London and Maudsley NHS Foundation Trust and King's College London; Sir Henry Dale Fellowship to JOM, Grant/Award Number: 206675/Z/17/Z; Department of Defense, Grant/Award Number: W81XWH-12-2-0012; National Institutes of Health, Grant/Award Number: U01 AG024904

Abstract

The posteromedial cortex (PMC) is a key region involved in the development and progression of Alzheimer's disease (AD). Previous studies have demonstrated a heterogeneous functional architecture of the region that is composed of discrete functional modules reflecting a complex pattern of functional connectivity. However, little is understood about the mechanisms underpinning this complex network architecture in neurodegenerative disease, and the differential vulnerability of connectivity-based subdivisions in the PMC to AD pathogenesis. Using a data-driven approach, we applied a constrained independent component analysis (ICA) on healthy adults from the Human Connectome Project to characterise the local functional connectivity patterns within the PMC, and its unique whole-brain functional connectivity. These distinct connectivity profiles were subsequently quantified in the Alzheimer's Disease

Data used in preparation of this article were obtained from the Alzheimer's Disease Neuroimaging Initiative (ADNI) database (adni.loni.usc.edu). As such, the investigators within the ADNI contributed to the design and implementation of ADNI and/or provided data but did not participate in analysis or writing of this report. A complete listing of ADNI investigators can be found at: http://adni.loni.usc.edu/wp-content/uploads/how_to_apply/ADNI_Acknowledgement_List.pdf

Steve C. R. Williams and Amy Brodtmann should be considered joint senior author.

This is an open access article under the terms of the Creative Commons Attribution License, which permits use, distribution and reproduction in any medium, provided the original work is properly cited.

© 2019 The Authors. *Human Brain Mapping* published by Wiley Periodicals, Inc.

Neuroimaging Initiative study, to examine functional connectivity differences in AD patients and cognitively normal (CN) participants, as well as the entire AD pathological spectrum. Our findings revealed decreased functional connectivity in the anterior precuneus, dorsal posterior cingulate cortex (PCC), and the central precuneus in AD patients compared to CN participants. Functional abnormalities in the dorsal PCC and central precuneus were also related to amyloid burden and volumetric hippocampal loss. Across the entire AD spectrum, functional connectivity of the central precuneus was associated with disease severity and specific deficits in memory and executive function. These findings provide new evidence showing that the PMC is selectively impacted in AD, with prominent network failures of the dorsal PCC and central precuneus underpinning the neurodegenerative and cognitive dysfunctions associated with the disease.

KEYWORDS

Alzheimer disease, fMRI, magnetic resonance imaging, multivariate analysis, posterior cingulate cortex, precuneus

1 | INTRODUCTION

Alzheimer's disease (AD) is a progressive neurodegenerative disorder characterised by a decline in memory and cognitive functions. The disease is related to the pathological accumulation of aggregated amyloid depositions and hyperphosphorylation of structural proteins which lead to metabolic alterations, functional loss, and structural changes in the brain. Convergent evidence across neuroscience disciplines suggests that proteinopathies progress trans-synaptically along brain networks, with neuronal dysfunction topographically spreading from a region of focal onset to non-adjacent regions in a predictable pattern manifesting over several years (Greicius & Kimmel, 2012; Liu et al., 2012). The location and distribution of pathogenic processes such as the accumulation of amyloid deposits has been consistently mapped to a network of heteromodal regions collectively known as the default mode network (DMN; Buckner et al., 2005).

Some of the earliest and consistent pathological changes observed in AD are evident in the posteromedial cortex (PMC)—an integrated hub region important for episodic memory encoding and retrieval (Greicius, Srivastava, Reiss, & Menon, 2004; K. Wang et al., 2007). Large decrements in glucose metabolism of the PMC and a vulnerability to amyloid pathology are consistent early features of AD which are known to manifest prior to the onset of clinical symptoms (Minoshima et al., 1997; Mintun et al., 2006). In the later stages of AD pathogenesis, a disruption to connections between the PMC and large-scale memory and visual networks can also be observed (H. Y. Zhang et al., 2009). This suggests that an accurate characterisation of PMC function is of vital importance to the understanding of AD development and progression. However, little is known about the pattern of PMC functional connectivity with distributed large-scale brain networks across different stages of the AD pathological spectrum.

Previous anatomical studies have demonstrated that the PMC consists of highly diverse cytoarchitectonics and is functionally heterogeneous (Margulies et al., 2009; Parvizi, Van Hoesen, Buckwalter, & Damasio, 2006; Vogt & Laureys, 2005). Yet, the PMC is often treated as having a homogenous functional architecture in studies of the DMN, despite its diverse patterns of functional connectivity (Y. Zhang et al., 2014). Recent work characterising the functional architecture of the PMC has shown that it consists of several different functional subdivisions that are associated with multiple large-scale brain networks at rest (Kernbach et al., 2018; Leech, Braga, & Sharp, 2012; S. Zhang & Li, 2012). In particular, the posterior cingulate cortex (PCC), which lies in the medial part of the inferior parietal lobe, exhibits distinct cytoarchitectonics with functional separation into dorsal and ventral areas (Leech, Kamourieh, Beckmann, & Sharp, 2011; Vogt, Vogt, & Laureys, 2006). This dorsal region of the PCC demonstrates strong connectivity with the DMN and other large-scale networks, including the frontoparietal network involved in executive control and the salience network for attention, thus implicating its role in modulating global network metastability (Hellyer, Scott, Shanahan, Sharp, & Leech, 2015; Leech et al., 2012). In contrast, the ventral region of the PCC is highly integrated within the DMN, particularly with key medial prefrontal and temporal nodes and is understood to be involved in internally directed cognition, such as memory retrieval and planning (Dastjerdi et al., 2011; Leech et al., 2012). As a result, studies have suggested that the PMC plays a central associative role across a wide-spectrum of integrated functions with evidence of its involvement in sensorimotor processing, cognitive functioning, and the processing of visual information (Hutchison, Culham, Flanagan, Everling, & Gallivan, 2015). However, only a handful of studies have examined the different functional subdivisions of the PMC in AD (Cauda et al., 2010; Xia et al., 2014). Furthermore, no studies have addressed, to the best of our knowledge the susceptibility of these subdivisions across the entire AD spectrum as

well as the relationship between PMC subdivisions and other well-established disease markers of AD pathology.

A few resting-state fMRI (rsfMRI) studies in AD have parcellated the PMC to examine its intrinsic functional architecture, however most have used a priori defined cortical seed regions to characterise its complex functional neuroanatomy (Cauda et al., 2010; Dillen et al., 2016; Margulies et al., 2009; Wu et al., 2016). Recent work has highlighted the advantages of connectivity-based parcellation methods for a more detailed insight into the organisation of regional specialisation of brain regions (Eickhoff, Thirion, Varoquaux, & Bzdok, 2015; Thirion, Varoquaux, Dohmatob, & Poline, 2014).

Here, we used high-resolution rsfMRI data from the Human Connectome Project (HCP) to fractionate the PMC into its subdivisions using a constrained independent component analysis (ICA) method and characterise its unique patterns of functional connectivity with large-scale brain networks. Subsequently, these detailed maps of the PMC were used to compare functional connectivity differences in AD using the publicly available and widely phenotyped Alzheimer's Disease Neuroimaging Initiative (ADNI) study. Specifically, the aim of this study was to examine functional connectivity changes in the different subdivisions of the PMC across the AD spectrum ($N = 155$), ranging from cognitively normal (CN) participants and participants with subjective memory complaints (SMC) through to those with mild cognitive impairment (MCI), and AD. We first characterised the functional connectivity of the PMC by examining disease-specific changes in AD patients compared to CN participants. The functional connectivity of PMC subdivisions that were disrupted in AD were subsequently tested for their association with amyloid burden and hippocampal volume measurements. Furthermore, we hypothesised that brain networks of PMC subdivisions that were strongly implicated in cognition would be associated with specific deficits in memory and executive function.

2 | MATERIALS AND METHODS

For this study, data was obtained from HCP (Van Essen et al., 2012; <http://www.humanconnectome.org/>) for defining PMC subdivisions and their functional connectivity patterns in healthy unaffected young adults. These detailed functional maps and results were later used to assess functional connectivity patterns in AD patients and CN participants from the ADNI database (<http://adni.loni.usc.edu/>). For the purposes of simplicity, we will describe these different datasets in the same order as the workflow from our analysis pipeline.

2.1 | Human Connectome Project

2.1.1 | Data and preprocessing

rsfMRI data for 100 unrelated healthy adult participants (age range: 22–36 years; 46 males) were obtained from the HCP S1200 data release. Participants had no documented history of mental illness, neurological disorder, or physical illness with known impact upon

brain functioning. This cohort of participants was selected such that there were no related participants within the cohort due to concerns over the heritability of neural features (Glahn et al., 2010). Data were acquired on a Siemens Skyra 3T scanner housed at Washington University in St. Louis (TR = 720 ms, TE = 33.1 ms, spatial resolution = $2 \times 2 \times 2 \text{ mm}^3$), collected in four separate 15-min runs on two different days (two per day). Each rsfMRI run consisted of 1,200 volumes which totalled to 4,800 volumes (over the four runs). Quality assurance and quality control procedures of HCP for rsfMRI data have been described previously (Marcus et al., 2013). The data we obtained had been minimally preprocessed by HCP (Fischl, 2012; Glasser et al., 2013; Jenkinson, Bannister, Brady, & Smith, 2002; Jenkinson, Beckmann, Behrens, Woolrich, & Smith, 2012), as well as denoised to remove non-neural spatiotemporal components (Griffanti et al., 2014; Salimi-Khorshidi et al., 2014) and high-pass filtered (Satterthwaite et al., 2013).

2.1.2 | Defining PMC functional subdivisions

A constrained ICA was performed using the minimally preprocessed HCP datasets in the FMRIB Software Library (FSL; 5.0.11) using the MELODIC tool (Beckmann, DeLuca, Devlin, & Smith, 2005). A temporal concatenation group ICA was constrained to extract components within a PMC mask, defined a priori using the Harvard-Oxford probabilistic atlas (Figure 1a). The PMC was constructed by selecting PCC and precuneus regions with a voxel probability threshold greater than 20% signal intensity. rsfMRI data within the mask of the PMC were spatially smoothed using an 8 mm full width at half maximum Gaussian (FWHM) kernel following masking. In order to determine the ideal number of ICA components to decompose the PMC into its distinct functional subdivisions, we performed a reproducibility analysis to assess the procedures trade-off between granularity and noise using the mICA toolbox (Moher Alsady, Blessing, & Beissner, 2016). Reproducibility analyses were performed for an ICA dimensionality range of 2–20 ICA components and showed that 10 ICA components were best representative of the underlying HCP data. Consequently, MELODIC was run to extract 10 ICA components for the PMC. Further details regarding the reproducibility analysis are provided in the Supporting Information Methods section.

2.1.3 | Characterising cortical functional connectivity of PMC subdivisions

Functional connectivity analysis was performed using a variant of the dual regression approach in FSL (Beckmann, Mackay, Filippini, & Smith, 2009; Filippini et al., 2009). The dual regression approach was primarily chosen to construct spatial maps that contain voxelwise information about the spatial location and magnitude of functional connectivity at the individual subject level with corresponding temporal dynamics contained within each PMC subdivision. Dual regression is a tool that utilises individual ICA components as templates to

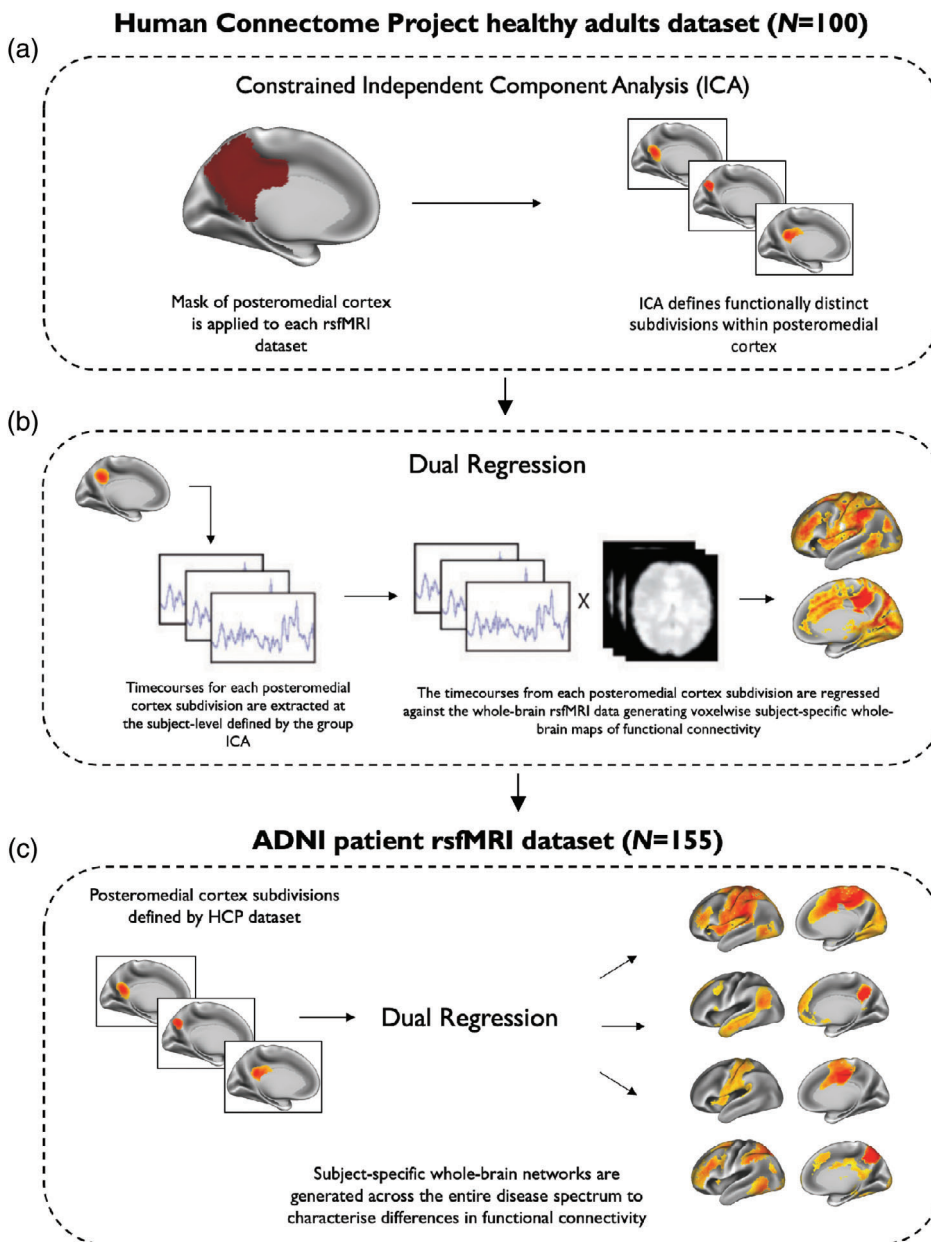

FIGURE 1 A schematic representation of the major steps involved in the functional connectivity analysis of the posteromedial cortex. (a) An ICA approach was used to fractionate subdivisions of the posteromedial cortex (PMC) by constraining the analysis to voxels within a pre-defined PMC mask in the HCP dataset. (b) In the same HCP dataset, a dual-regression analysis was used to define the functional connectivity patterns of each PMC subdivision by correlating its activity with voxels in the rest of the brain. (c) PMC subdivisions defined in the HCP dataset were used to characterise whole-brain functional connectivity of brain networks identified in the ADNI patient dataset ($N = 155$). This dataset included cognitively normal (CN) participants, participants with subjective memory complaints (SMC), early mild cognitive impairment (MCI) participants, late MCI participants, and patients with Alzheimer's disease (AD). The brain networks shown here in (c) were constrained to voxels of the same brain networks identified in the HCP dataset, shown in (b)

identify the corresponding functional connectivity maps of each participant (Nickerson, Smith, Öngür, & Beckmann, 2017). In accordance with previous work (Bonnelle et al., 2011; Leech et al., 2012; De Simoni et al., 2018), dual regression was used in the present study to obtain a voxelwise measure of functional connectivity between each voxel in the brain and the decomposed ICA signal of the PMC. This resulted in whole-brain networks of the PMC corresponding to the subdivisions identified with ICA. To define the functional connectivity patterns of each PMC subdivision in the HCP dataset using this variant of dual regression, a general-linear model was applied in two steps. First, all unthresholded ICA spatial maps of the PMC subdivisions were linearly regressed against whole-brain rsfMRI data (spatial regression), resulting in subject-specific timecourses for each ICA spatial map (i.e., each PMC subdivision). This step served to generate a subject-specific timecourse for each spatial map of the ICA while

controlling for the variance explained by the other spatial maps. Second, these timecourses were variance normalised and linearly regressed against whole-brain rsfMRI data in a separate general-linear model. In this step, timeseries were converted to subject-specific whole-brain spatial maps of the corresponding ICA component reflecting network coherence for each PMC subdivision (Figure 1b). Group average maps were calculated using a general-linear model (Figure 1c). To account for multiple comparisons, the TFCE method was used (Smith & Nichols, 2009) with 5,000 permutations.

2.2 | ADNI patient dataset

Data used for this study was obtained from the ADNI database (<http://adni.loni.usc.edu/>). ADNI is a multi-centre longitudinal

biomarker study that has enrolled over 1,500 CN participants, people with early or late stages of MCI, and patients with early AD (www.adni-info.org). ADNI was launched in 2003 as a public-private partnership, led by Principal Investigator Michael W. Weiner, MD and was approved by the institutional review board and ethics committees of participating institutions. Written informed consent was obtained according to the Declaration of Helsinki from all participants or their next of kin. For up-to-date information, see www.adni-info.org.

2.2.1 | Participants

All participants were downloaded from the ADNI-2 database (June 2018). Baseline scans were identified from all images that had undergone quality control implemented by the Mayo Clinic ($N = 827$; Jack et al., 2015). We selected all first available scans for each participant as their baseline scan ($N = 225$). Based on our inclusion criteria, several participants were excluded ($N = 53$) to ensure that we only retained data of a reasonable quality. This included any scans with motion parameters exceeding 1.5 mm of translation and/or rotation ($N = 11$), scans with an image quality rating >3 (image quality rated as: 1 = excellent; 2 = good; 3 = fair; 4 = poor; $N = 36$), presence of micro-haemorrhages or cysts ($N = 3$), or any other uncertainties in diagnosis ($N = 3$). Of the remaining 172 participants, if amyloid imaging or APOE genotyping was unavailable ($N = 17$), these participants were not

included for further analysis. PET amyloid imaging was performed using Florbetapir. A measure of amyloid burden was calculated from frontal, cingulate, parietal, and temporal regions and was averaged and divided by a whole cerebellum reference region to create a standardised uptake value ratio. A threshold of 1.11 was used to define amyloid positivity. This has been described in detail previously (Landau et al., 2013). Hippocampal volumes were calculated using FreeSurfer (version 6.0; <http://surfer.nmr.mgh.harvard.edu/>; Fischl, 2012).

A full description of the structural and functional image preprocessing steps for the ADNI study are provided in the Supporting Information Methods section. The final dataset of participants used in this study is summarised in Table 1. A complete list of participant scans used in this study is provided in Supporting Information Table S1.

2.2.2 | Assessment of memory performance and executive functioning

As a measure of memory performance, we used mini-mental-state examination (MMSE) scores and the 11-item Alzheimer's disease assessment scale-cognitive subscale (ADAS-Cog11) scores. Neuropsychological measures of verbal memory and executive function included Rey auditory verbal learning test (RAVLT) percentage forgetting scores and trail making test B scores, respectively.

TABLE 1 Demographic characteristics and metadata of the ADNI rsfMRI dataset ($N = 155$)

	CN ($N = 34$)	SMC ($N = 24$)	EMCI ($N = 43$)	LMCI ($N = 31$)	AD ($N = 23$)	P-value
Baseline age (years)	75.3 $\pm$ 6.3	71.9 $\pm$ 5.3	71.1 $\pm$ 6.9	71.2 $\pm$ 7.7	72.9 $\pm$ 7.7	.062
Sex (male %)	14 (41)	10 (42)	17 (40)	20 (65)	12 (52)	.20
Years of education	16.1 $\pm$ 2.0	16.7 $\pm$ 2.9	15.8 $\pm$ 2.8	16.6 $\pm$ 2.6	15.6 $\pm$ 2.7	.28
APOE ϵ 4 carriers (%)	11 (32)	8 (33)	22 (51)	14 (45)	18 (78)	.01
CDR sum-of-boxes	0.06 $\pm$ 0.2 ^{a,b,c}	0.04 $\pm$ 0.1 ^{a,b,c}	1.4 $\pm$ 1.0 ^{a,b,e}	1.7 $\pm$ 1.0 ^{c,d,e}	4.5 $\pm$ 1.2 ^{a,b,d,e}	<.001
MMSE	28.9 $\pm$ 1.1 ^{b,c}	29.1 $\pm$ 0.9 ^{b,c}	28.3 $\pm$ 1.7 ^c	27.5 $\pm$ 1.5 ^{c,d,e}	22.3 $\pm$ 2.5 ^{a,b,d,e}	<.001
ADAS-Cog11	5.6 $\pm$ 2.5 ^{a,b,c}	5.6 $\pm$ 2.3 ^{b,c}	7.8 $\pm$ 3.3 ^{b,c,d}	10.9 $\pm$ 4.1 ^{a,c,d,e}	24.3 $\pm$ 7.8 ^{a,b,d,e}	<.001
RAVLT forgetting (%)	39.1 $\pm$ 24.4 ^{b,c}	37.7 $\pm$ 22.4 ^{b,c}	54.7 $\pm$ 29.1 ^c	67.6 $\pm$ 25.9 ^{c,d,e}	95.5 $\pm$ 10.4 ^{a,b,d,e}	<.001
Trail making test B	89 $\pm$ 64 ^c	80 $\pm$ 42 ^e	100 $\pm$ 48 ^c	112 $\pm$ 65 ^c	209 $\pm$ 86 ^{a,b,d,e}	<.001
Amyloid Florbetapir SUVR ^g	1.15 $\pm$ 0.20 ^c	1.13 $\pm$ 0.18 ^c	1.21 $\pm$ 0.21 ^c	1.26 $\pm$ 0.25 ^c	1.45 $\pm$ 0.18 ^{a,b,d,e}	<.001
Hippocampal volume (ml) ^f	7.6 $\pm$ 0.84 ^c	7.7 $\pm$ 1.1 ^e	7.4 $\pm$ 0.9 ^c	7.2 $\pm$ 1.3	6.1 $\pm$ 1.1 ^{a,d,e}	<.001
Framewise displacement	0.15 $\pm$ 0.09	0.17 $\pm$ 0.09	0.14 $\pm$ 0.07	0.13 $\pm$ 0.05	0.13 $\pm$ 0.06	.66

Note: Results are displayed as mean $\pm$ SD. A Kruskal–Wallis rank sum test was used for comparison of group differences in continuous variables.

Categorical variables were inspected for group differences using a Fisher's exact test with p -values generated using 2000 Monte Carlo simulations.

Abbreviations: AD, Alzheimer's disease; ADAS-cog11, 11-item Alzheimer's disease assessment scale-cognitive subscale; CDR, clinical dementia rating scale sum-of-boxes; CN, cognitively normal; EMCI, early mild cognitive impairment; LMCI, late mild cognitive impairment; MMSE, mini-mental-state examination; RAVLT, Rey auditory verbal learning test; SMC, subjective memory complaints; SUVR, standardised uptake value ratio.

^aSignificant compared to EMCI participants.

^bSignificant compared to LMCI participants.

^cSignificant compared to AD patients.

^dSignificant compared to CN participants.

^eSignificant compared to SMC participants.

^fFourteen subjects were not considered due to poor FreeSurfer segmentations (SMC = 3, EMCI = 1, LMCI = 7, AD = 3).

^gFifteen subjects did not have available amyloid PET imaging (CN = 8, SMC = 2, LMCI = 4, AD = 1).

2.2.3 | Examining PMC functional connectivity patterns in AD patients and healthy controls

The 10 ICA spatial maps of the PMC subdivisions defined in the HCP dataset were used to characterise whole-brain PMC functional connectivity patterns in the ADNI dataset ($N = 155$). This was performed using the same dual regression procedure described above. Whole-brain maps of PMC functional connectivity were constrained to voxels identified within the same corresponding whole-brain map from the HCP cohort (Figure 1c). These functional maps were subsequently transformed back to their original native space. This resulted in functional maps that contained voxelwise information about the spatial location and magnitude of functional connectivity at the individual subject level (Filippini et al., 2009; D. T. Jones et al., 2016). The average beta of these spatial maps across all voxels was extracted as a final measure of functional connectivity. This approach was preferred over voxelwise statistical comparisons to avoid the potentially huge multiple comparison penalty associated with comparing several PMC networks across multiple groups. Summary metrics of these brain networks also provided the opportunity to extensively investigate their relationship with disease markers of AD pathology.

2.2.4 | Statistical analysis

All subsequent analyses were performed using the R statistical software environment (<http://www.r-project.org>; version 3.5.1; The R Core Team, 2018). Conditions for meeting normality assumptions were tested using QQ-plots, the distribution of residuals and the absence of multicollinearity. A Kruskal–Wallis rank sum test was used to compare continuous demographic and cognitive measures between groups and pairwise group differences were inspected using a pairwise Wilcoxon rank sum test with a Bonferroni adjustment. Categorical variables were compared using a Fisher's exact test. PMC brain networks that were not normally distributed were transformed using a Z-family of distributions (Chou, Polansky, & Mason, 1998; Johnson, 1949), after which no deviation from a normal distribution was observed via a Shapiro–Wilk normality test.

PMC functional connectivity differences were assessed between AD patients and healthy controls using a multivariate linear regression. Two different models were constructed: the first using age, sex, years of education and framewise displacement as covariates and the second additionally correcting for APOE $\epsilon 4$ genotype. Statistical significance of regression models was assessed using Type II multivariate analysis of variance (MANOVA) tests and the Pillai test statistic. Next, we tested the association of PMC brain networks found to be disrupted in AD with amyloid burden and hippocampal volume. These associations were tested using linear stepwise regression models in the R MASS package (Venables & Ripley, 2002). Models included predictors such as age, sex, years of education, and APOE $\epsilon 4$ genotype. Stepwise model selection was performed using the Akaike Information Criterion (AIC) using both backward and forward selection of predictors. For comparisons with hippocampal volume, intracranial

volume measurements were always included as a predictor in the final model.

To investigate the effect of PMC functional connectivity on cognition, we applied linear regression models on all participants at different stages of the AD pathological spectrum ($N = 155$; Table 1). Firstly, we tested the relationship between specific PMC brain networks that were found to be abnormal in AD with memory performance (i.e., MMSE) and clinical measures of disease severity (i.e., ADAS-Cog11). In additional models, we also compared disrupted PMC brain networks with executive functioning, using RAVLT percentage forgetting scores, and verbal memory measured using trail making test B scores. Regression models were constructed in a similar fashion as described above.

All analyses were corrected for multiple comparisons using the Bonferroni adjustment. Only results that survived multiple comparison correction with an alpha threshold of $\alpha = 0.05$ were reported in this study.

3 | RESULTS

3.1 | ADNI demographics

A total of 155 participants were selected for this study, consisting of CN participants ($N = 34$), participants with SMC ($N = 24$), early MCI participants ($N = 43$), late MCI participants ($N = 31$), and patients with AD ($N = 23$; Table 1). APOE $\epsilon 4$ carriers were significantly greater in proportion in AD patients, followed by early and late MCI participants ($p = .01$). Overall, AD patients and MCI participants demonstrated greater functional and cognitive impairments compared to CN participants on several clinical and neuropsychological tests ($p = <.001$). No significant differences were observed for sex distribution, years of education, and maximum framewise displacement of rsfMRI scans. We also did not observe any significant correlations between framewise displacement and PMC functional connectivity.

3.2 | PMC fractionation reveals distinct functional subdivisions

The ICA analysis from the HCP cohort identified 10 functionally distinct and spatially overlapping subdivisions of the PMC. These subdivisions can be observed on a functional parcellation map of the PMC shown in Figure 2a. Each PMC subdivision is also illustrated separately in Figure 2b. To ensure that our PMC fractionation was representative of the underlying HCP data and not an artefact of the number of components chosen for ICA decomposition, we performed a reproducibility analysis to select the ideal number of ICA components for decomposing the PMC signal. Results of this analysis demonstrated that 10 ICA components were ideal for fractionating the PMC (see Supporting Information Figure S1).

As illustrated in Figure 2a,b, five subdivisions were found to be located in the PCC, primarily in the ventral, dorsal, and anterior-dorsal

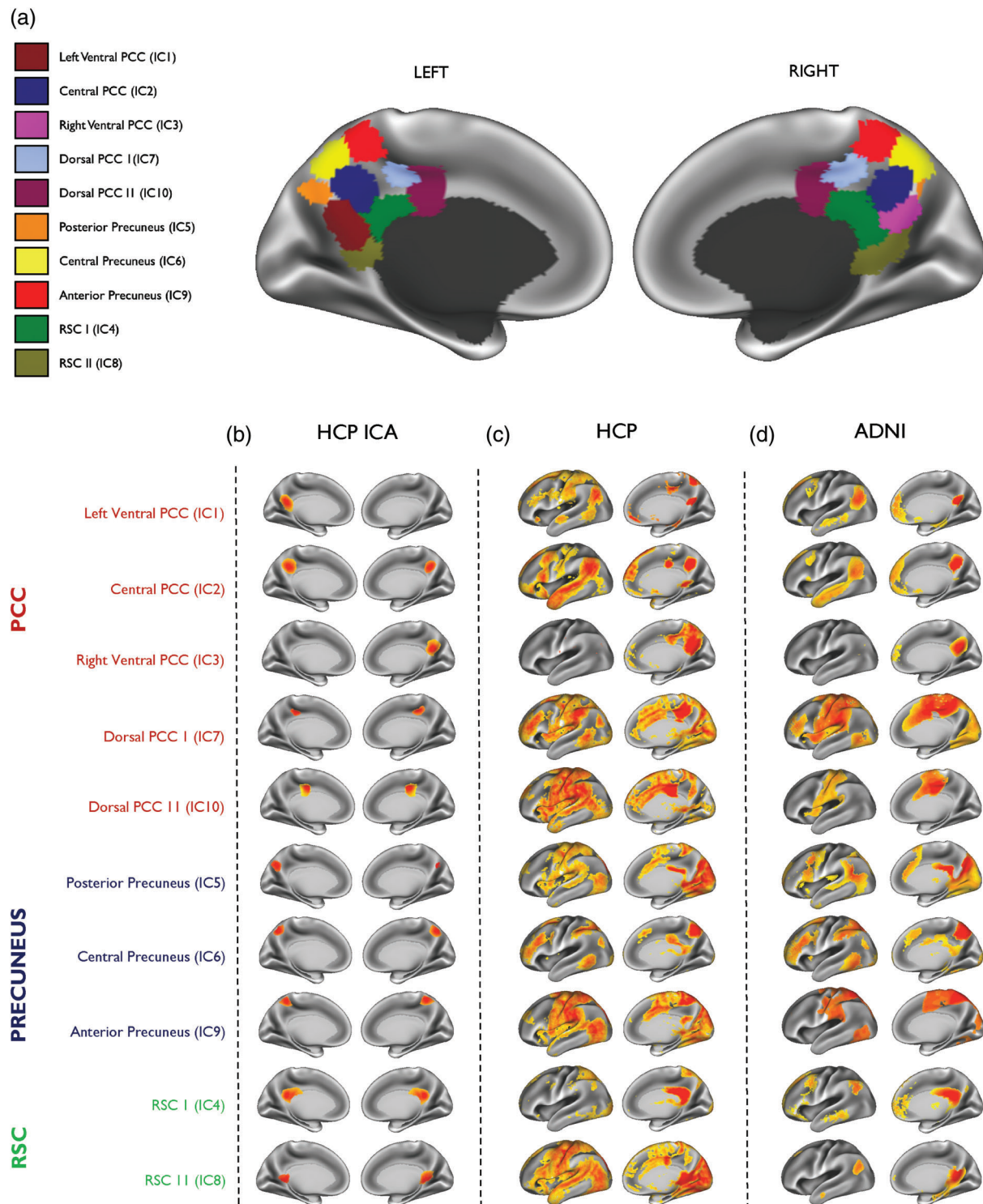

FIGURE 2 Subdivisions of the posteromedial cortex and their associated brain networks in the HCP cohort and ADNI patient dataset. (a) A parcellation map showing the location of all subdivisions defined in the posteromedial cortex (PMC) using the HCP dataset. (b) The location of each PMC subdivision is shown separately on the far left. Each subdivision (displayed as left and right medial hemispheres) is numbered by its ICA component and highlighted as anatomically representing the posterior cingulate cortex (PCC) in red, precuneus in blue and the retrosplenial cortex (RSC) in green. The whole-brain network (displayed as left lateral and right medial hemisphere) of the corresponding PMC subdivision is shown for (c) the HCP dataset and (d) the ADNI patient dataset ($N = 155$). Warmer colours indicate areas of high functional connectivity. All maps are thresholded at $p < .05$ and are family-wise-error corrected for multiple comparisons

parts. Three subdivisions were located in the anterior, central and posterior parts of the precuneus. Two subdivisions were found to be located in the RSC. Although PMC subdivisions shared a relatively low spatial similarity overall ($r = .06-.113$), the highest spatial overlap was

found between the dorsal and ventral parts of the PMC ($r = .113$; Figure 3a). This suggests that, despite some spatial overlap, the ICA results produced maps of considerable granularity and spatial separation.

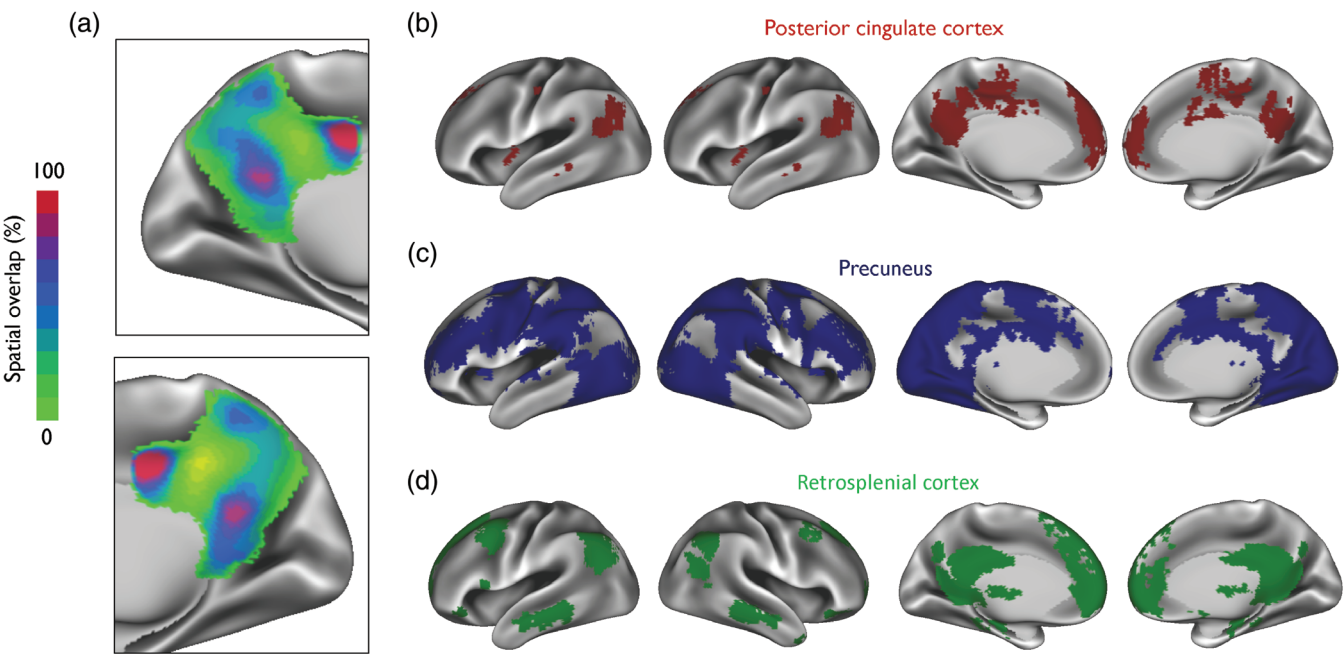

FIGURE 3 A spatial overlay map of posteromedial cortex functional subdivisions and its corresponding brain networks. (a) The overlap between all 10 subdivisions of the posteromedial cortex (PMC) is shown demonstrating the greatest overlap in the dorsal region of the posterior cingulate cortex (PCC), the ventral PCC and parts of the retrosplenial cortex (RSC). Also shown are spatial overlay masks of all brain networks originating from (b) the PCC, (c) the precuneus, and (d) the RSC. Maps are displayed as left and right lateral and medial hemispheres

	<i>t</i>	Cohen's <i>d</i>	<i>P</i> -value ^a	<i>P</i> -value ^b
PCC				
Left ventral PCC (IC 1)	−1.83	−.49	.07	.05
Central PCC (IC 2)	−1.76	−.48	.08	.07
Right ventral PCC (IC 3)	0.13	.04	.90	.99
Dorsal PCC I (IC 7)	−2.93	−.79	.004	.003
Dorsal PCC II (IC 10)	−1.06	−.29	.29	.36
Precuneus				
Posterior precuneus (IC 5)	−1.45	−.39	.15	.35
Central precuneus (IC 6)	−3.20	−.86	<.001	<.001
Anterior precuneus (IC 9)	−2.68	−.72	.008	.019
RSC				
RSC I (IC 4)	−0.68	−.18	.50	.69
RSC II (IC 8)	0.92	.25	.36	.13

TABLE 2 PMC functional connectivity differences in AD patients and CN participants

Note: Results have been corrected for multiple comparisons using the Bonferroni method.
Abbreviations: AD, Alzheimer's disease; CN, cognitively normal participants; IC, independent component; PCC, posterior cingulate cortex; PMC, posteromedial cortex; RSC, retrosplenial cortex.
^aCorrected for age, sex, years of education, and framewise displacement (MANOVA Pillai test statistic = 0.321; $p = .002$).
^bCorrected for age, sex, years of education, APOE ε4 genotype, and framewise displacement (MANOVA Pillai test statistic = 0.329; $p = .002$).

FIGURE 4 The relationship of the central precuneus and dorsal PCC networks with amyloid burden and hippocampal volume. Results are displayed for AD patients ($N = 23$) and CN participants ($N = 34$) in the ADNI dataset. Functional connectivity of (a) the central precuneus network, and (b) the dorsal PCC plotted versus PET Florbetapir measures of amyloid burden. Similar plots are illustrated for (c) the central precuneus network, and (d) the dorsal PCC network against FreeSurfer derived measures of hippocampal volume. The variance explained by each of the models (Adj. R^2) and p -values are displayed inset. Individual data points, regression lines and 95% CIs (grey bands) are displayed for each plot. Covariates considered in regression models included age, gender, years of education and APOE $\epsilon 4$ genotype. Models of hippocampal volume were corrected for intracranial volume measurements. AD, Alzheimer's disease; CN, cognitively normal; PCC, posterior cingulate cortex



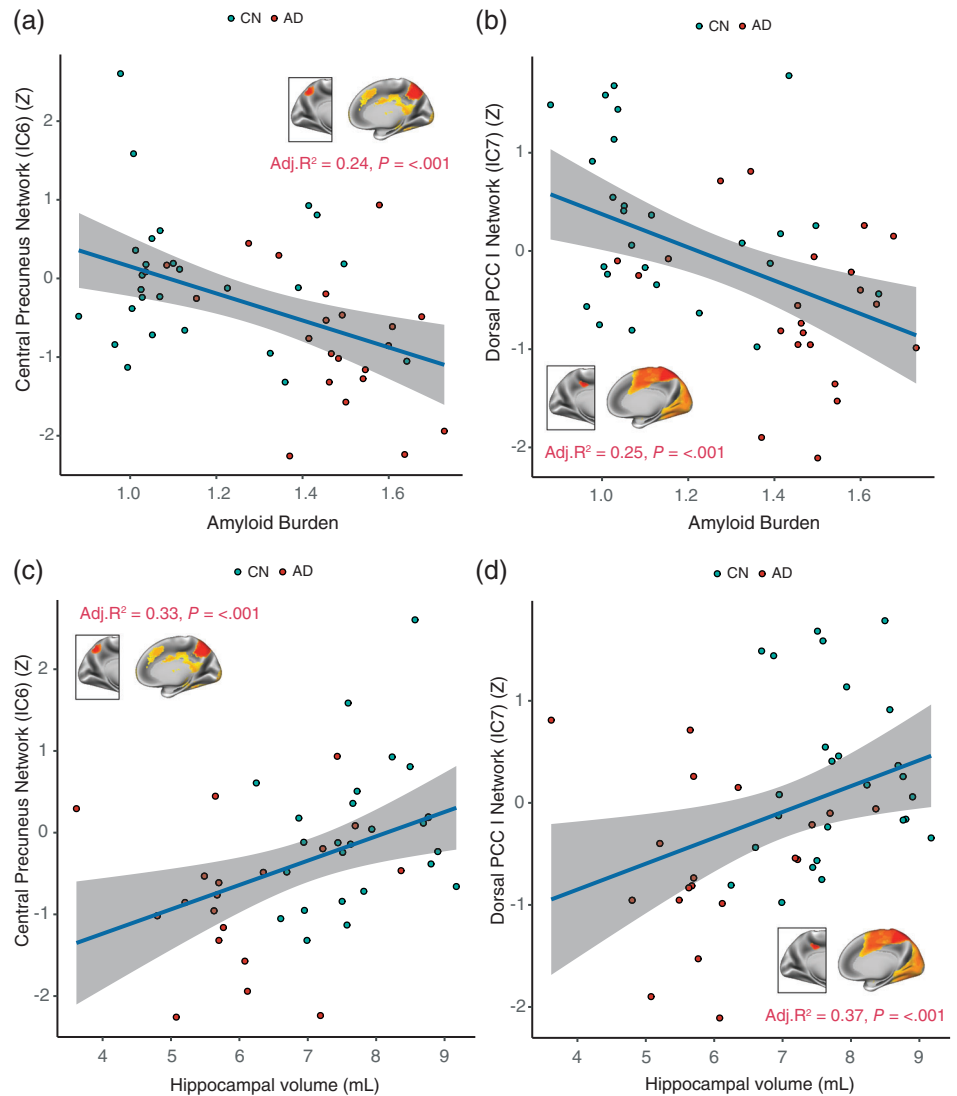

3.3 | Functional subdivisions of the PMC are connected to several distinct brain networks

Next, we investigated whether signals from the different PMC subdivisions correlated with activity in the rest of the brain. Subdivisions of the PMC and their associated brain networks are shown in Figure 2. Our findings showed a complex functional heterogeneity of the PMC where different subdivisions were found to be associated with several distinct brain networks (Figure 2c,d). The three subdivisions (IC5, IC6 and IC9) located within the precuneus revealed a distributed pattern of functional connectivity and included areas such as the frontal pole, supramarginal gyrus, temporal gyrus, occipital cortex, and occipital fusiform gyrus. For the five subdivisions of the PCC (IC1, IC2, IC3, IC7 and IC10), we found a more organised pattern of functional connectivity. Functional networks associated with IC1, IC2 and IC3 of the PCC were more DMN-like in appearance, whereas IC3 and IC7 resembled salience and frontoparietal networks covering parts of the inferior parietal regions, dorsolateral prefrontal cortex and pre-supplementary motor area. For the RSC, the two subdivisions (IC4 and IC8) showed similar patterns of functional connectivity.

We further generated spatial overlay masks of all the brain networks arising from the precuneus (Figure 3b), the PCC (Figure 3c), and the RSC (Figure 3d). These were not used to compare functional connectivity differences in our study, but rather to show areas of the brain that were functionally common within anatomical regions of the PMC. Overlay masks of the precuneus reveal that more areas of the brain are functionally correlated with its different functional subdivisions. For the precuneus and RSC, overlay masks appear to be topographically similar to the DMN.

3.4 | Functional connectivity of the PMC is reduced in AD

We compared the functional connectivity differences in PMC activity between AD patients ($N = 23$) and CN participants ($N = 34$). Results are described from two models, one corrected for age, sex, years of education and framewise displacement and the second additionally correcting for APOE $\epsilon 4$ genotype. These results are shown in Table 2. Comparisons were performed for the functional connectivity of all PMC

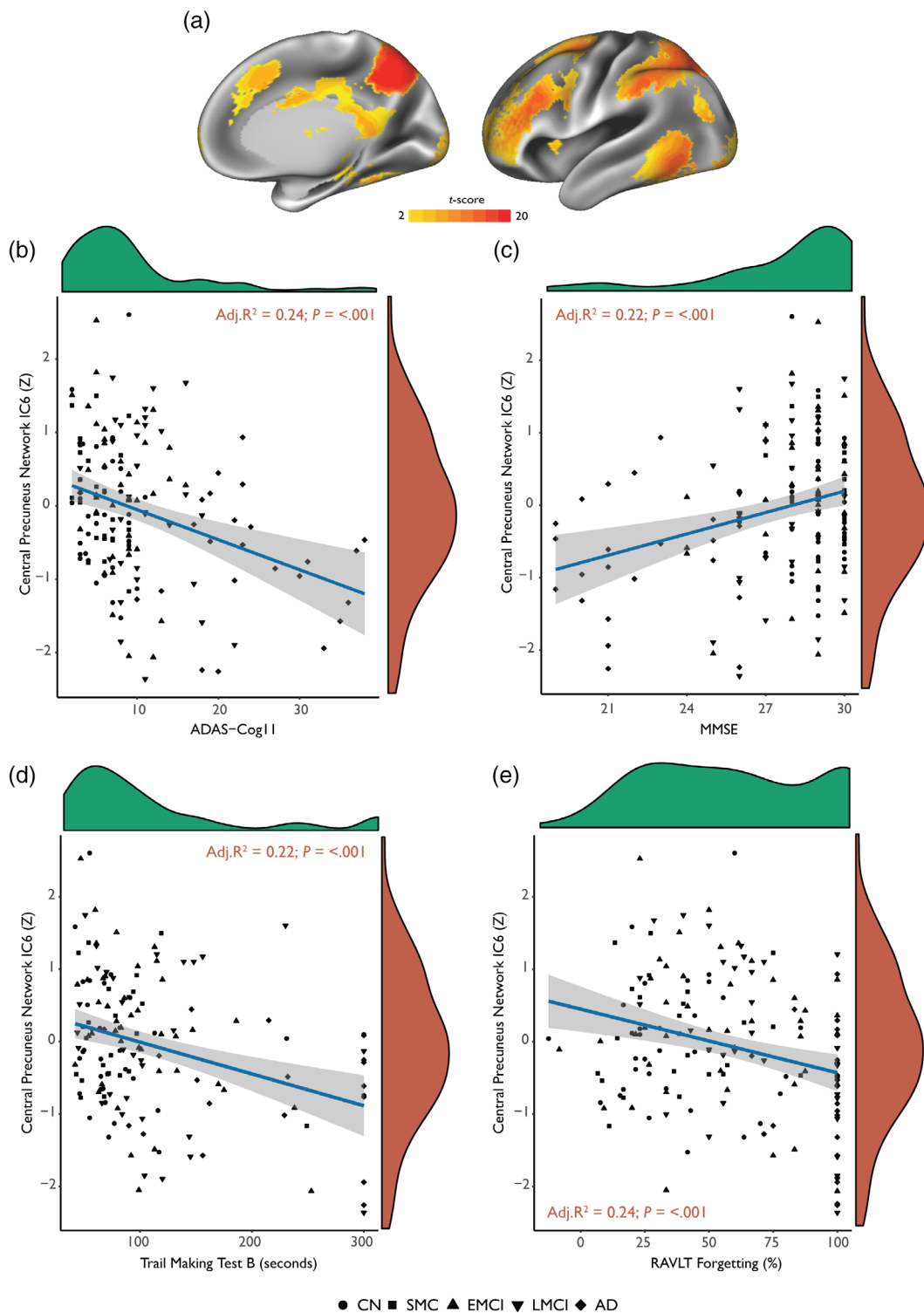

FIGURE 5 Functional connectivity of the central precuneus brain network is related to memory deficits and executive dysfunction across the Alzheimer's disease spectrum ($N = 155$). (a) Spatial map of the central precuneus "cognitive/associative" whole-brain network is displayed on left lateral and right medial hemispheres. Functional connectivity of this network is plotted against (b) the 11-item Alzheimer's disease assessment scale-cognitive subscale (ADAS-cog11) scores, (c) mini-mental-state examination (MMSE) scores, (d) trail making test B scores and (e) Rey auditory verbal learning test (RAVLT) forgetting scores expressed as percentages. The density distribution as marginal plots are displayed for cognitive variables in green and functional connectivity Z-scores in red. Regression lines are shown in blue with 95% CIs (grey bands). Results displayed inset are from linear regression models. Age, gender, years of education and APOE $\epsilon 4$ genotype were considered as covariates in a stepwise fashion using Akaike Information Criterion minimisation. CN, cognitively normal; SMC, subjective memory complaints; EMCI, early mild cognitive impairment; LMCI, late mild cognitive impairment; AD, Alzheimer's disease

subdivisions as no a priori hypotheses about specific network changes were postulated. The overall multivariate regression model was statistically significant (Pillai test statistic = 0.32; $p = .002$) and remained significant when additionally correcting for APOE $\epsilon 4$ genotype.

Functional networks associated with two PCC subdivisions demonstrated reduced functional connectivity patterns compared to CN participants. This included the brain network of the left ventral PCC (IC3; $t = -1.83$; Cohen's $d = -.49$; $p = .05$) and the dorsal PCC ($t = -2.93$; Cohen's $d = -.79$; $p = .003$). For the precuneus, functional networks of the central precuneus subdivision ($t = -3.20$; Cohen's $d = -.86$; $P = < .001$) and the anterior precuneus subdivision ($t = -2.68$; Cohen's $d = -.72$; $p = .019$) were significantly reduced in AD patients. No functional connectivity differences were observed for subdivisions of the RSC. We also did not find any significant increases in functional connectivity. Linear regression analyses were performed using these brain networks that were disrupted in AD patients to determine their association with amyloid burden and hippocampal volume. Results revealed that decreased functional connectivity of the dorsal PCC, and central precuneus were associated with greater levels of amyloid burden and lower hippocampal volumes (Figure 4).

3.5 | Central precuneus functional connectivity is associated with clinical disease progression, memory deficits and executive dysfunction

The central precuneus was strongly decreased in AD patients and has been previously implicated to play an integrated cognitive/associative role in the brain (Margulies et al., 2009). Therefore, we sought to determine whether aberrant functional connectivity of this PMC subdivision would be associated with disease severity and specific deficits in memory. Since no prior hypotheses were established regarding the different pathophysiological profiles of AD, we did not stratify participants on the basis of amyloid status (i.e., amyloid positive vs. amyloid negative). Instead, participants across the entire disease spectrum were included ($N = 155$; Table 1), ranging from CN participants and participants with SMC, through to participants with early and late stages of MCI, and finally patients diagnosed with AD.

Results showed that weaker functional connectivity of the central precuneus was significantly associated with increasing disease severity measured using ADAS-cog11 scores (Adj. $R^2 = .22$; $p = < .001$; Figure 5b). Weaker functional connectivity of the central precuneus was also significantly associated with lower MMSE scores (Adj. $R^2 = .21$; $p = < .001$; Figure 5c). A similar association was also observed with a measure of executive function, where lower central precuneus connectivity was significantly related to higher trail making test B scores (Figure 5d). A linear reduction in central precuneus functional connectivity was also associated with a linear increase in RAVLT percentage forgetting scores, suggesting that abnormal connectivity in the central precuneus network is also associated with verbal memory deficits (Figure 5e).

4 | DISCUSSION

In the current study, we used a data-driven approach to fractionate the PMC in the HCP dataset and assess how its distinct patterns of functional connectivity may be selectively vulnerable to network dysfunction in AD using the ADNI rsfMRI dataset. Using rsfMRI and multivariate analysis techniques a number of interesting findings emerged from this study. Firstly, the PMC was found to be functionally heterogeneous revealing a complex network architecture composed of discrete functional modules and distinct patterns of connectivity to widespread brain regions. Secondly, functional connectivity was not uniformly affected in AD, but rather selectively impacted the dorsal PCC and central precuneus, resulting in network failures that were associated with amyloid burden and volumetric hippocampal loss. Since the central precuneus has been previously implicated as an integrative hub for higher-order cognitive processing, we investigated its patterns of functional connectivity across the AD pathological spectrum—defined here as a scale ranging from CN participants and participants with SMC, through to those with different stages of MCI, and patients diagnosed with AD. This investigation revealed that diminished functional connectivity of the central precuneus was related to clinical disease severity, as well as specific deficits in memory and executive function, showing that network aberrations in this region may underlie specific cognitive abnormalities in AD.

4.1 | PMC possesses distinct functional modules with independent contributions from distributed networks

Previous evidence suggests that the PMC represents a critical gateway for information processing, acting as an interconnecting hub for converging information across segregated processing pathways (Parvizi et al., 2006; Vogt & Laureys, 2005). Functional connectivity analyses reveal that the PMC has a complex functional organisation and is highly functionally heterogeneous (Dastjerdi et al., 2011; Margulies et al., 2009). It is also cytoarchitecturally distinct, with functional dissociation into a dorsal region showing strong connectivity patterns with multiple intrinsic networks and a ventral region that is highly integrated with the DMN at rest (Leech et al., 2011). Our work using two independent datasets to investigate the functional architecture of the PMC is consistent with these findings, showing that discrete functional modules of the PMC are associated with multiple large-scale networks. More importantly, our parcellations show that the PCC possesses an extensive pattern of functional connectivity converging information across several networks involved in attentional control and cognition. The precuneus was also found to be highly functionally subspecialised with discrete subdivisions demarcating a broadly anterior–posterior functional divergence (S. Zhang & Li, 2012). This is consistent with previous anatomical and rsfMRI connectivity-based parcellation studies of the precuneus demonstrating discrete functional roles for an anterior subdivision (executive), a

central subdivision (cognitive/associative), and a posterior subdivision (visual information processing; Margulies et al., 2009). Finally, the RSC was delineated into two subdivisions underpinning a core network of brain regions known to be involved in a broad range of cognitive functions, including episodic memory, as well as navigation and future planning (Vann, Aggleton, & Maguire, 2009). Despite the complex functional organisation and high metabolic demands of the PMC, it is abnormally and preferentially affected by underlying neurodegenerative pathologies (Buckner et al., 2009; Seeley, Crawford, Zhou, Miller, & Greicius, 2009). However, little is known about how the distinct connectivity profiles of such a functionally heterogeneous association hub contribute to the network failures widely reported in AD.

4.2 | Functional connectivity of the PMC is selectively impacted in AD

Having demonstrated that neural signals within the PMC are functionally discrete that reflect independent contributions from different networks, we next sought to determine the functional connectivity differences in AD using the ADNI dataset. For the PCC, we observed decreased functional connectivity patterns in the left ventral PCC and dorsal PCC subdivisions in AD patients compared to CN participants. Disruption of the ventral PCC network is consistent with previous studies showing a progressive breakdown of connections with the PCC and hippocampus in AD (Villain et al., 2010; Zhou et al., 2008), and previous findings highlighting the relationship between cingulum bundle atrophy and subsequent PCC hypometabolism (Villain et al., 2008). Moreover, these functional disruptions have been described in relation to an early and restricted involvement of the ventral PCC network, followed by subsequent cascades to the dorsal PCC at the AD dementia stage (Mutlu et al., 2016). However, we found the functional connectivity of the dorsal PCC was more prominently affected in AD, which is in accordance with a recent study showing that functional connectivity alterations originated in the dorsal PCC and later expanded to the ventral PCC region in severe AD cases (Wu et al., 2016). Recent work has also shown the dorsal PCC to be an integrative nexus of cortical connectivity responsible for modulating cognitive control processes (Leech et al., 2012). It is therefore plausible that the integrative network architecture, synchronous neural activity and region-specific high information processing loads of the dorsal PCC may partly explain early episodic memory deficits in AD.

For the precuneus, we also observed functional connectivity decreases for the anterior and central subdivisions in AD patients. Altered precuneus functional connectivity has been extensively reported in AD (Binnewijzend et al., 2012; Damoiseaux, Prater, Miller, & Greicius, 2012; L. Wang et al., 2006). The precuneus has also been implicated in high-level cognitive functions including episodic memory retrieval (Cavanna & Trimble, 2006; S. Zhang & Li, 2012) and previous neuroimaging findings have found disruptions of the precuneus to be associated with memory dysfunctions and visuospatial abnormalities in AD (D. Jones et al., 2011; Karas et al., 2007). It has been suggested that these abnormalities may underpin a

precuneus-hippocampal disconnection, and functional reductions in connected regions to the anterior cingulate (Sheline et al., 2010). Taken together, our findings concur with previous studies showing that different subregions of the PMC exhibit a differential vulnerability to AD (Petrella, Prince, Wang, Hellegers, & Doraiswamy, 2007; Wu et al., 2016; Xia et al., 2014).

The PMC is known to be one of the earlier regions to be preferentially affected by the neurodegenerative mechanisms in AD (Buckner et al., 2005; Klunk et al., 2004). Network failures in the dorsal PCC and central precuneus were found to be strongly associated with amyloid burden and volumetric hippocampal loss. Evidence suggests that neurodegenerative diseases may preferentially target functional networks of highly integrated association regions causing proteinopathies to topographically spread across synaptic convergence zones (Raj, Kuceyeski, & Weiner, 2012; Seeley et al., 2009; Warren et al., 2013). Furthermore, neurodegeneration in hippocampal regions has been postulated to disrupt network homeostasis (Jones et al., 2016) and a preferential accumulation of amyloid in hub regions has been linked to the disintegration of the DMN (Mormino et al., 2011; Palmqvist et al., 2017). However, there still remains a considerable debate as to whether widespread network dysfunctions in highly integrated regions play an aetiological role in the pathogenic spread of disease pathology or whether such aberrant network processes are secondary to degenerative insults (Jacobs et al., 2018).

4.3 | Diminished functional connectivity of the central precuneus is associated with cognitive abnormalities across the AD spectrum

Despite the importance of the precuneus as a nexus for memory function in AD, it is relatively unknown how its underlying network properties become affected by AD and progress during different stages of the pathophysiological spectrum. Our findings demonstrate that the strength of functional connectivity in the central precuneus subdivision is associated with clinical measures of disease progression across the AD spectrum, suggesting that functional abnormalities in this region may be apparent prior to clinical symptoms. Previously, research has also shown that DMN abnormalities are widely evident in MCI patients and can be used to distinguish some that undergo cognitive decline and conversion to AD from those that remain clinically stable (Petrella, Sheldon, Prince, Calhoun, & Doraiswamy, 2011). Abnormal functional connectivity of the precuneus has also been reported in CN persons with elevated levels of amyloid (Drzezga et al., 2011), as well as CN APOE ϵ 4 carriers without preclinical amyloid deposition (Sheline et al., 2010). We further show that reduced functional connectivity of the central precuneus is related to memory and executive abnormalities across the AD spectrum. This finding may suggest that cascading network failures in the central precuneus underpin the cognitive manifestations caused by the chronic effects of AD. A number of prior neuroimaging studies have also shown heightened activation of the precuneus during episodic and autobiographical memory tasks providing critical insights into the networks

involvement in regulating cognition (Bzdok et al., 2015; Cavanna & Trimble, 2006; Margulies et al., 2009).

4.4 | Limitations and future directions

In light of several interesting findings from this study, some potential limitations should be taken into consideration. In the ADNI dataset, rsfMRI scans are known to contain “pencil” artefacts in part of the left lateral frontal lobe and have been observed to decrease functional connectivity in that region (Jones et al., 2016). Since we were uncertain as to how this may affect our analysis, we took all necessary precautions to avoid this region in our functional connectivity comparisons. Inherent limitations in fMRI scans obtained from the ADNI dataset could also be explained by the multi-centre design of the study. Although considerable efforts in ADNI were taken to harmonise acquisition protocols across different study sites, we cannot exclude the possibility that some differences in acquisition may have remained.

Future explorations should also consider the recently described Human Connectome Project in Aging (HCP-A) to elucidate how the functional connectivity of posterior midline regions of the cortex vary from the spectrum of normal ageing and neurodegenerative disease (Bookheimer et al., 2019). It may also be argued that a finer and more detailed organisation of the PMC can be unravelled when intrinsic connectivity is studied within an individual (Laumann et al., 2015). Recent evidence has suggested that the DMN comprises multiple parallel interdigitated networks that show specialisation across juxtaposed regions (Braga & Buckner, 2017). Future studies aiming to understand how these networks are modulated to control information processing may provide general insights into cognitive control and their dysfunction in neurodegenerative illnesses.

5 | CONCLUSION

The functional organisation of the PMC uncovers distinct functional forms in local patterns of connectivity that are coupled to multiple large distributed networks in the brain. Analysing the connectivity profiles of these networks in AD reveals selective and prominent network disruptions of the dorsal PCC and central precuneus whose functional connectivity patterns are linked with amyloid burden and volumetric hippocampal loss. Across the entire AD pathological spectrum, diminished functional connectivity of the central precuneus is associated with disease severity and specific cognitive impairments, highlighting the relationship between network disintegration in this region and subsequent cognitive manifestations. Our findings accentuate the importance of a differential functional vulnerability of the PMC, showing that distinct functional abnormalities in this hub region are related to the pathological and cognitive manifestations of AD.

ACKNOWLEDGMENTS

Data were provided (in part) by the Human Connectome Project, WU-Minn Consortium (Principal Investigators: David Van Essen and Kamil Ugurbil; 1U54MH091657) funded by the 16 NIH Institutes and Centers

that support the NIH Blueprint for Neuroscience Research; and by the McDonnell Center for Systems Neuroscience at Washington University.

Data collection and sharing for this project was funded by the Alzheimer's Disease Neuroimaging Initiative (ADNI; National Institutes of Health Grant U01 AG024904) and DOD ADNI (Department of Defense award number W81XWH-12-2-0012). ADNI is funded by the National Institute on Aging, the National Institute of Biomedical Imaging and Bioengineering, and through generous contributions from the following: AbbVie, Alzheimer's Association; Alzheimer's Drug Discovery Foundation; Araclon Biotech; BioClinica, Inc.; Biogen; Bristol-Myers Squibb Company; CereSpir, Inc.; Cogstate; Eisai Inc.; Elan Pharmaceuticals, Inc.; Eli Lilly and Company; EuroImmun; F. Hoffmann-La Roche Ltd and its affiliated company Genentech, Inc.; Fujirebio; GE Healthcare; IXICO Ltd.; Janssen Alzheimer Immunotherapy Research & Development, LLC.; Johnson & Johnson Pharmaceutical Research & Development LLC.; Lumosity; Lundbeck; Merck & Co., Inc.; Meso Scale Diagnostics, LLC.; NeuroRx Research; Neurotrack Technologies; Novartis Pharmaceuticals Corporation; Pfizer Inc.; Piramal Imaging; Servier; Takeda Pharmaceutical Company; and Transition Therapeutics. The Canadian Institutes of Health Research is providing funds to support ADNI clinical sites in Canada. Private sector contributions are facilitated by the Foundation for the National Institutes of Health (www.fnih.org). The grantee organisation is the Northern California Institute for Research and Education, and the study is coordinated by the Alzheimer's Therapeutic Research Institute at the University of Southern California. ADNI data are disseminated by the Laboratory for Neuro Imaging at the University of Southern California.

We would like to thank Dr Andrew Simmons for his helpful discussions and advice regarding the interpretation of results. We also thank and are grateful to Chris Webb and Rodney Lewis for their work and management of the data processing clusters used for the analysis of all data in this study.

CONFLICT OF INTEREST

The authors in this study report no conflicts of interest.

DATA AVAILABILITY STATEMENT

The data that support the findings of this study are available from the corresponding author upon reasonable request.

ORCID

Wasim Khan   <https://orcid.org/0000-0002-4489-4945>

Ali Amad   <https://orcid.org/0000-0002-9029-2910>

Jonathan O'Muircheartaigh   <https://orcid.org/0000-0002-8033-6959>

REFERENCES

- Beckmann, C. F., DeLuca, M., Devlin, J. T., & Smith, S. M. (2005). Investigations into resting-state connectivity using independent component analysis. *Philosophical Transactions of the Royal Society B: Biological Sciences*, 360, 1001–1013.
- Beckmann, C. F., Mackay, C. E., Filippini, N., & Smith, S. M. (2009). Group comparison of resting-state fMRI data using multi-subject ICA and dual regression. *OHBIM*. <https://fsl.fmrib.ox.ac.uk/fsl/fslwiki/DualRegression>

- Binnewijzend, M. A. A., Schoonheim, M. M., Sanz-Arigita, E., Wink, A. M., van der Flier, W. M., Tolboom, N., ... Barkhof, F. (2012). Resting-state fMRI changes in Alzheimer's disease and mild cognitive impairment. *Neurobiology of Aging*, 33, 2018–2028.
- Bonnelle, V., Leech, R., Kinnunen, K. M., Ham, T. E., Beckmann, C. F., De Boissezon, X., ... Sharp, D. J. (2011). Default mode network connectivity predicts sustained attention deficits after traumatic brain injury. *The Journal of Neuroscience*, 31, 13442–13451.
- Bookheimer, S. Y., Salat, D. H., Terpstra, M., Ances, B. M., Barch, D. M., Buckner, R. L., ... Yacoub, E. (2019). The lifespan Human Connectome Project in aging: An overview. *NeuroImage*, 185, 335–348.
- Braga, R. M., & Buckner, R. L. (2017). Parallel interdigitated distributed networks within the individual estimated by intrinsic functional connectivity. *Neuron*, 95, 457–471.e5. <https://doi.org/10.1016/j.neuron.2017.06.038>
- Buckner, R. L., Sepulcre, J., Talukdar, T., Krienen, F. M., Liu, H., Hedden, T., ... Johnson, K. A. (2009). Cortical hubs revealed by intrinsic functional connectivity: Mapping, assessment of stability, and relation to Alzheimer's disease. *The Journal of Neuroscience*, 29, 1860–1873.
- Buckner, R. L., Snyder, A. Z., Shannon, B. J., LaRossa, G., Sachs, R., Fotenos, A. F., ... Mintun, M. A. (2005). Molecular, structural, and functional characterization of Alzheimer's disease: Evidence for a relationship between default activity, amyloid, and memory. *The Journal of Neuroscience*, 25, 7709–7717.
- Bzdok, D., Heeger, A., Langner, R., Laird, A. R., Fox, P. T., Palomero-Gallagher, N., ... Eickhoff, S. B. (2015). Subspecialization in the human posterior medial cortex. *NeuroImage*, 106, 55–71.
- Cauda, F., Geminiani, G., D'Agata, F., Sacco, K., Duca, S., Bagshaw, A. P., & Cavanna, A. E. (2010). Functional connectivity of the posteromedial cortex. *PLoS One*, 5, 1–11.
- Cavanna, A. E., & Trimble, M. R. (2006). The precuneus: A review of its functional anatomy and behavioural correlates. *Brain*, 129, 564–583.
- Chou, Y.-M., Polansky, A. M., & Mason, R. L. (1998). Transforming non-normal data to normality in statistical process control. *Journal of Quality Technology*, 30, 133–141.
- Damoiseaux, J. S., Prater, K. E., Miller, B. L., & Greicius, M. D. (2012). Functional connectivity tracks clinical deterioration in Alzheimer's disease. *Neurobiology of Aging*, 33, 828.e19–828.e30.
- Dastjerdi, M., Foster, B. L., Nasrullah, S., Rauschecker, A. M., Dougherty, R. F., Townsend, J. D., ... Parvizi, J. (2011). Differential electrophysiological response during rest, self-referential, and non-self-referential tasks in human posteromedial cortex. *Proceedings of the National Academy of Sciences of the United States of America*, 108, 3023–3028.
- De Simoni, S., Jenkins, P. O., Bourke, N. J., Fleminger, J. J., Hellyer, P. J., Jolly, A. E., ... Sharp, D. J. (2018). Altered caudate connectivity is associated with executive dysfunction after traumatic brain injury. *Brain*, 141, 148–164.
- Dillen, K. N. H., Jacobs, H. I. L., Kukulja, J., von Reutern, B., Richter, N., Onur, Ö. A., ... Fink, G. R. (2016). Aberrant functional connectivity differentiates retrosplenial cortex from posterior cingulate cortex in prodromal Alzheimer's disease. *Neurobiology of Aging*, 44, 114–126.
- Drzezga, A., Becker, J. A., Van Dijk, K. R. A., Sreenivasan, A., Talukdar, T., Sullivan, C., ... Sperling, R. A. (2011). Neuronal dysfunction and disconnection of cortical hubs in non-demented subjects with elevated amyloid burden. *Brain*, 134, 1635–1646.
- Eickhoff, S. B., Thirion, B., Varoquaux, G., & Bzdok, D. (2015). Connectivity-based parcellation: Critique and implications. *Human Brain Mapping*, 36, 4771–4792.
- Filippini, N., MacIntosh, B. J., Hough, M. G., Goodwin, G. M., Frisoni, G. B., Smith, S. M., ... Mackay, C. E. (2009). Distinct patterns of brain activity in young carriers of the APOE E4 allele. *Proceedings of the National Academy of Sciences of the United States of America*, 106, 7209–7214.
- Fischl, B. (2012). FreeSurfer. *NeuroImage*, 62, 774–781.
- Glahn, D. C., Winkler, A. M., Kochunov, P., Almasy, L., Duggirala, R., Carless, M. A., ... Blangero, J. (2010). Genetic control over the resting brain. *Proceedings of the National Academy of Sciences of the United States of America*, 107, 1223–1228.
- Glasser, M. F., Sotiropoulos, S. N., Wilson, J. A., Coalson, T. S., Fischl, B., Andersson, J. L., ... Jenkinson, M. (2013). The minimal preprocessing pipelines for the human connectome project. *NeuroImage*, 80, 105–124.
- Greicius, M. D., & Kimmel, D. L. (2012). Neuroimaging insights into network-based neurodegeneration. *Current Opinion in Neurology*, 25, 727–734.
- Greicius, M. D., Srivastava, G., Reiss, A. L., & Menon, V. (2004). Default-mode network activity distinguishes Alzheimer's disease from healthy aging: Evidence from functional MRI. *Proceedings of the National Academy of Sciences of the United States of America*, 101, 4637–4642.
- Griffanti, L., Salimi-Khorshidi, G., Beckmann, C. F., Auerbach, E. J., Douaud, G., Sexton, C. E., ... Smith, S. M. (2014). ICA-based artefact removal and accelerated fMRI acquisition for improved resting state network imaging. *NeuroImage*, 95, 232–247.
- Hellyer, P. J., Scott, G., Shanahan, M., Sharp, D. J., & Leech, R. (2015). Cognitive flexibility through metastable neural dynamics is disrupted by damage to the structural connectome. *The Journal of Neuroscience*, 35, 9050–9063.
- Hutchison, R. M., Culham, J. C., Flanagan, J. R., Everling, S., & Gallivan, J. P. (2015). Functional subdivisions of medial parieto-occipital cortex in humans and nonhuman primates using resting-state fMRI. *NeuroImage*, 116, 10–29.
- Jack, C. R., Barnes, J., Bernstein, M. A., Borowski, B. J., Brewer, J., Clegg, S., ... Weiner, M. (2015). Magnetic resonance imaging in Alzheimer's disease neuroimaging initiative 2. *Alzheimer's & Dementia*, 11, 740–756.
- Jacobs, H. I. L., Hedden, T., Schultz, A. P., Sepulcre, J., Perea, R. D., Amariglio, R. E., ... Johnson, K. A. (2018). Structural tract alterations predict downstream tau accumulation in amyloid-positive older individuals. *Nature Neuroscience*, 21, 424–431.
- Jenkinson, M., Bannister, P., Brady, M., & Smith, S. (2002). Improved optimization for the robust and accurate linear registration and motion correction of brain images. *NeuroImage*, 17, 825–841.
- Jenkinson, M., Beckmann, C. F., Behrens, T. E. J., Woolrich, M. W., & Smith, S. M. (2012). FSL. *NeuroImage*, 62, 782–790.
- Johnson, N. L. (1949). Systems of frequency curves generated by methods of translation. *Biometrika*, 36, 149–176.
- Jones, D., Machulda, M., Vemuri, P., McDade, E., Zeng, G., Senjem, M., ... Jack, C. (2011). Age related changes in the default mode network are more advanced in Alzheimer's disease. *Neurology*, 77, 1524–1531.
- Jones, D. T., Knopman, D. S., Gunter, J. L., Graff-Radford, J., Vemuri, P., Boeve, B. F., ... Jack, C. R. (2016). Cascading network failure across the Alzheimer's disease spectrum. *Brain*, 139, 547–562.
- Karas, G., Scheltens, P., Rombouts, S., Van Schijndel, R., Klein, M., Jones, B., ... Barkhof, F. (2007). Precuneus atrophy in early-onset Alzheimer's disease: A morphometric structural MRI study. *Neuroradiology*, 49, 967–976.
- Kernbach, J. M., Thomas Yeo, B. T., Smallwood, J., Margulies, D. S., De Schotten, M. T., Walter, H., ... Bzdok, D. (2018). Subspecialization within default mode nodes characterized in 10,000 UKBiobank participants. *Proceedings of the National Academy of Sciences of the United States of America*, 115, 12295–12300.
- Klunk, W. E., Engler, H., Nordberg, A., Wang, Y., Blomqvist, G., Holt, D. P., ... Långström, B. (2004). Imaging brain amyloid in Alzheimer's disease with Pittsburgh compound-B. *Annals of Neurology*, 55, 306–319.
- Landau, S. M., Breault, C., Joshi, A. D., Pontecorvo, M., Mathis, C. A., Jagust, W. J., & Mintun, M. A. (2013). Amyloid-imaging with Pittsburgh compound B and Florbetapir: Comparing radiotracers and quantification methods. *Journal of Nuclear Medicine*, 54, 70–77.
- Laumann, T. O., Gordon, E. M., Adeyemo, B., Snyder, A. Z., Joo, S. J., Chen, M. Y., ... Petersen, S. E. (2015). Functional system and areal

- organization of a highly sampled individual human brain. *Neuron*, 87, 657–670. <https://doi.org/10.1016/j.neuron.2015.06.037>
- Leech, R., Braga, R., & Sharp, D. J. (2012). Echoes of the brain within the posterior cingulate cortex. *The Journal of Neuroscience*, 32, 215–222.
- Leech, R., Kamourieh, S., Beckmann, C. F., & Sharp, D. J. (2011). Fractionating the default mode network: Distinct contributions of the ventral and dorsal posterior cingulate cortex to cognitive control. *The Journal of Neuroscience*, 31, 3217–3224.
- Liu, L., Drouot, V., Wu, J. W., Witter, M. P., Small, S. A., Clelland, C., & Duff, K. (2012). Trans-synaptic spread of tau pathology in vivo. *PLoS One*, 7, 1–9.
- Marcus, D. S., Harms, M. P., Snyder, A. Z., Jenkinson, M., Wilson, J. A., Glasser, M. F., ... Van Essen, D. C. (2013). Human Connectome Project informatics: Quality control, database services, and data visualization. *NeuroImage*, 80, 202–219.
- Margulies, D. S., Vincent, J. L., Kelly, C., Lohmann, G., Uddin, L. Q., Biswal, B. B., ... Petrides, M. (2009). Precuneus shares intrinsic functional architecture in humans and monkeys. *Proceedings of the National Academy of Sciences of the United States of America*, 106, 20069–20074.
- Minoshima, S., Giordani, B., Berent, S., Frey, K. A., Foster, N. L., & Kuhl, D. E. (1997). Metabolic reduction in the posterior cingulate cortex in very early Alzheimer's disease. *Annals of Neurology*, 42, 85–94.
- Mintun, M. A., Larossa, G. N., Sheline, Y. I., Dence, C. S., Lee, S. Y., Mach, R. H., ... Morris, J. C. (2006). [11C]PIB in a nondemented population: Potential antecedent marker of Alzheimer disease. *Neurology*, 67, 446–452.
- Moher Alsayd, T., Blessing, E. M., & Beissner, F. (2016). MICA—A toolbox for masked independent component analysis of fMRI data. *Human Brain Mapping*, 37, 3544–3556.
- Mormino, E. C., Smiljic, A., Hayenga, A. O., H. Onami, S., Greicius, M. D., Rabinovici, G. D., ... Jagust, W. J. (2011). Relationships between beta-amyloid and functional connectivity in different components of the default mode network in aging. *Cerebral Cortex*, 21, 2399–2407.
- Mutlu, J., Landeau, B., Tomadesso, C., de Flores, R., Mézenge, F., de la Sayette, V., ... Chételat, G. (2016). Connectivity disruption, atrophy, and hypometabolism within posterior cingulate networks in Alzheimer's disease. *Frontiers in Neuroscience*, 10, 1–10.
- Nickerson, L. D., Smith, S. M., Öngür, D., & Beckmann, C. F. (2017). Using dual regression to investigate network shape and amplitude in functional connectivity analyses. *Frontiers in Neuroscience*, 11, 1–18.
- Palmqvist, S., Schöll, M., Strandberg, O., Mattsson, N., Stomrud, E., Zetterberg, H., ... Hansson, O. (2017). Earliest accumulation of β -amyloid occurs within the default-mode network and concurrently affects brain connectivity. *Nature Communications*, 8, 1214. <https://doi.org/10.1038/s41467-017-01150-x>
- Parvizi, J., Van Hoesen, G. W., Buckwalter, J., & Damasio, A. (2006). Neural connections of the posteromedial cortex in the macaque. *Proceedings of the National Academy of Sciences of the United States of America*, 103, 1563–1568.
- Petrella, J. R., Prince, S. E., Wang, L., Hellegers, C., & Doraiswamy, P. M. (2007). Prognostic value of posteromedial cortex deactivation in mild cognitive impairment. *PLoS One*, 2, 1–7.
- Petrella, J. R., Sheldon, F. C., Prince, S. E., Calhoun, V. D., & Doraiswamy, P. M. (2011). Default mode network connectivity in stable vs progressive mild cognitive impairment. *Neurology*, 76, 511–517.
- Raj, A., Kuceyeski, A., & Weiner, M. (2012). A network diffusion model of disease progression in dementia. *Neuron*, 73, 1204–1215.
- Salimi-Khorshidi, G., Douaud, G., Beckmann, C. F., Glasser, M. F., Griffanti, L., & Smith, S. M. (2014). Automatic denoising of functional MRI data: Combining independent component analysis and hierarchical fusion of classifiers. *NeuroImage*, 90, 449–468.
- Satterthwaite, T. D., Elliott, M. A., Gerraty, R. T., Ruparel, K., Loughead, J., Calkins, M. E., ... Wolf, D. H. (2013). An improved framework for confound regression and filtering for control of motion artifact in the preprocessing of resting-state functional connectivity data. *NeuroImage*, 64, 240–256.
- Seeley, W. W., Crawford, R. K., Zhou, J., Miller, B. L., & Greicius, M. D. (2009). Neurodegenerative diseases target large-scale human brain networks. *Neuron*, 62, 42–52.
- Sheline, Y. I., Morris, J. C., Snyder, A. Z., Price, J. L., Yan, Z., D'Angelo, G., ... Mintun, M. A. (2010). APOE4 allele disrupts resting state fMRI connectivity in the absence of amyloid plaques or decreased CSF a β . *The Journal of Neuroscience*, 30, 17035–17040.
- Smith, S. M., & Nichols, T. E. (2009). Threshold-free cluster enhancement: Addressing problems of smoothing, threshold dependence and localisation in cluster inference. *NeuroImage*, 44, 83–98.
- The R Core Team. (2018). *R: A language and environment for statistical computing*. Vienna, Austria: R Foundation for Statistical Computing. Retrieved from <http://www.R-project.org/>
- Thirion, B., Varoquaux, G., Dohmatob, E., & Poline, J. B. (2014). Which fMRI clustering gives good brain parcellations? *Frontiers in Neuroscience*, 8, 1–13.
- Van Essen, D. C., Ugurbil, K., Auerbach, E., Barch, D., Behrens, T. E. J., Bucholz, R., ... Yacoub, E. (2012). The human connectome project: A data acquisition perspective. *NeuroImage*, 62, 2222–2231.
- Vann, S. D., Aggleton, J. P., & Maguire, E. A. (2009). What does the retrosplenial cortex do? *Nature Reviews. Neuroscience*, 10, 792–802. <https://doi.org/10.1038/nrn2733>
- Venables, W. N., & Ripley, B. D. (2002). *Modern applied statistics with S fourth*. New York: Springer Retrieved from <http://www.stats.ox.ac.uk/pub/MASS4>
- Villain, N., Desgranges, B., Viader, F., De La Sayette, V., Mézenge, F., Landeau, B., ... Chételat, G. (2008). Relationships between hippocampal atrophy, white matter disruption, and gray matter hypometabolism in Alzheimer's disease. *The Journal of Neuroscience*, 28, 6174–6181.
- Villain, N., Fouquet, M., Baron, J. C., Mézenge, F., Landeau, B., De La Sayette, V., ... Chételat, G. (2010). Sequential relationships between grey matter and white matter atrophy and brain metabolic abnormalities in early Alzheimer's disease. *Brain*, 133, 3301–3314.
- Vogt, B. A., & Laureys, S. (2005). Posterior cingulate, precuneal and retrosplenial cortices: Cytology and components of the neural network correlates of consciousness. *Progress in Brain Research*, 150, 205–217.
- Vogt, B. A., Vogt, L., & Laureys, S. (2006). Cytology and functionally correlated circuits of human posterior cingulate areas. *NeuroImage*, 29, 452–466.
- Wang, K., Liang, M., Wang, L., Tian, L., Zhang, X., Li, K., & Jiang, T. (2007). Altered functional connectivity in early Alzheimer's disease: A resting-state fMRI study. *Human Brain Mapping*, 28, 967–978.
- Wang, L., Zang, Y., He, Y., Liang, M., Zhang, X., Tian, L., ... Li, K. (2006). Changes in hippocampal connectivity in the early stages of Alzheimer's disease: Evidence from resting state fMRI. *NeuroImage*, 31, 496–504.
- Warren, J. D., Rohrer, J. D., Schott, J. M., Fox, N. C., Hardy, J., & Rossor, M. N. (2013). Molecular nexopathies: A new paradigm of neurodegenerative disease. *Trends in Neurosciences*, 36, 561–569.
- Wu, Y., Zhang, Y., Liu, Y., Liu, J., Duan, Y., Wei, X., ... Jiang, T. (2016). Distinct changes in functional connectivity in posteromedial cortex subregions during the progress of Alzheimer's disease. *Frontiers in Neuroanatomy*, 10, 1–7.
- Xia, M., Wang, Z., Dai, Z., Liang, X., Song, H., Shu, N., ... He, Y. (2014). Differentially disrupted functional connectivity in posteromedial cortical subregions in Alzheimer's disease. *Journal of Alzheimer's Disease*, 39, 527–543.

- Zhang, H. Y., Wang, S. J., Xing, J., Liu, B., Ma, Z. L., Yang, M., ... Teng, G. J. (2009). Detection of PCC functional connectivity characteristics in resting-state fMRI in mild Alzheimer's disease. *Behavioural Brain Research*, 197, 103–108.
- Zhang, S., & Li, C. S. (2012). Functional connectivity mapping of the human precuneus by resting state fMRI. *NeuroImage*, 59, 3548–3562.
- Zhang, Y., Fan, L., Zhang, Y., Wang, J., Zhu, M., Zhang, Y., ... Jiang, T. (2014). Connectivity-based parcellation of the human posteromedial cortex. *Cerebral Cortex*, 24, 719–727.
- Zhou, Y., Dougherty, J. H., Hubner, K. F., Bai, B., Cannon, R. L., & Hutson, R. K. (2008). Abnormal connectivity in the posterior cingulate and hippocampus in early Alzheimer's disease and mild cognitive impairment. *Alzheimer's & Dementia*, 4, 265–270.

SUPPORTING INFORMATION

Additional supporting information may be found online in the Supporting Information section at the end of this article.

How to cite this article: Khan W, Amad A, Giampietro V, et al.

The heterogeneous functional architecture of the posteromedial cortex is associated with selective functional connectivity differences in Alzheimer's disease. *Hum Brain Mapp*. 2020;41:1557–1572. <https://doi.org/10.1002/hbm.24894>